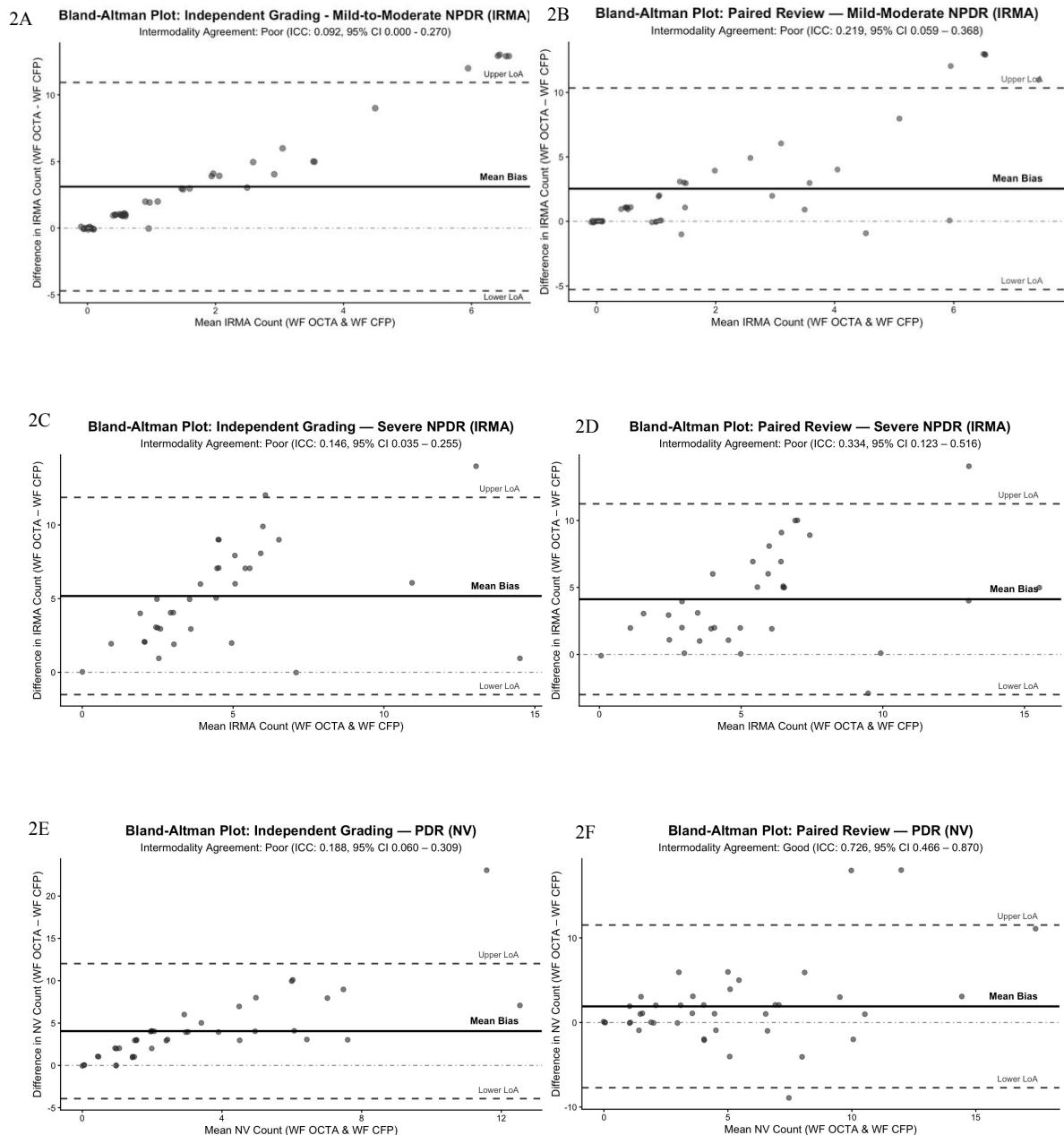




Supplementary Figure 2: Combined Bland-Altman plots depicting intermodality agreement between WF CFP and WF OCTA in the detection of IRMA and NV during independent grading (2A, 2C & 2E) and paired review (2B, 2D & 2F) across mild-to-moderate NPDR (2A, 2B), severe NPDR (2C, 2D) and PDR (2E, 2F). WF: Widefield, CFP: Colour Fundus Photography, OCTA: Optical Coherence Tomography Angiography, IRMA: Intraretinal microvascular abnormality, NV: Neovascularization NPDR: Non-proliferative Diabetic Retinopathy, PDR: Proliferative Diabetic Retinopathy