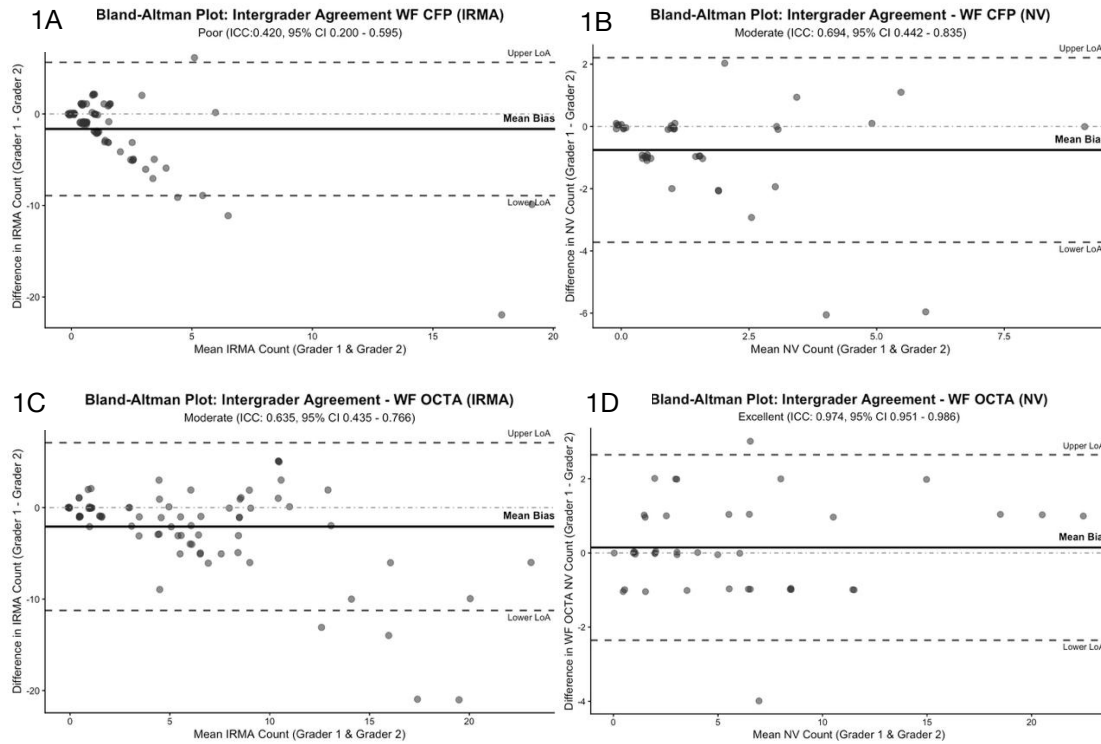




Supplementary Figure 1: Combined Bland-Altman plots depicting intergrader agreement across WF CFP (1A & 1B) and WF OCTA (1C & 1D) for both IRMA and NV. WF: Widefield, CFP: Colour Fundus Photography, OCTA: Optical Coherence Tomography Angiography, IRMA: Intraretinal microvascular abnormality, NV: Neovascularization