



Figure 1: Stapled colon pulled through externally through the anus, EasyFlow drain inserted for decompression (8 days after first operation).

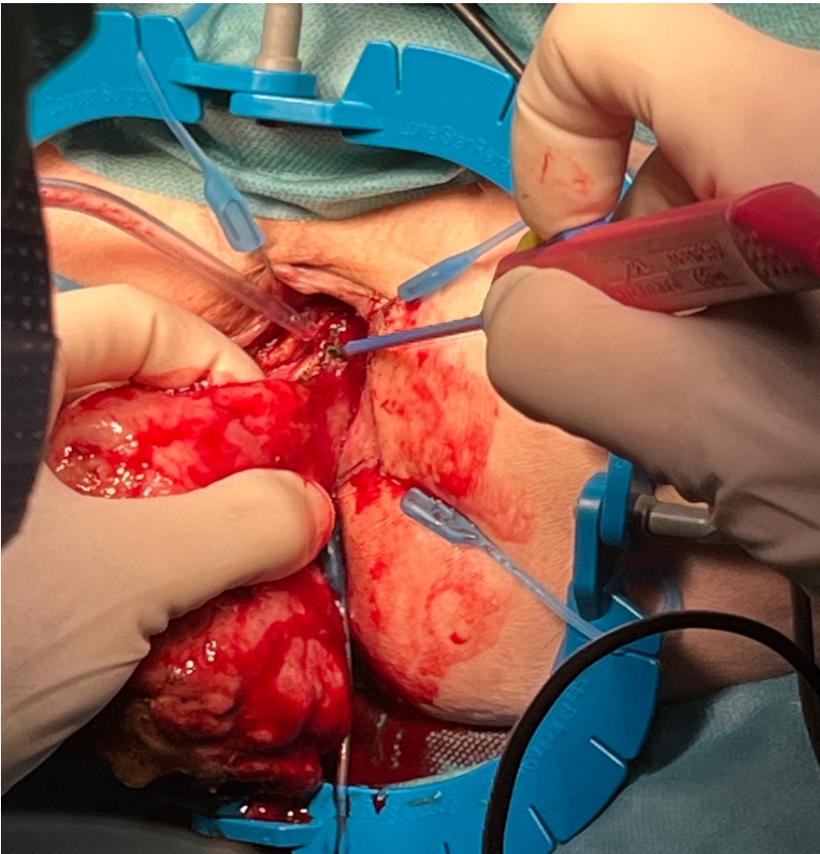

Fig. 2: Resection of the protruded colon-segment.

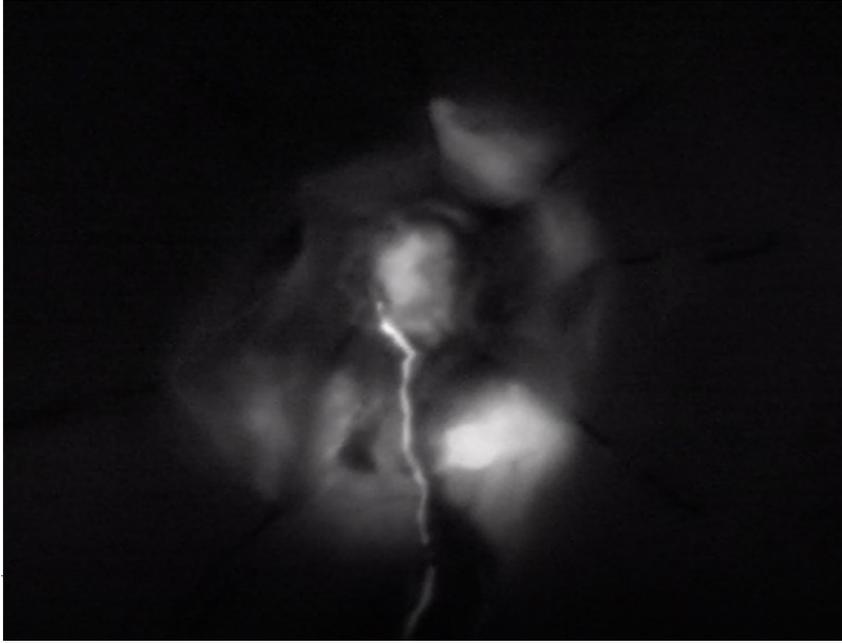

Fig. 3: Indocyanine-green control of the colon-perfusion.

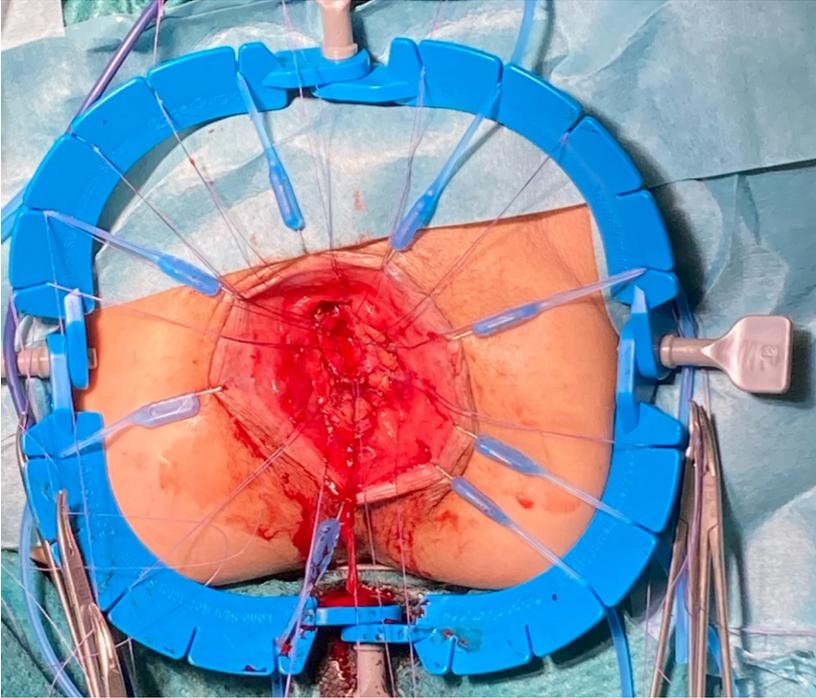

Fig. 4: Anastomosis with placed interrupted sutures (absorbable).



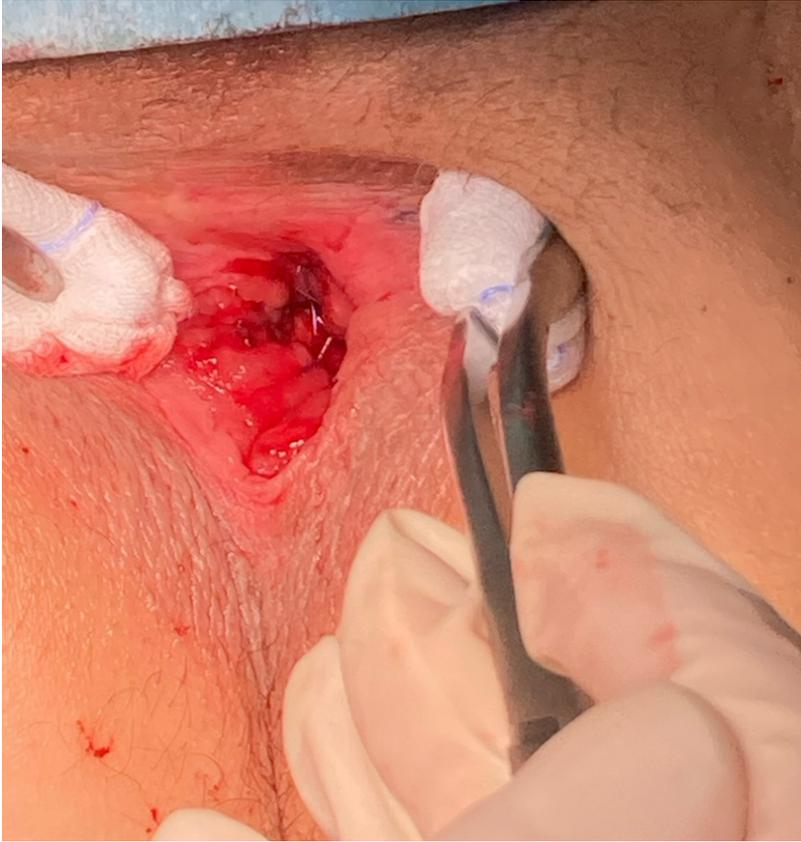

Fig. 5: Well retracted completed coloanal anastomosis after removal of the supporting frame.