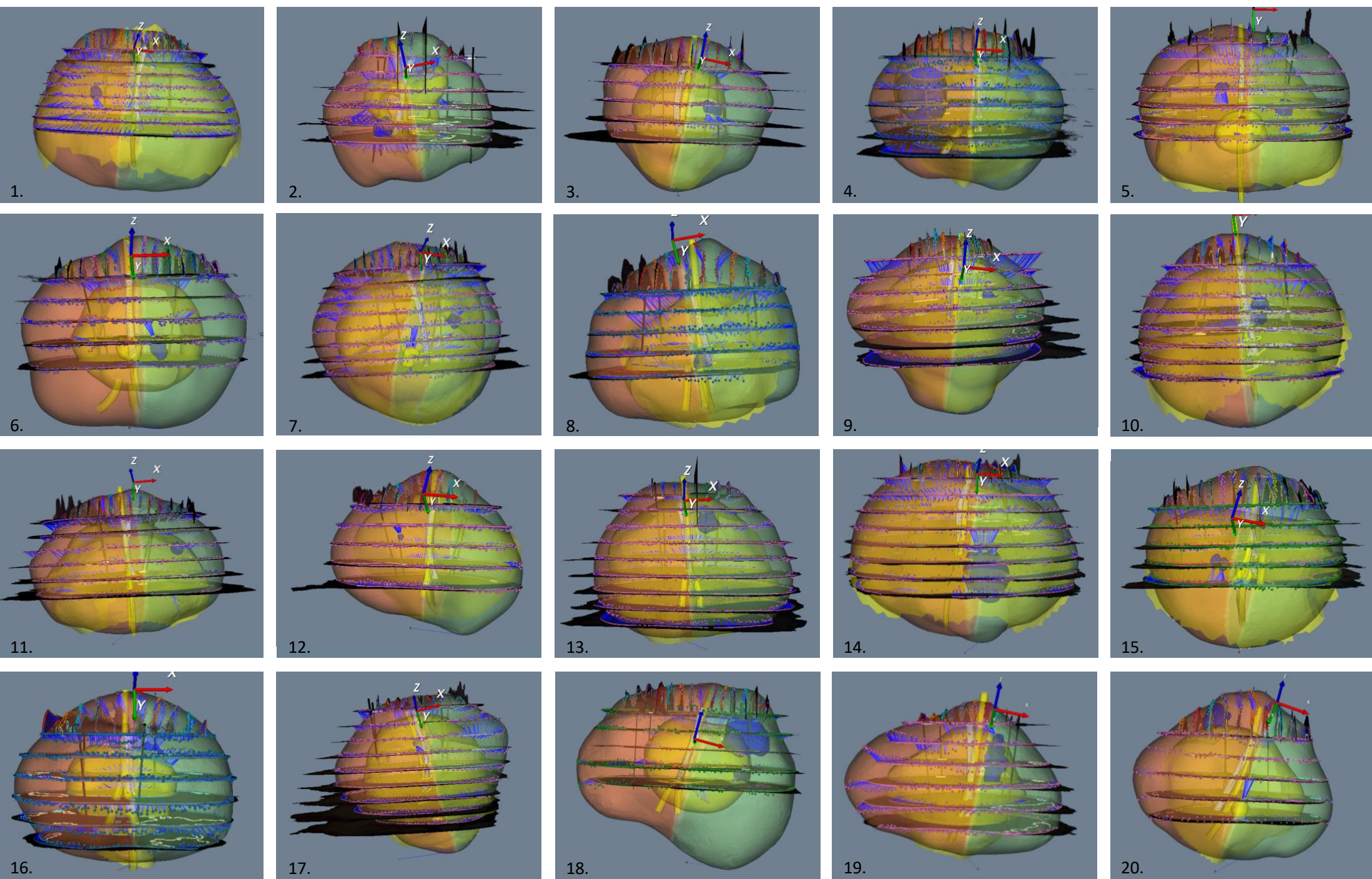




Supplementary materials 1: A visualization the ground truth for all 20 included patients. The 3D segmentations the ultrasound scans are visualized in red and green, red being the right prostate lobe and green the left. Within the prostate in yellow the border between the TZ and PZ is visualized, as well as the urethra and the spermatic ducts. The pathology slides are mapped onto the segmented ultrasound scans, the borders of which are shown as purple dots and blue lines.