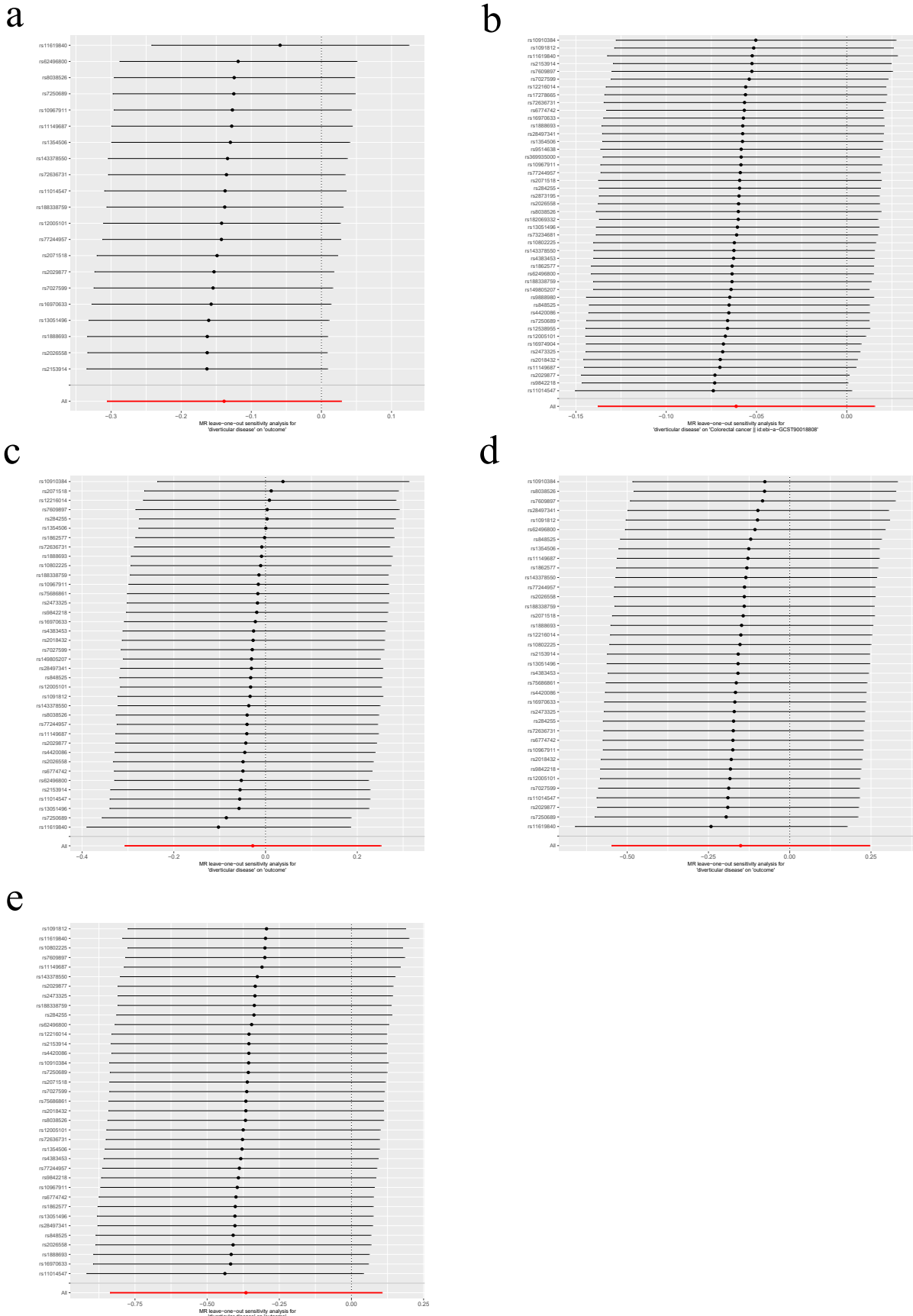
Supplementary Fig.1 Leave-one-out sensitivity analysis of diverticular disease on the causality of colorectal adenoma and cancer.(a)Colorectal Adenoma;(b)CRC;(c)Proximal Colon Cancer;(d)Distal Colon Cancer;(e)Rectal Cancer;

a



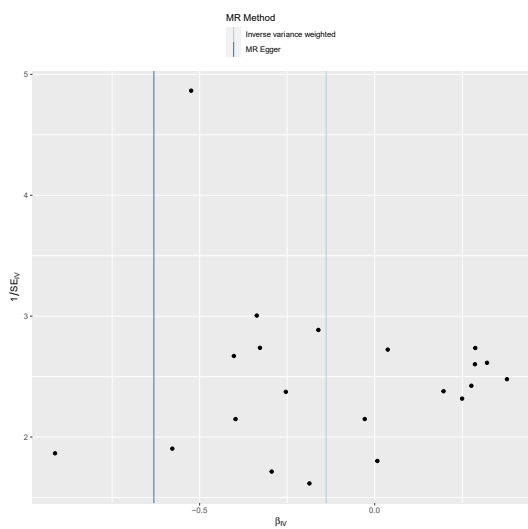

b



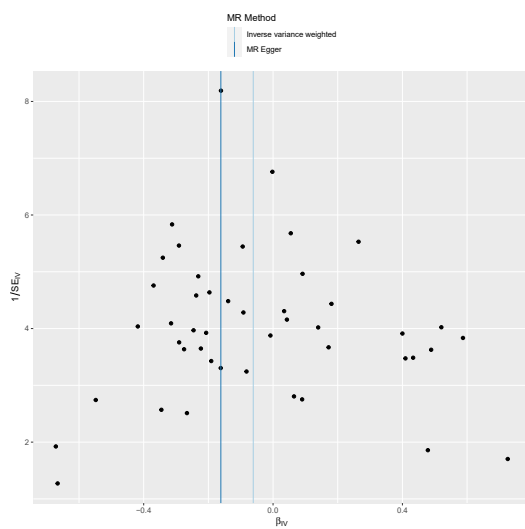

c



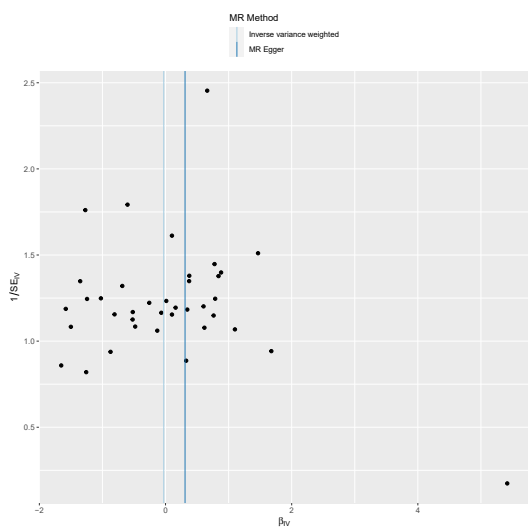

d



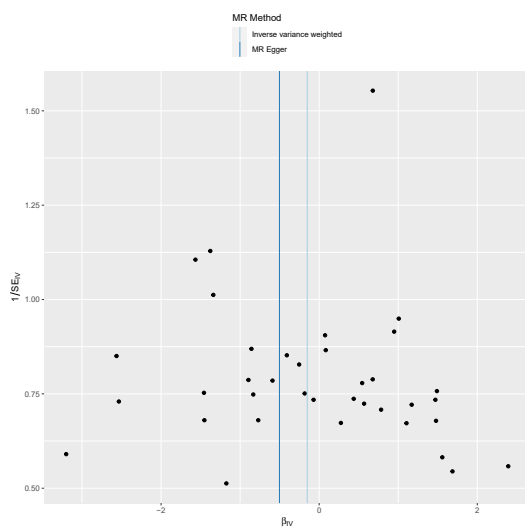

e



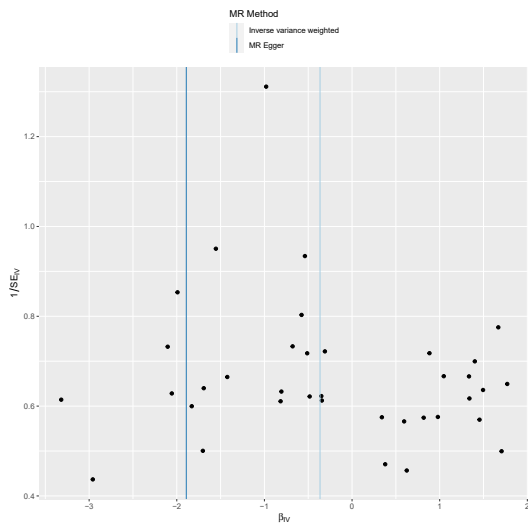

Supplementary Fig.2 Funnel plot of diverticular disease on the causality of colorectal adenoma and cancer.(a) Colorectal Adenoma;(b)CRC;(c)Proximal Colon Cancer;(d)Distal Colon Cancer;(e)Rectal Cancer;

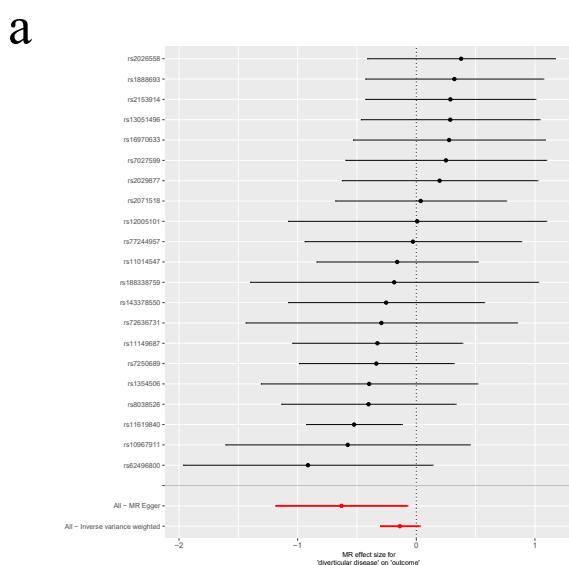

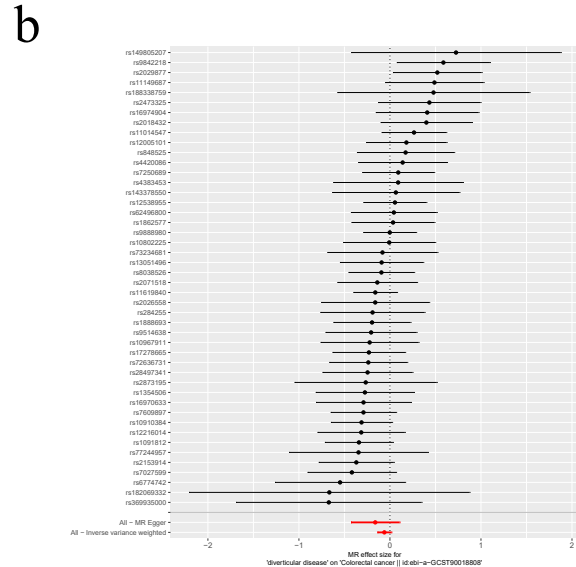

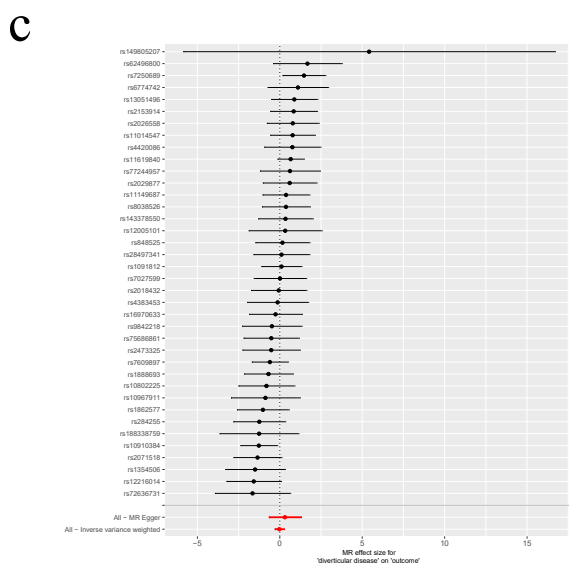

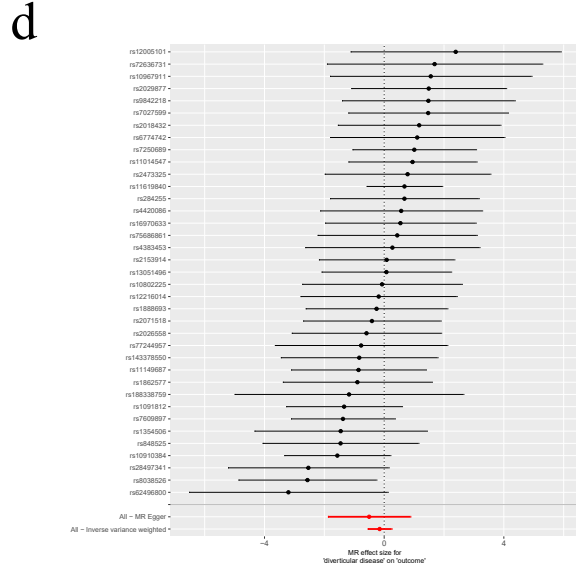

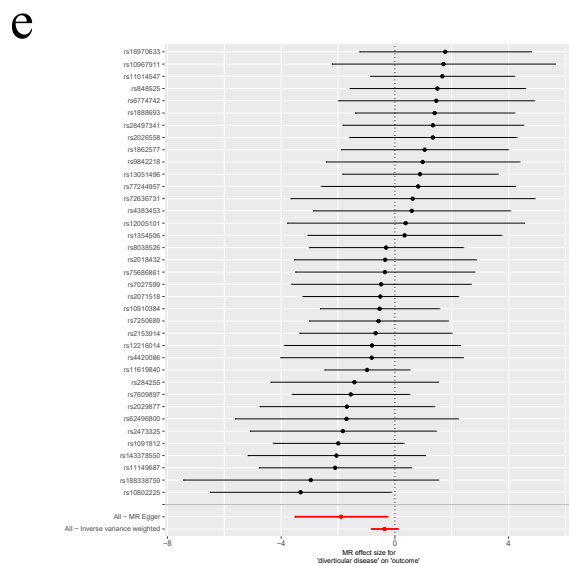

Supplementary Fig.3 Forest plot of diverticular disease on the causality of colorectal adenoma and cancer.(a) Colorectal Adenoma;(b)CRC;(c)Proximal Colon Cancer;(d)Distal Colon Cancer;(e)Rectal Cancer;

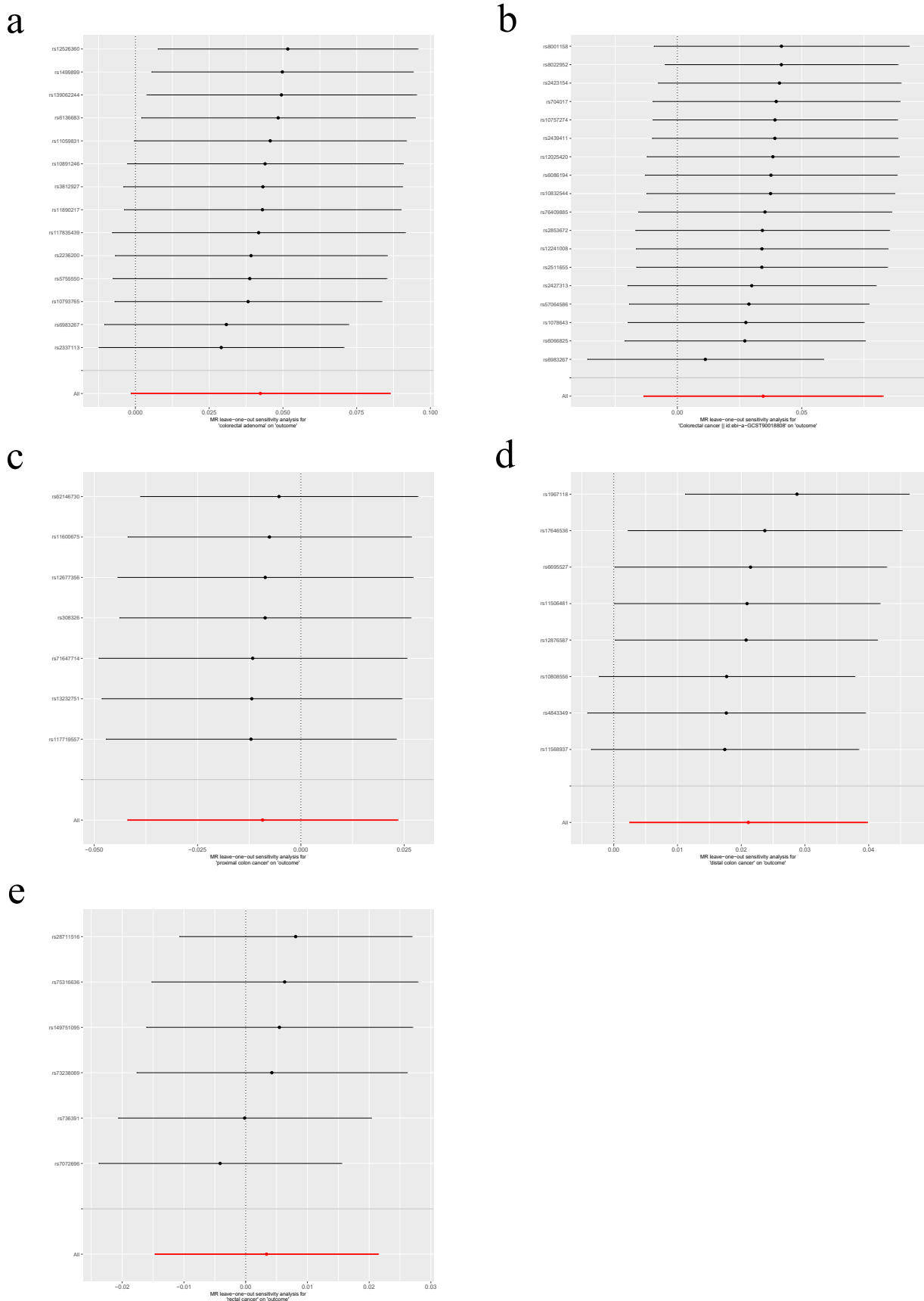

Supplementary Fig.4 Leave-one-out sensitivity analysis of colorectal adenoma and cancer on the causality of diverticular disease.(a)Colorectal Adenoma;(b)CRC;(c)Proximal Colon Cancer;(d)Distal Colon Cancer;(e) Rectal Cancer;

a



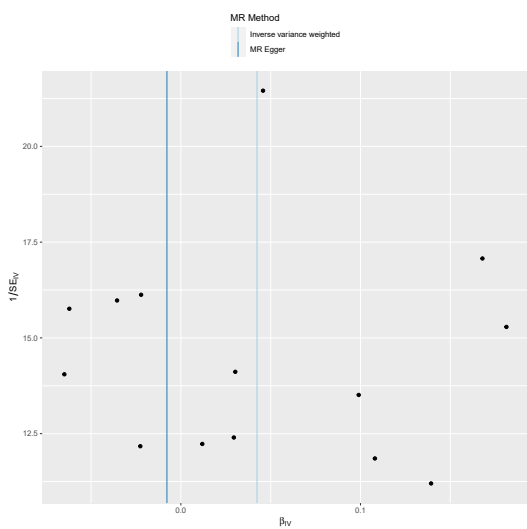

b



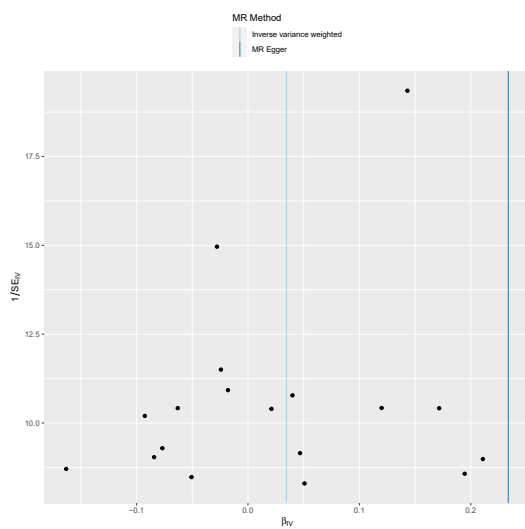

c



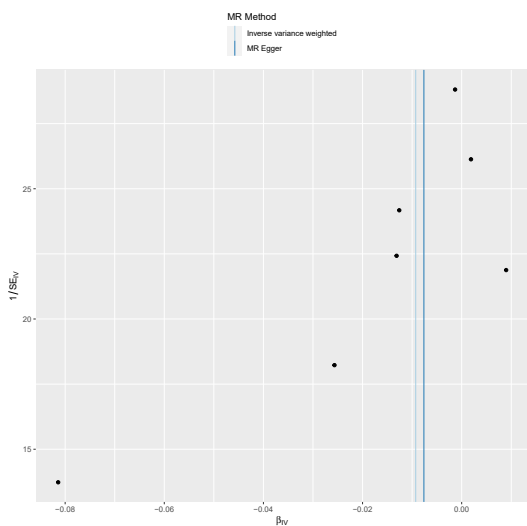

d

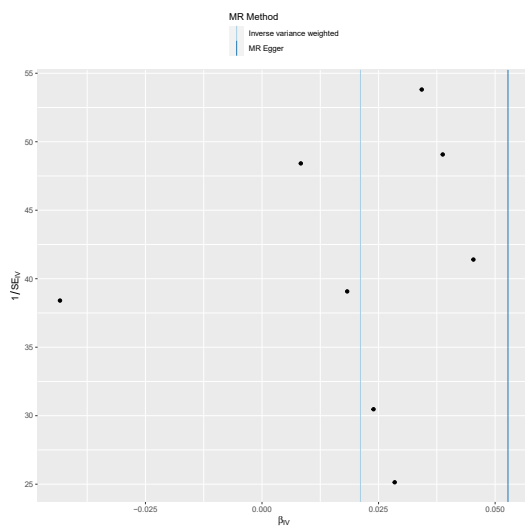

e

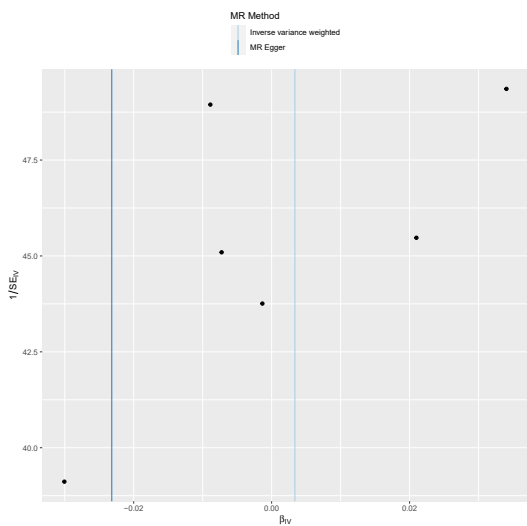

Supplementary Fig.5 Funnel plot of colorectal adenoma and cancer on the causality of diverticular disease.(a) Colorectal Adenoma;(b)CRC;(c)Proximal Colon Cancer;(d)Distal Colon Cancer;(e)Rectal Cancer;

a



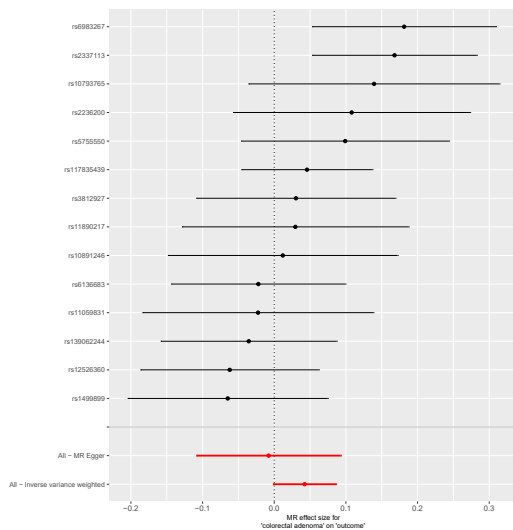

b



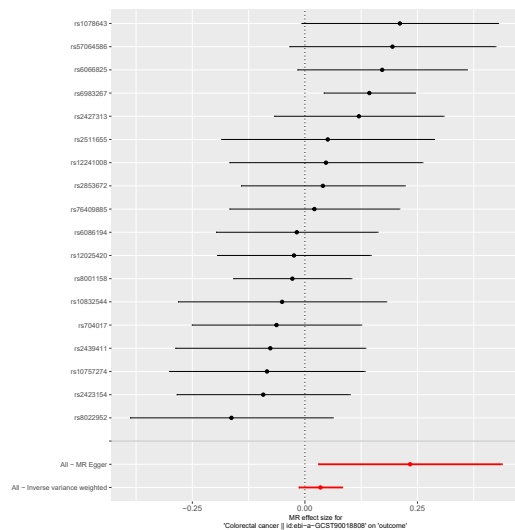

c



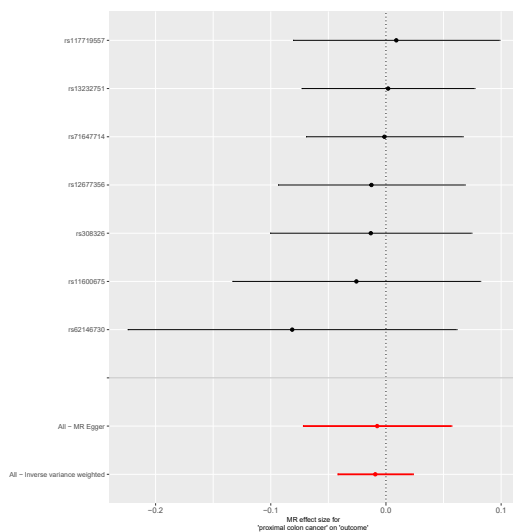

d



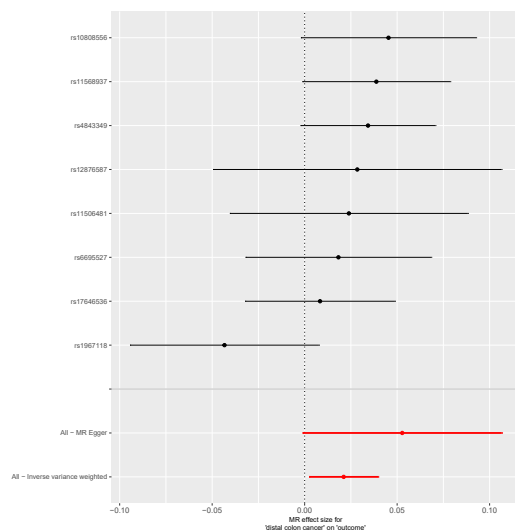

e



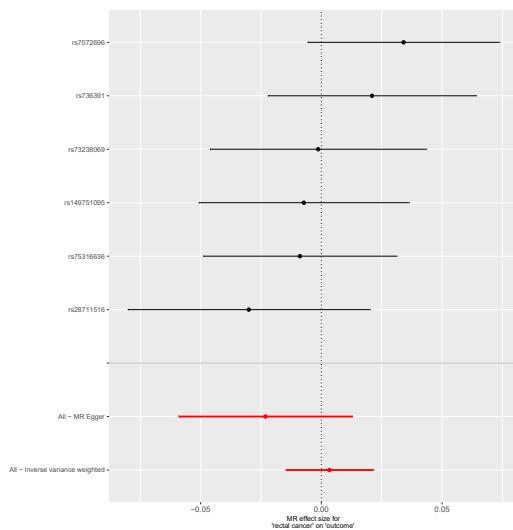

Supplementary Fig.6 Forest plot of colorectal adenoma and cancer on the causality of diverticular disease.(a) Colorectal Adenoma;(b)CRC;(c)Proximal Colon Cancer;(d)Distal Colon Cancer;(e)Rectal Cancer;