Appendix D: diameter change pattern



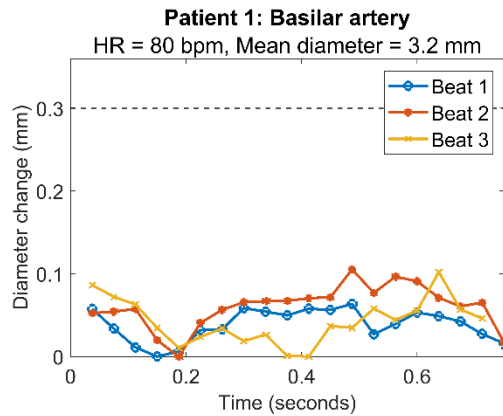

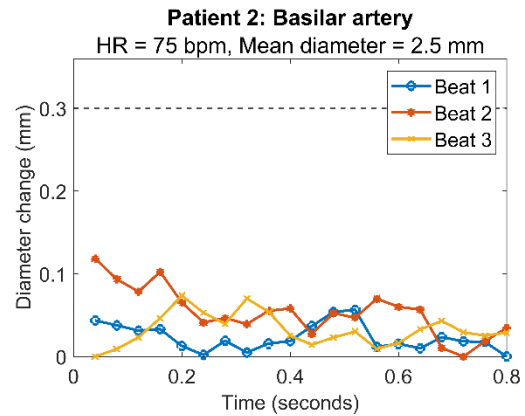

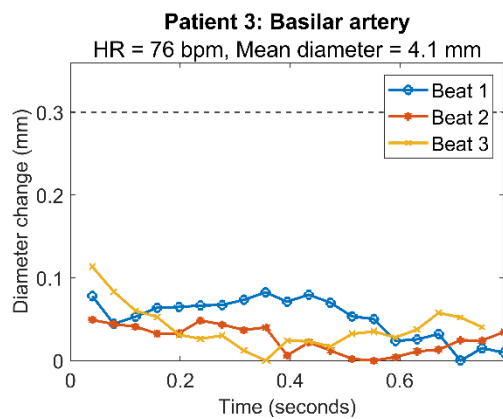

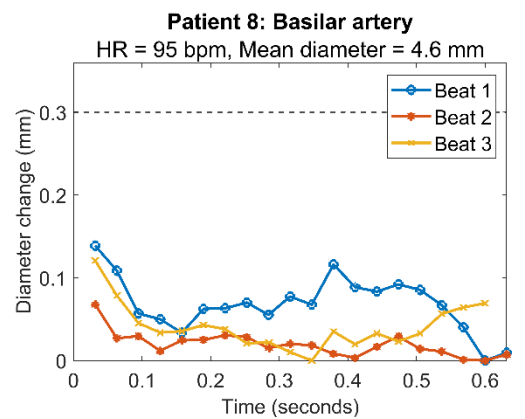

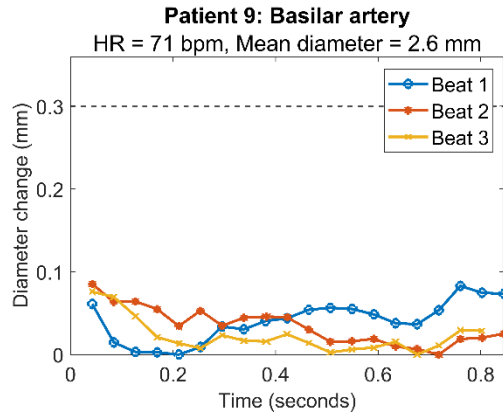

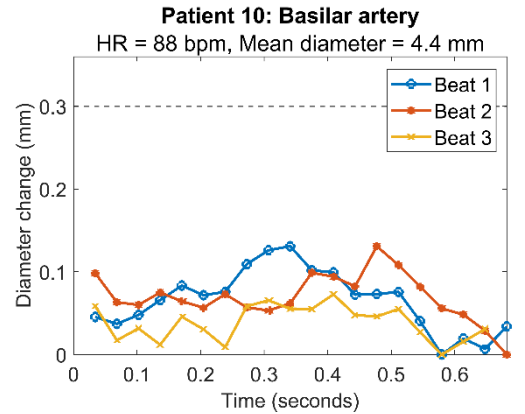

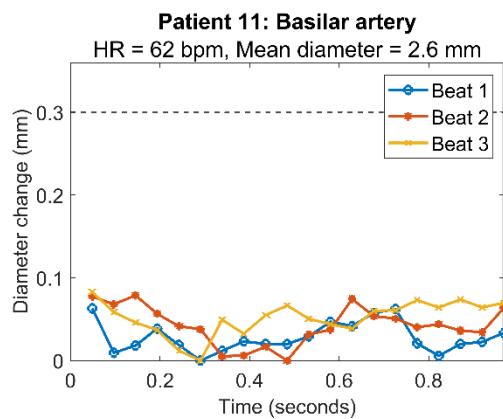

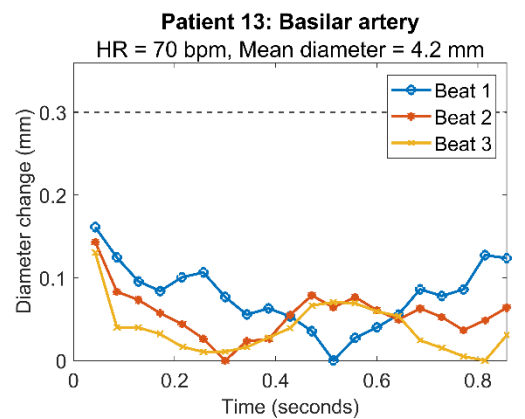

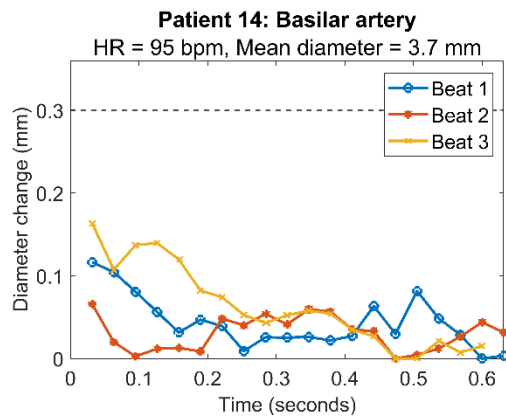

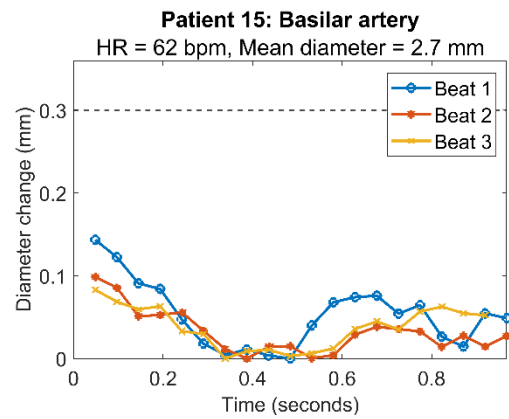

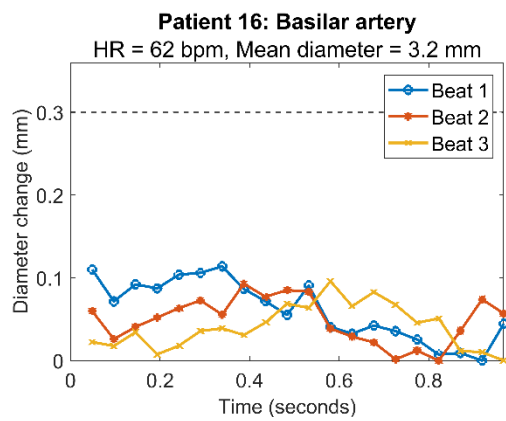

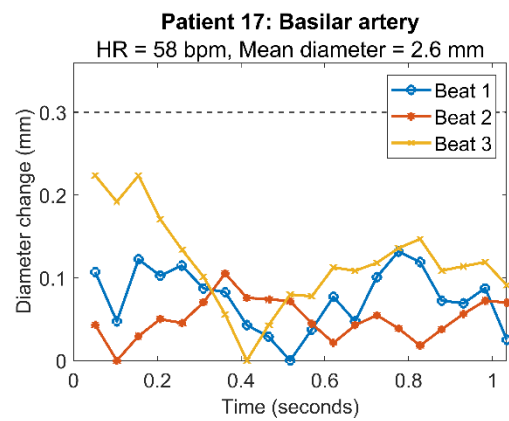

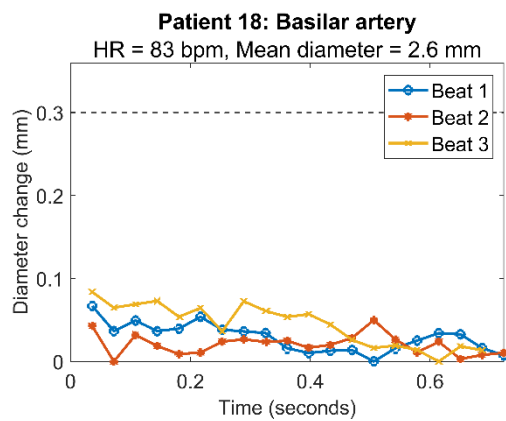

Figure D1: Diameter change pattern of the Basilar artery. Heart Rate (HR), beats-per-minute (bpm), millimeter (mm)



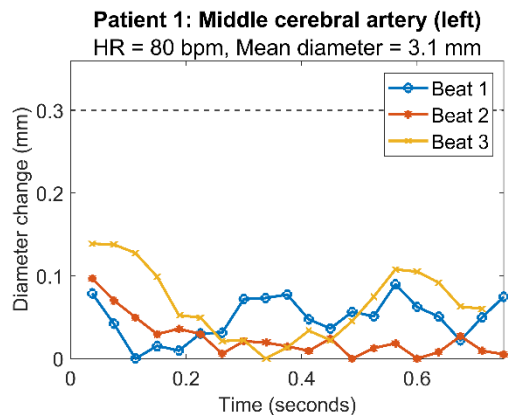

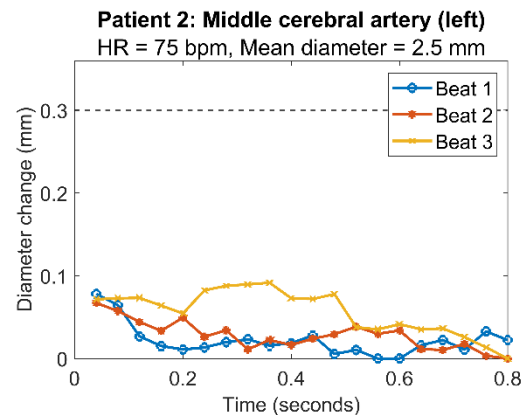

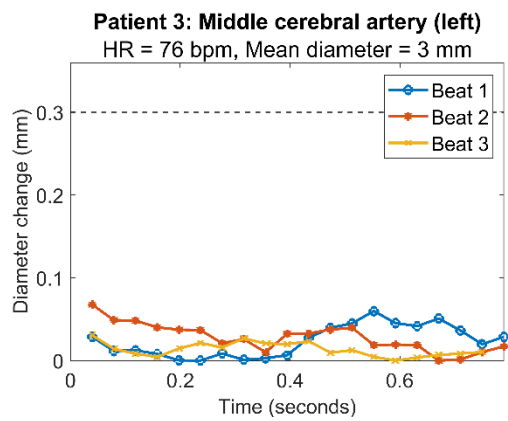

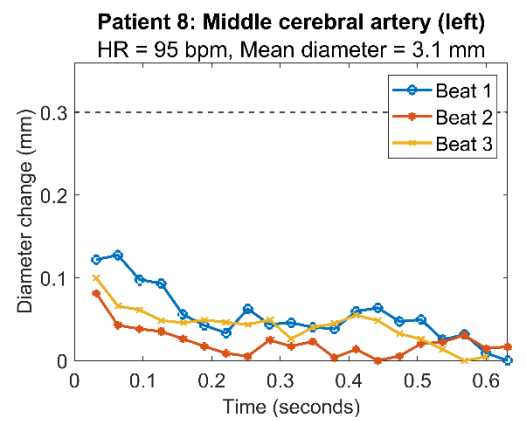

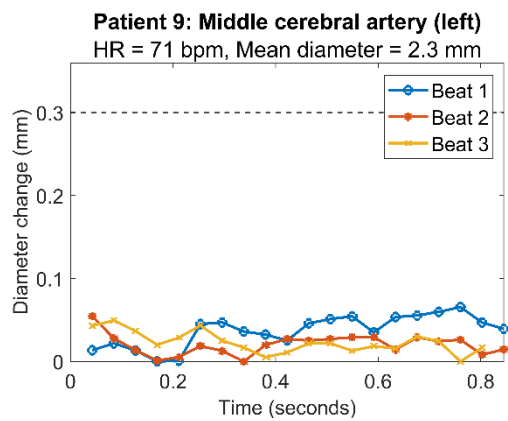

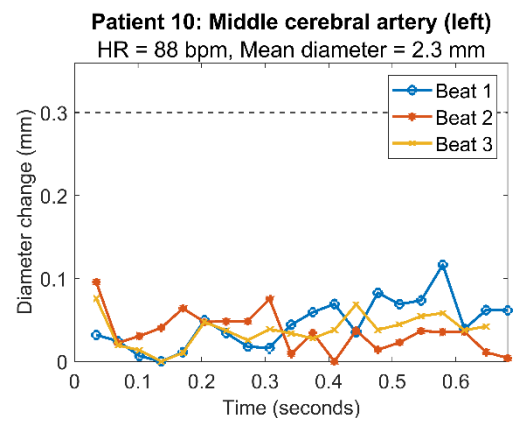

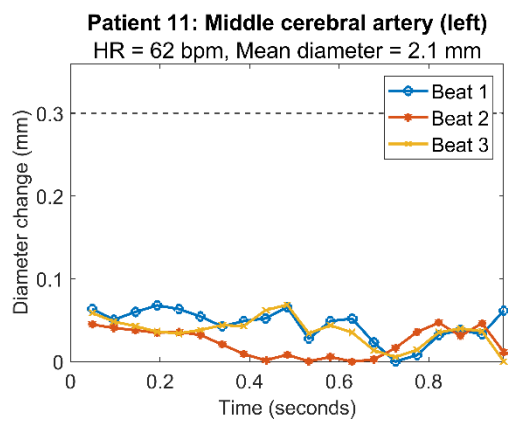

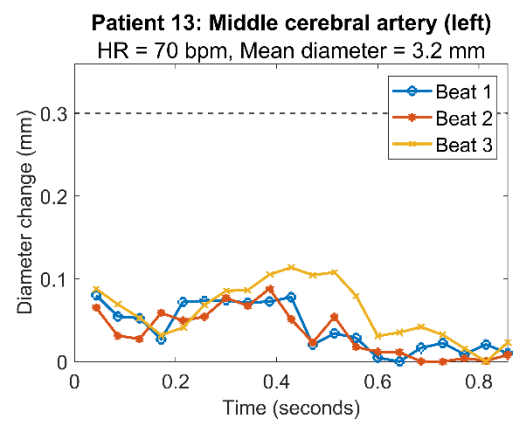

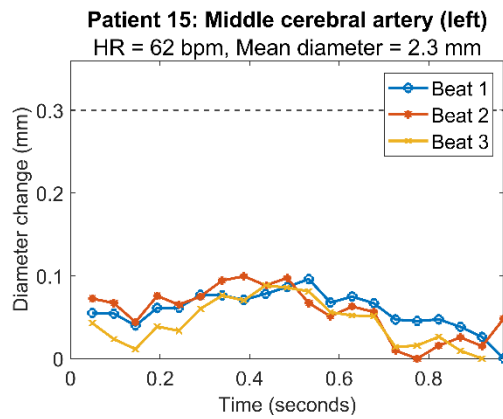

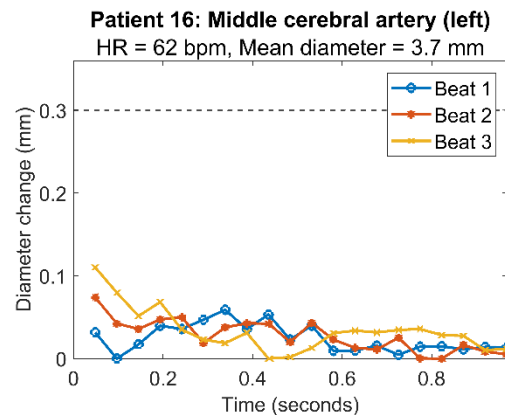

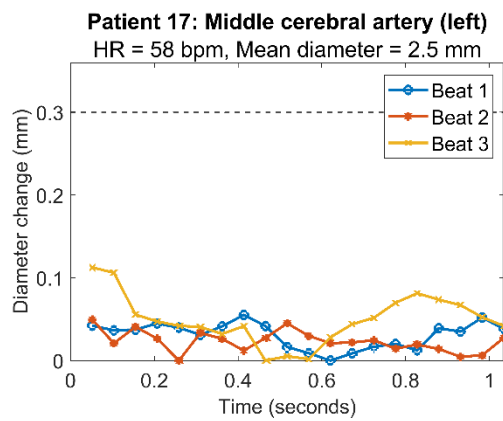

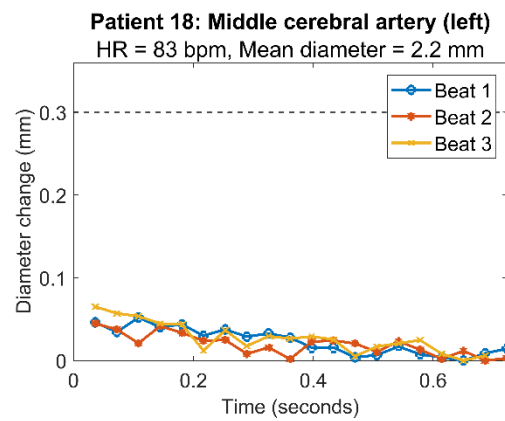

Figure D2: Diameter change pattern of the left middle cerebral artery. Heart Rate (HR), beats-per-minute (bpm), millimeter (mm)



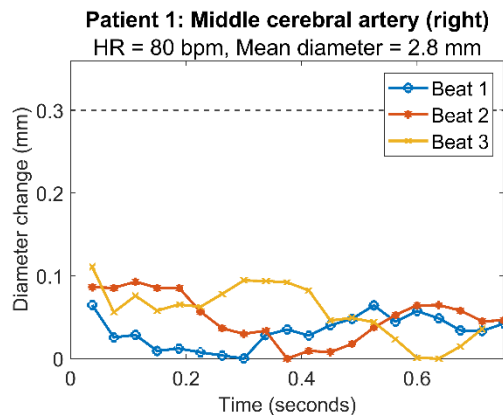

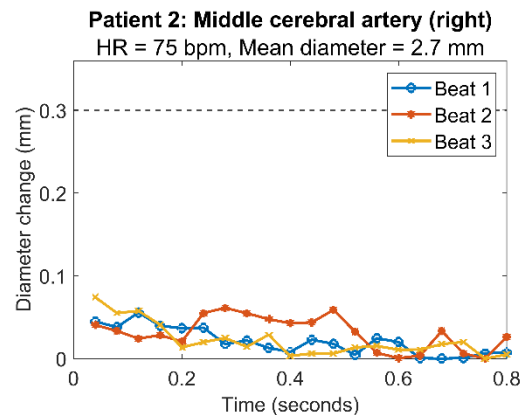

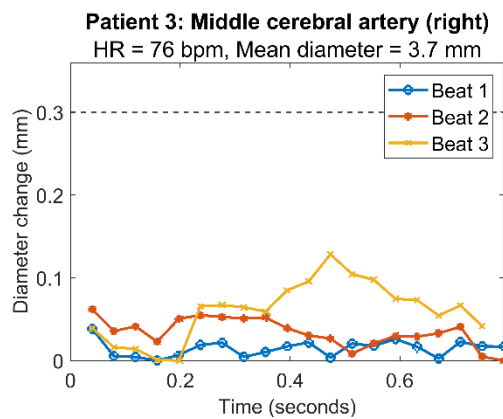

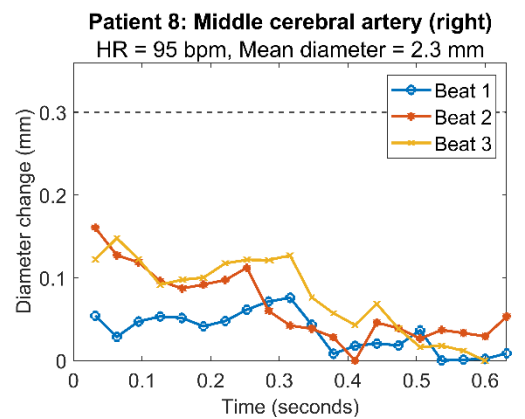

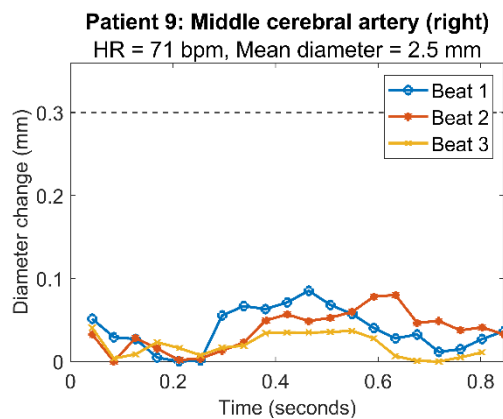

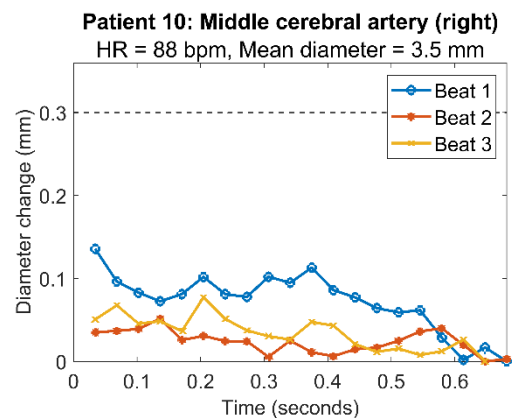

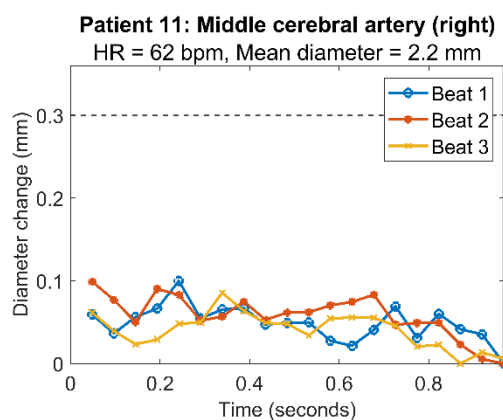

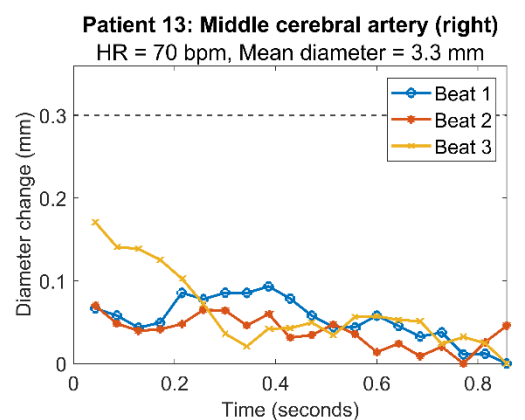

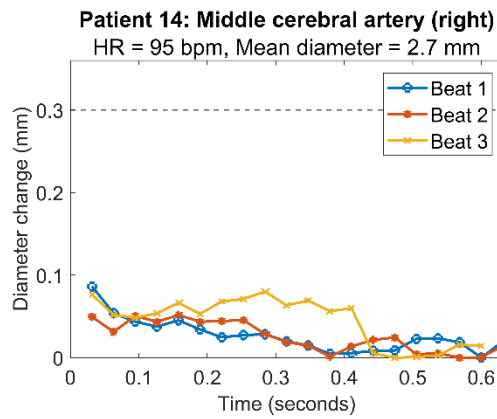

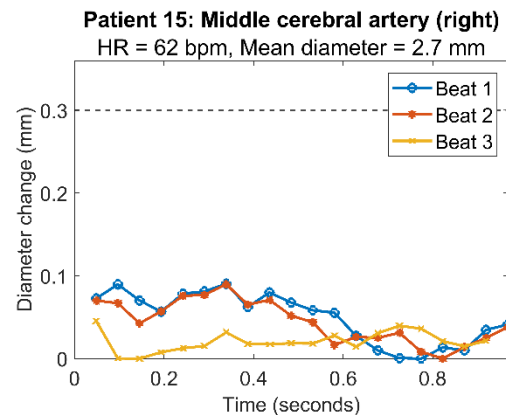

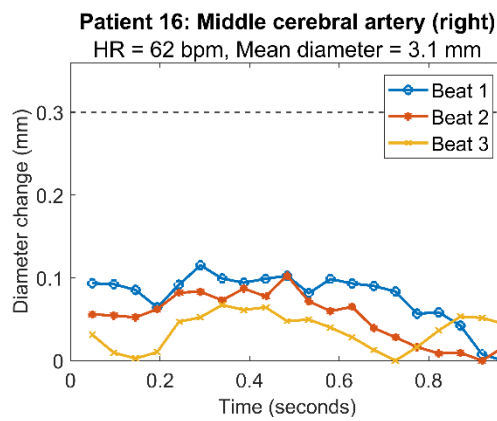

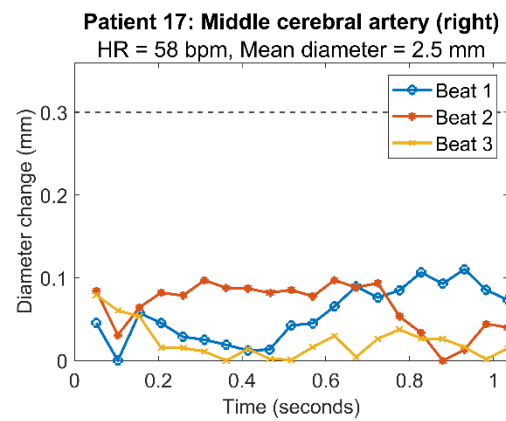

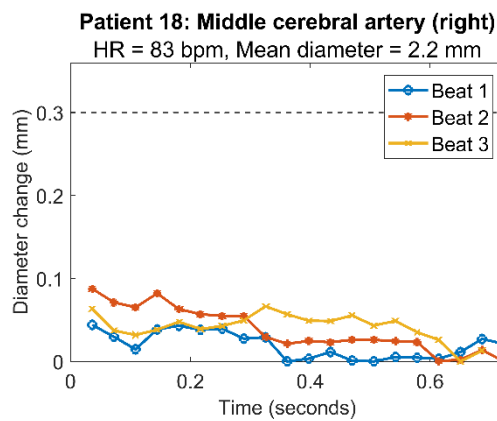

Figure D3: Diameter change pattern of the right middle cerebral artery. Heart Rate (HR), beats-per-minute (bpm), millimeter (mm)