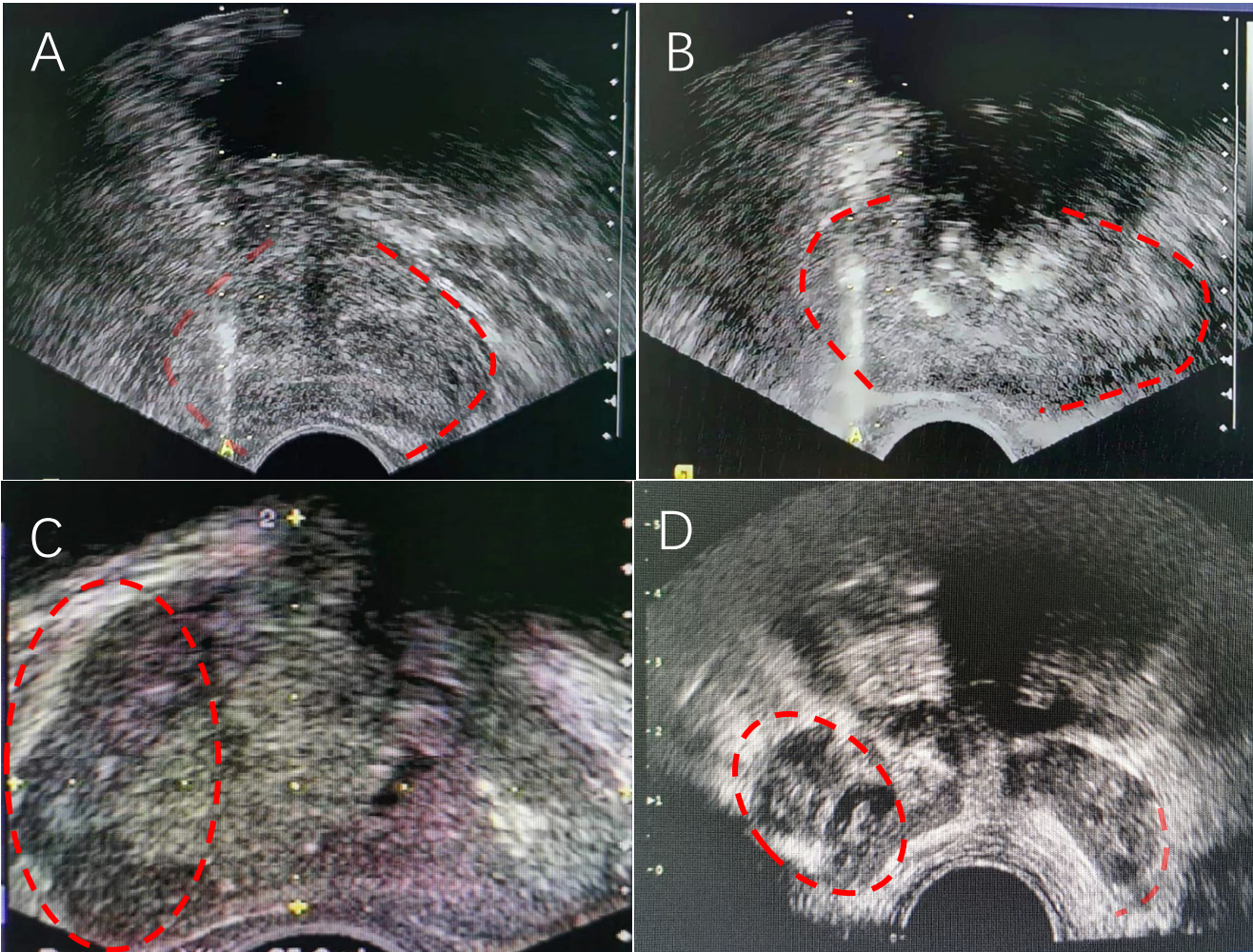




Supplementary Material Figure 1. (A): The borderline of the left part of prostate is unclear compared to the right border. (B): The shape of prostate is asymmetrical. (C): There is a hypoechoic area on the left side of the prostate. (D): The seminal vesicle has uneven echoes and indistinct border.