TS (“topic,” including title, abstract, author’s keywords and keywords Plus)



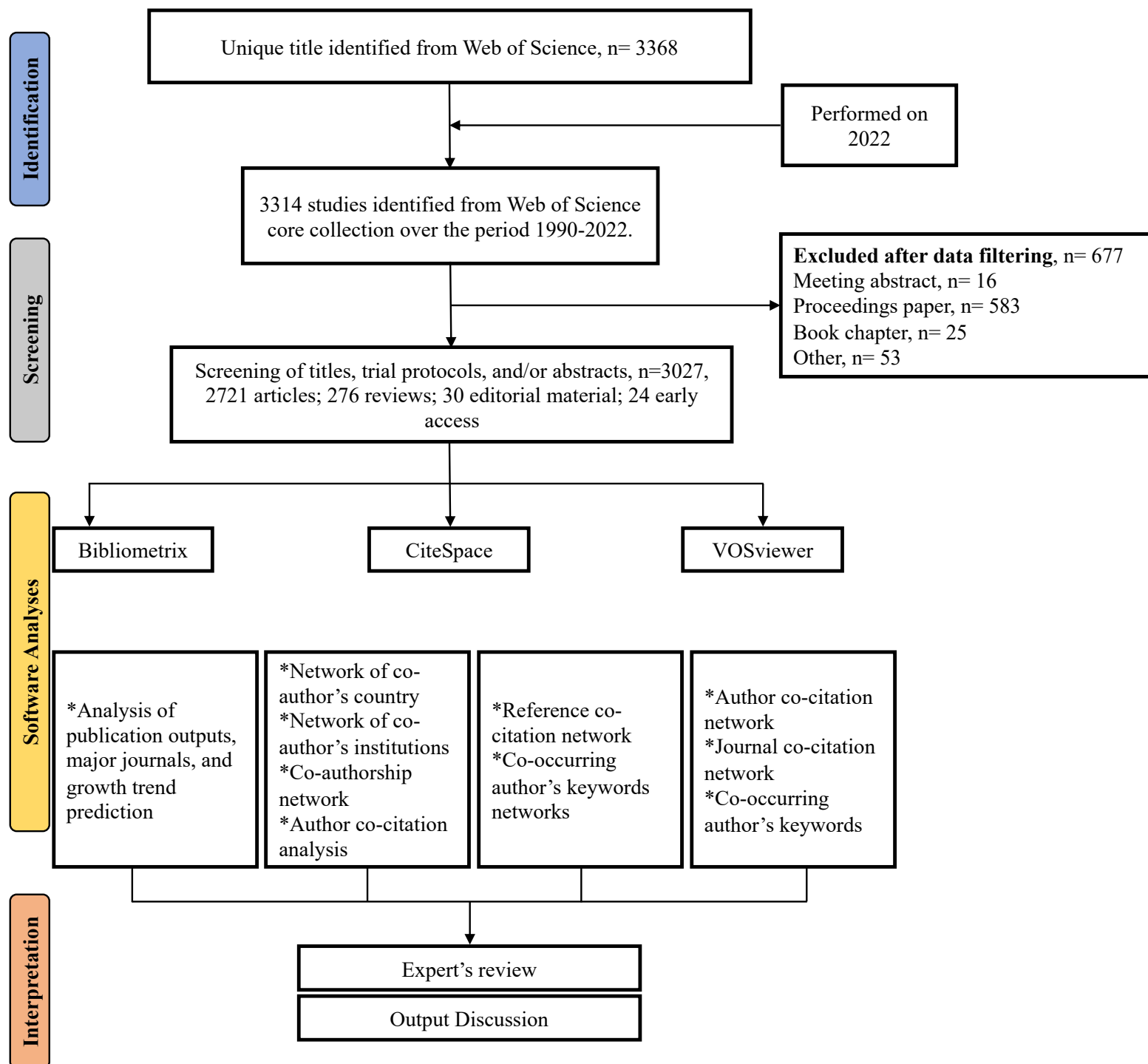

Supplementary Figure 2.

Supplementary Figure 3.



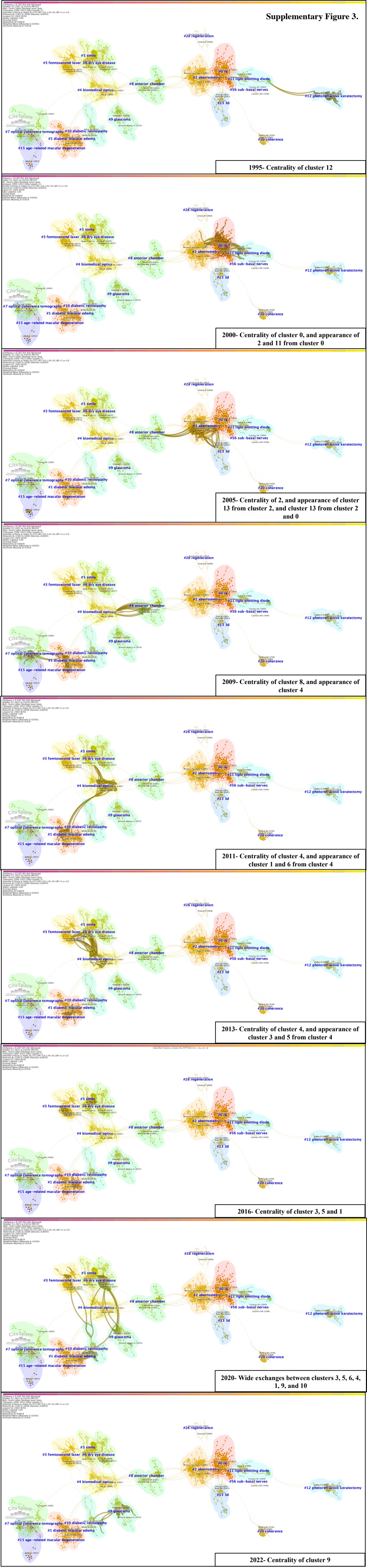

A

CiteSpace v. 5.1.R3 (64-bit) Advanced
October 23, 2022 at 10:43:57 AM CST
WOS: /Users/ellen/Desktop/laser/data
Timespan: 2017-2022 (Slice Length=1)
Selection Criteria: g-index (k=25), LRF=3.0, L/N=10, LBY=5, e=1.0
Network: N=132, E=1168 (Density=0.0213)
Largest CC: 229 (68%)
Nodes Labeled: 1.0%
Pruning: None
Modularity Q=0.8991
Weighted Mean Silhouette S=0.9341
Harmonic Mean(Q, S)=0.8671



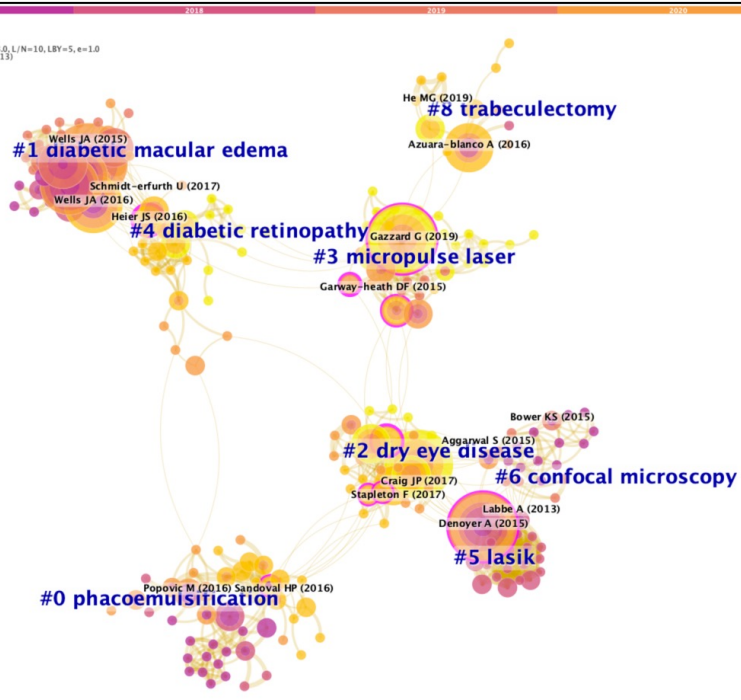

Supplementary Figure 4.

B

CiteSpace v. 5.1.R3 (64-bit) Advanced
October 23, 2022 at 10:43:57 AM CST
WOS: /Users/ellen/Desktop/laser/data
Timespan: 2017-2022 (Slice Length=1)
Selection Criteria: g-index (k=25), LRF=3.0, L/N=10, LBY=5, e=1.0
Network: N=132, E=1168 (Density=0.0213)
Largest CC: 229 (68%)
Nodes Labeled: 1.0%
Pruning: None
Modularity Q=0.8991
Weighted Mean Silhouette S=0.9341
Harmonic Mean(Q, S)=0.8671

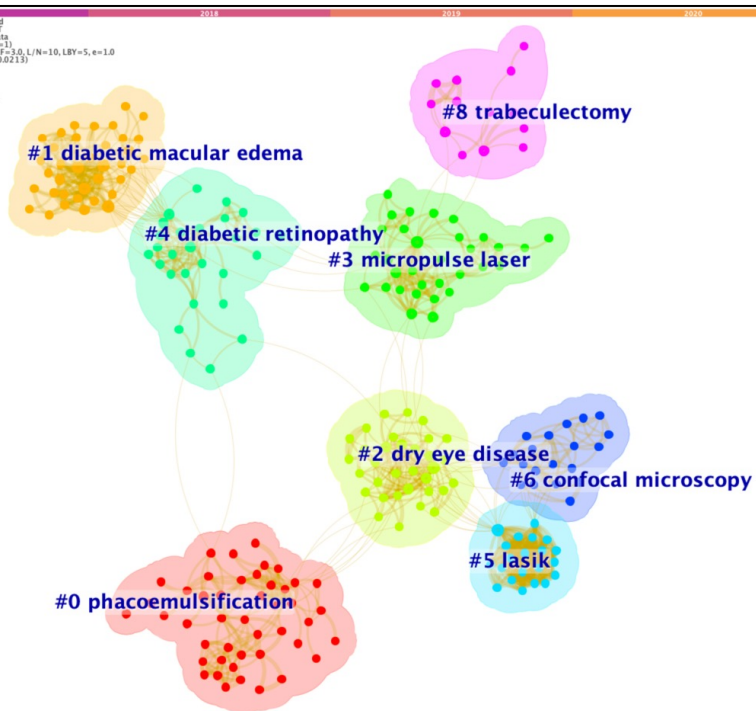

C

CiteSpace v. 5.1.R3 (64-bit) Advanced
October 23, 2022 at 10:43:57 AM CST
WOS: /Users/ellen/Desktop/laser/data
Timespan: 2017-2022 (Slice Length=1)
Selection Criteria: g-index (k=25), LRF=3.0, L/N=10, LBY=5, e=1.0
Network: N=132, E=1168 (Density=0.0213)
Largest CC: 229 (68%)
Nodes Labeled: 1.0%
Pruning: None
Modularity Q=0.8991
Weighted Mean Silhouette S=0.9341
Harmonic Mean(Q, S)=0.8671



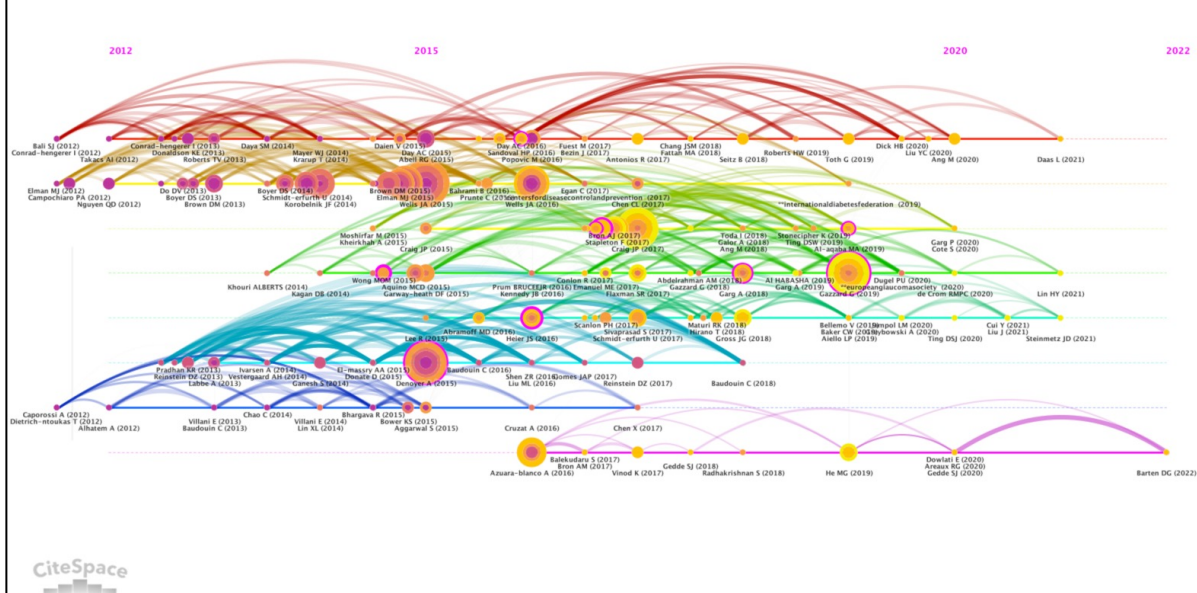

- #0 phacoemulsification
- #1 diabetic macular edema
- #2 dry eye disease
- #3 micropulse laser
- #4 diabetic retinopathy
- #5 lasik
- #6 confocal microscopy
- #8 trabeculectomy



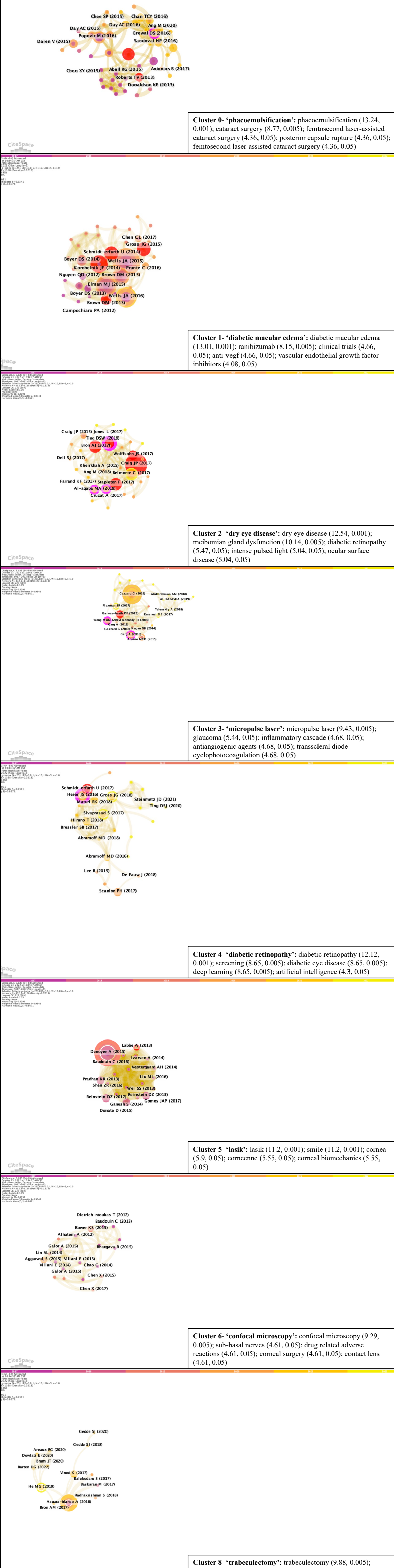

A

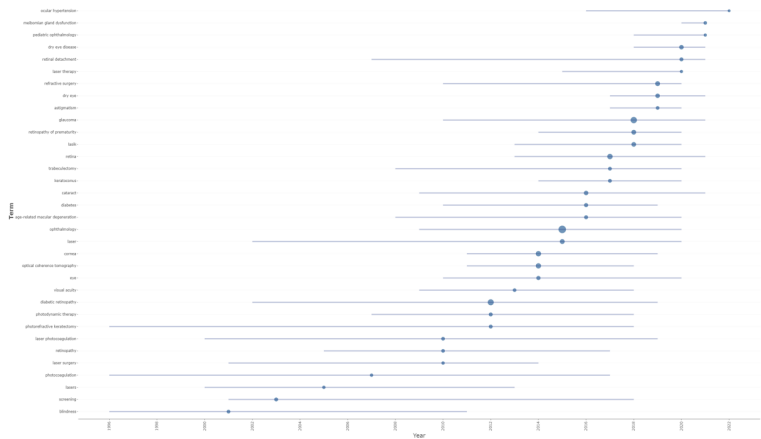

B



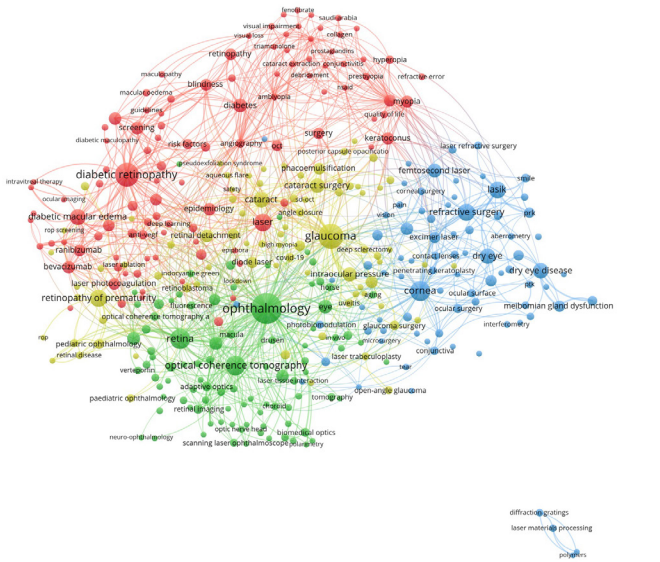

C



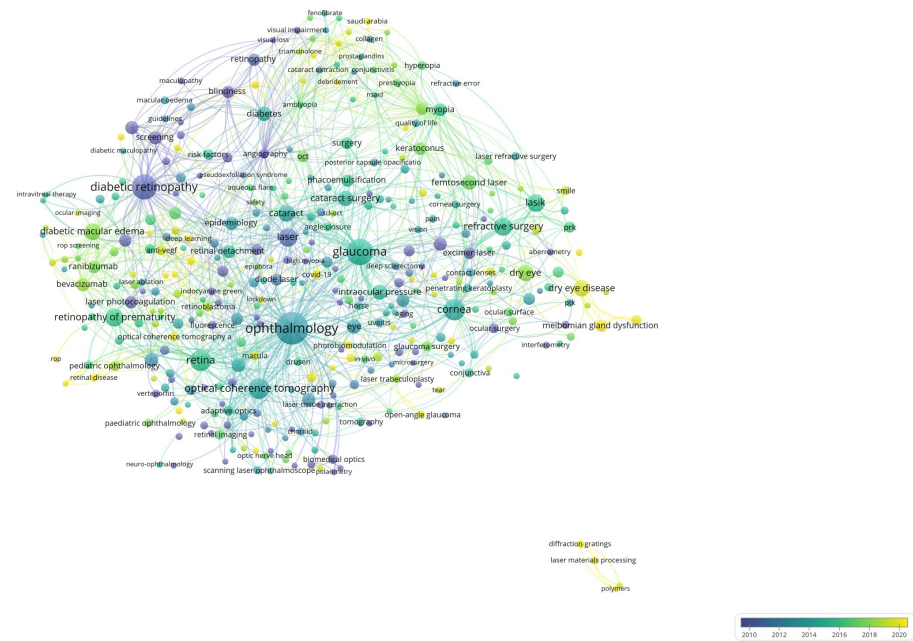

A**Supplementary Figure 7.**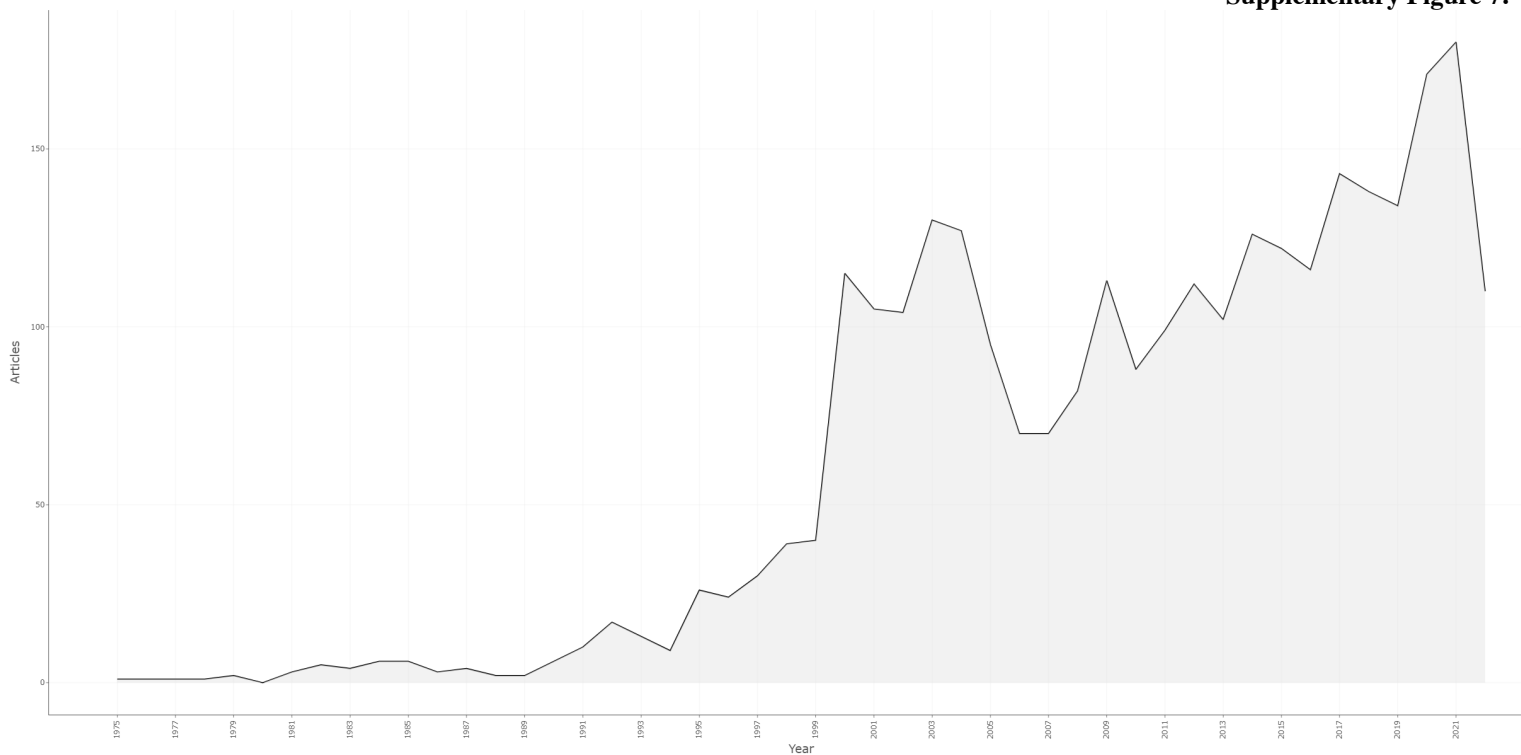 **B**

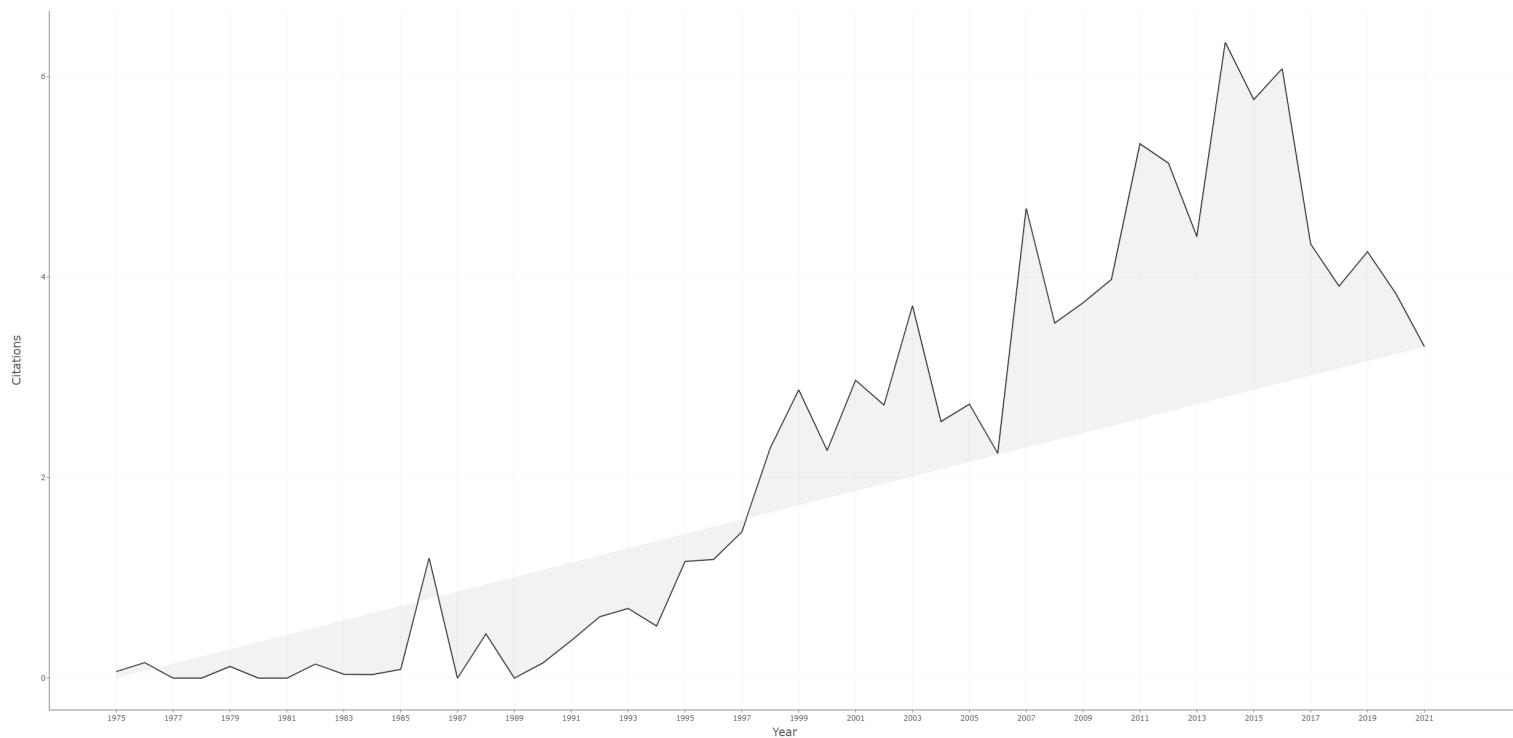

A

Supplementary Figure 8.

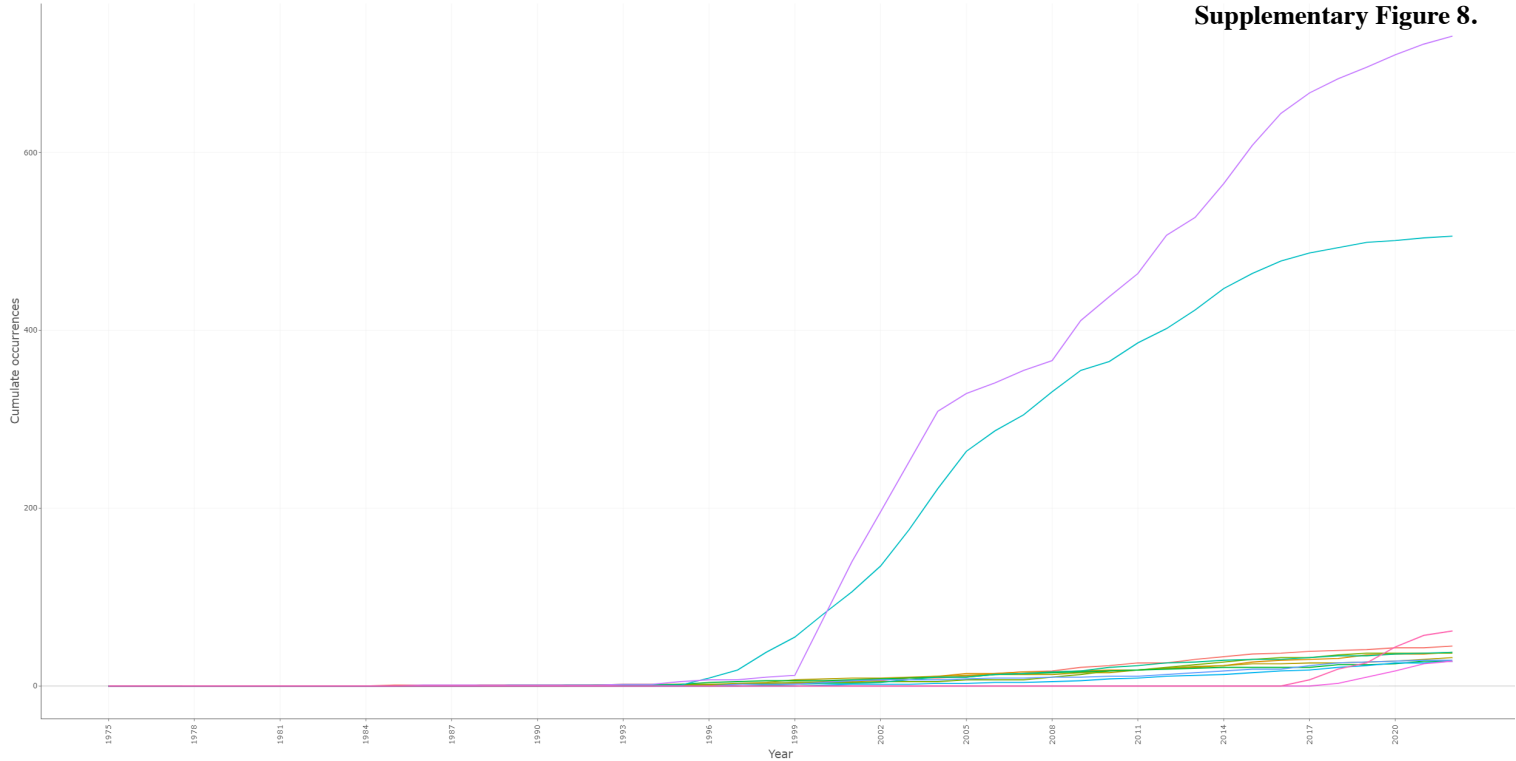

B





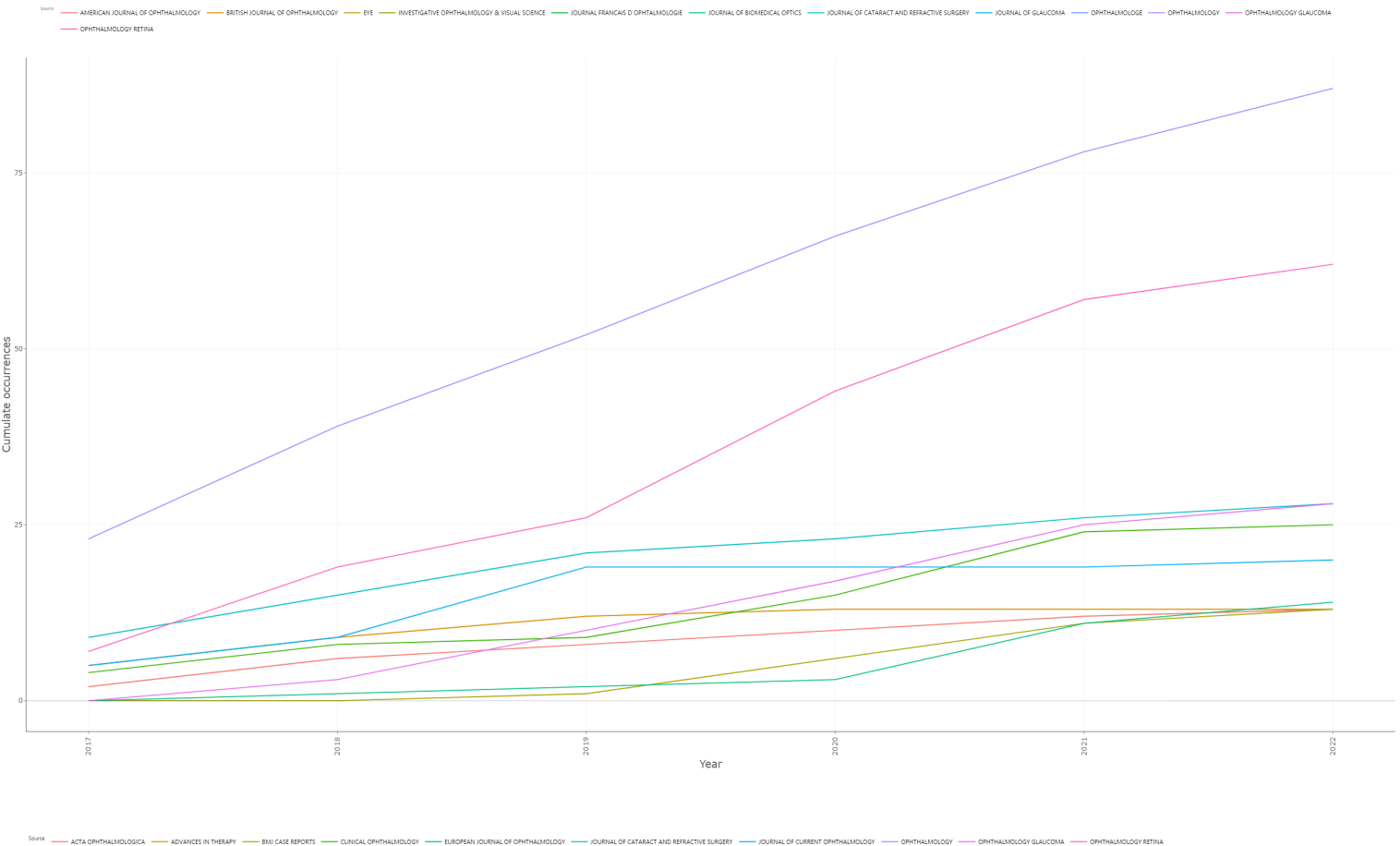

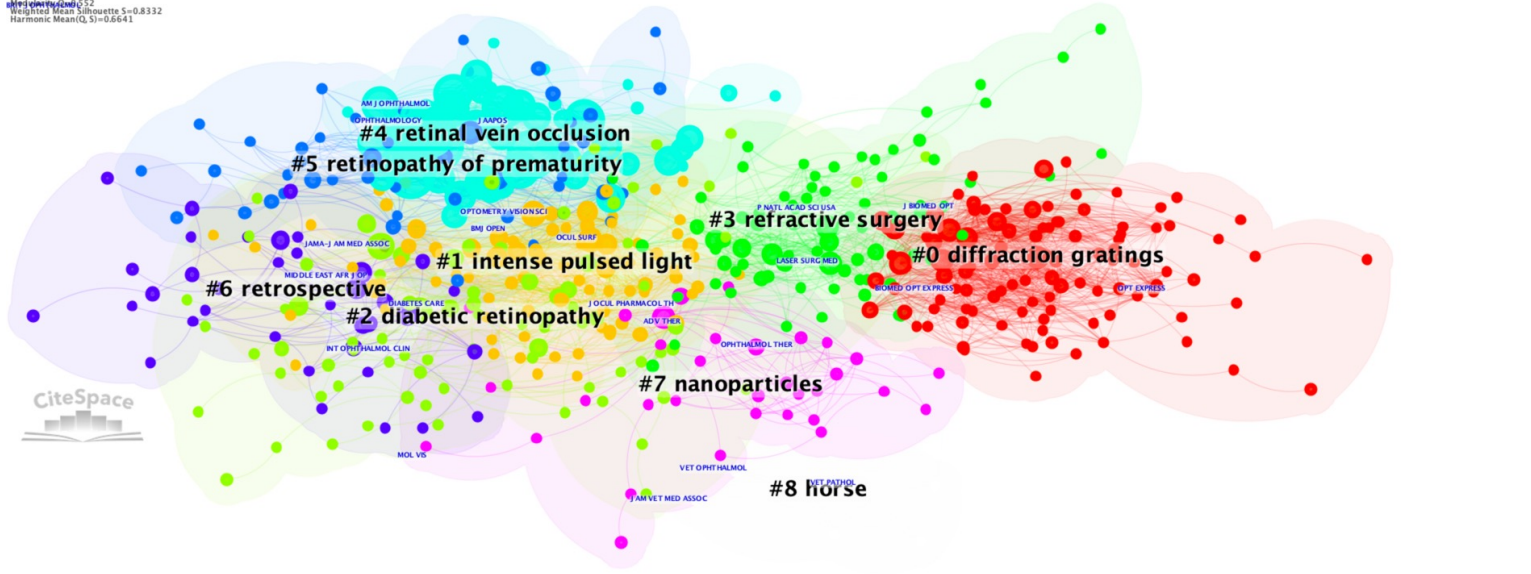

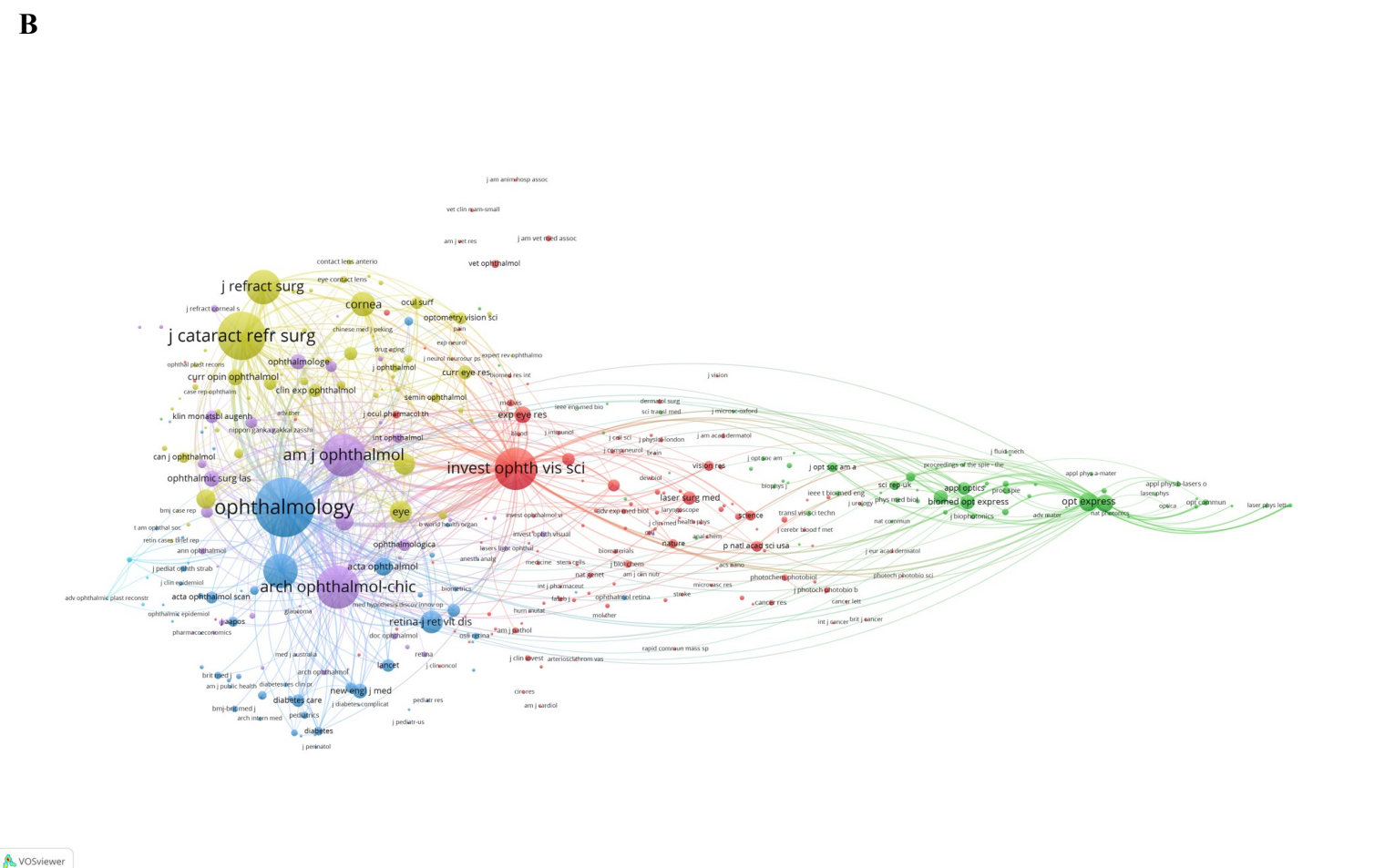

Supplementary Figure 10.



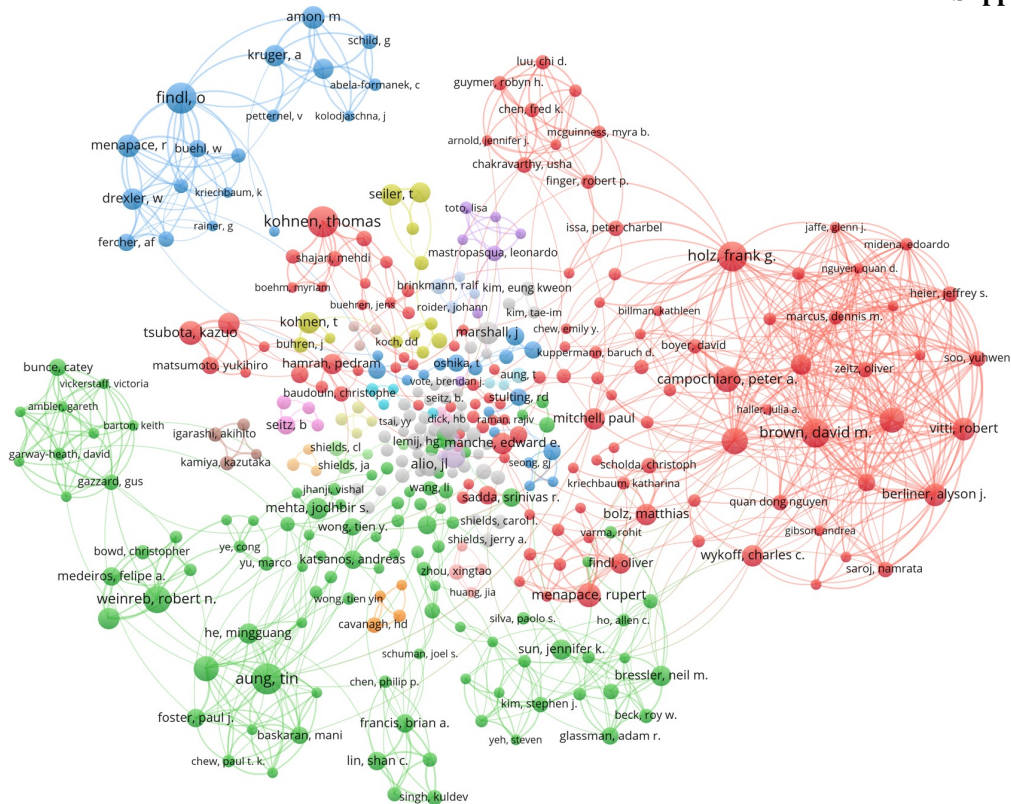

B

C

