Catalogue for supplementary figure:

The leave one out plot of the impact of ADHD on bone fractures and osteoporosis.....	1
The funnel plot of the impact of ADHD on bone fractures and osteoporosis.....	2
The scatter plot of the impact of ADHD on bone fractures and osteoporosis.....	3
The leave one out plot of the impact of ASD on bone fractures and osteoporosis	4
The funnel plot of the impact of ASD on bone fractures and osteoporosis.....	5
The scatter plot of the impact of ASD on bone fractures and osteoporosis.....	6
The leave one out plot of the impact of TS on bone fractures and osteoporosis.....	7
The funnel plot of the impact of TS on bone fractures and osteoporosis.....	8
The scatter plot of the impact of TS on bone fractures and osteoporosis.....	9
The leave one out plot of the impact of bone fractures and osteoporosis on psychiatric disorders...	10-12
The funnel plot of the impact of bone fractures and osteoporosis on psychiatric disorders.....	13-15
The scatter plot of the impact of bone fractures and osteoporosis on psychiatric disorders.....	16-18



A



B



C



D



E



F



G



H



I



J



K



L

THE LEAVE ONE OUT PLOT OF THE IMPACT OF ADHD ON BONE FRACTURES AND OSTEOPOROSIS
E.G(EXPOSURE-OUTCOME)

A: (ADHD-FRACTURE OF FEMUR); B: (ADHD-OSTEOPOROSIS);

C: (ADHD-OSTEOPOROSIS WITH PATHOLOGICAL FRACTURE (FG));

D: (ADHD-FRACTURE OF SHOULDER AND UPPER ARM); E : (ADHD-FRACTURE OF NECK);

F: (ADHD-FRACTURE OF RIB(S), STERNUM AND THORACIC SPINE);

G: (ADHD-FRACTURE OF SKULL AND FACIAL BONES); H: (ADHD-FRACTURE OF FOREARM);

I: (ADHD-FRACTURE AT WRIST AND HAND LEVEL); G: (ADHD-FRACTURE OF LOWER LEG, INCLUDING ANKLE);

K: (ADHD-FRACTURE OF LUMBAR SPINE AND PELVIS); L: (ADHD-FRACTURE OF FOOT, EXCEPT ANKLE)



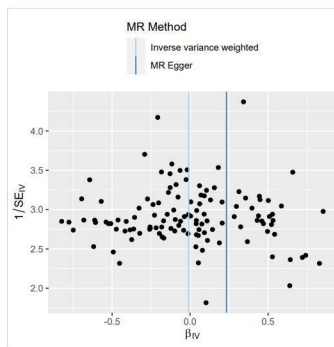

A



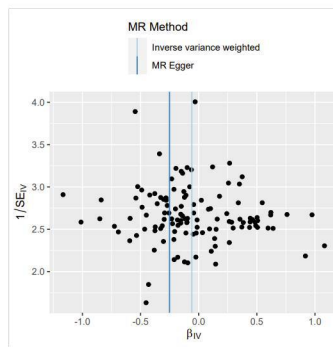

B



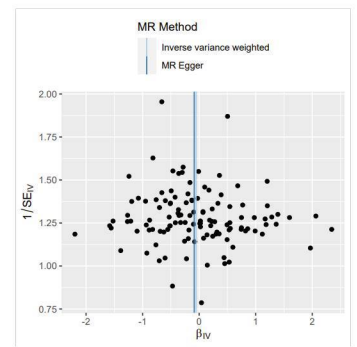

C



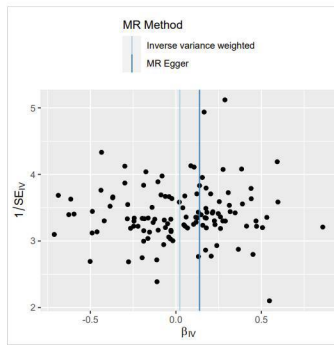

D



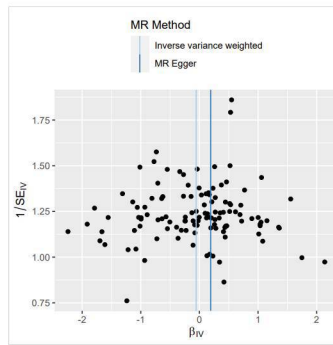

E



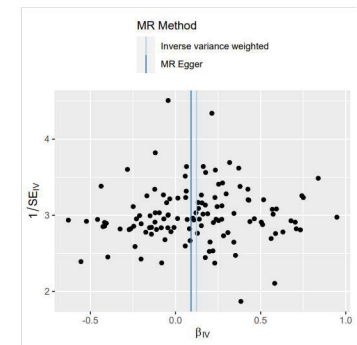

F



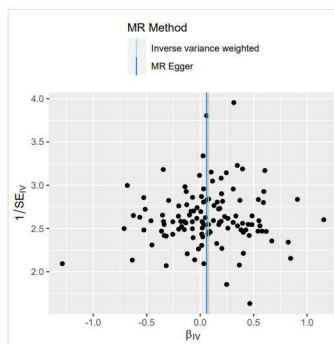

G



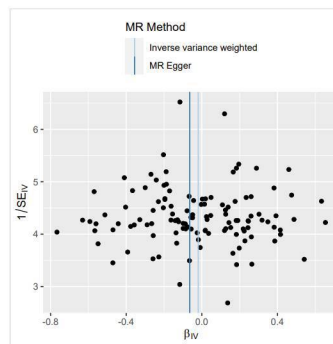

H



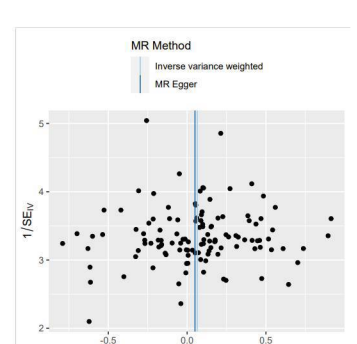

I



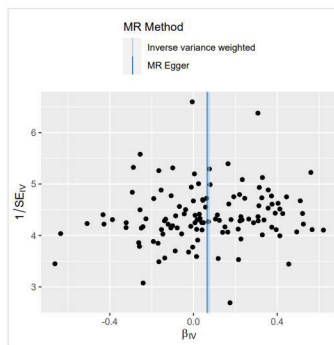

J



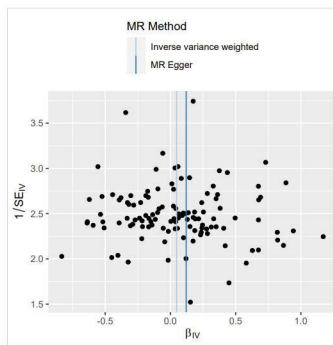

K



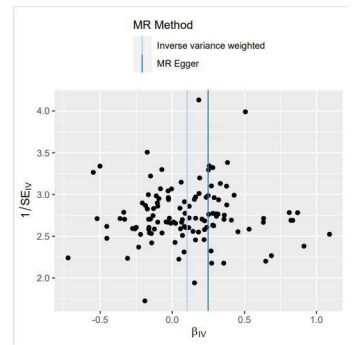

L

THE FUNNEL PLOT OF THE IMPACT OF ADHD ON BONE FRACTURES AND OSTEOPOROSIS
E.G(EXPOSURE-OUTCOME)

A: (ADHD-FRACTURE OF FEMUR); B: (ADHD-OSTEOPOROSIS);

C: (ADHD-OSTEOPOROSIS WITH PATHOLOGICAL FRACTURE (FG));

D: (ADHD-FRACTURE OF SHOULDER AND UPPER ARM);E : (ADHD-FRACTURE OF NECK);

F: (ADHD-FRACTURE OF RIB(S), STERNUM AND THORACIC SPINE);

G: (ADHD-FRACTURE OF SKULL AND FACIAL BONES); H: (ADHD-FRACTURE OF FOREARM);

I: (ADHD-FRACTURE AT WRIST AND HAND LEVEL); G: (ADHD-FRACTURE OF LOWER LEG, INCLUDING ANKLE);

K: (ADHD-FRACTURE OF LUMBAR SPINE AND PELVIS); L: (ADHD-FRACTURE OF FOOT, EXCEPT ANKLE)



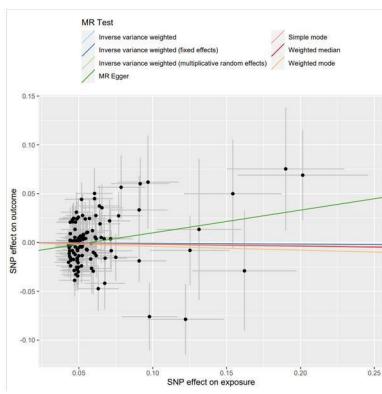

A



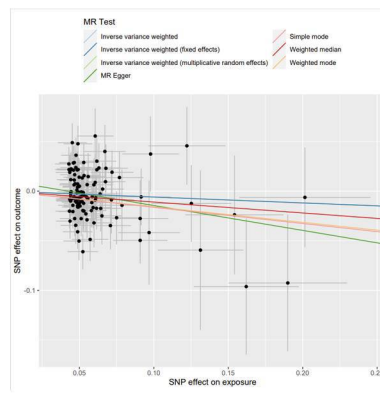

B



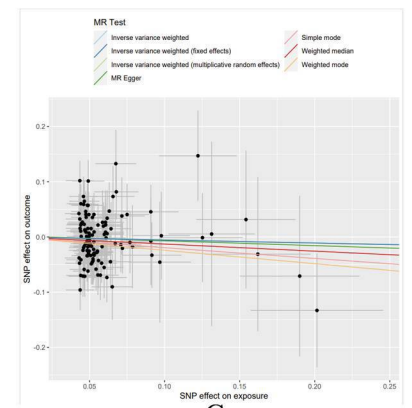

C



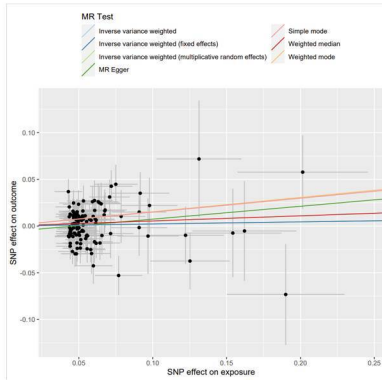

D



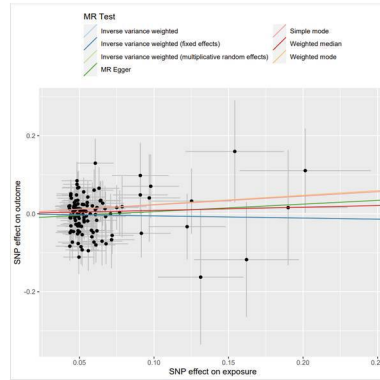

E



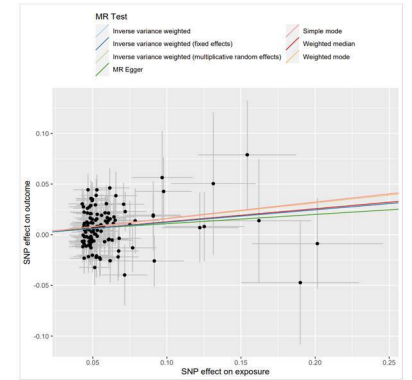

F



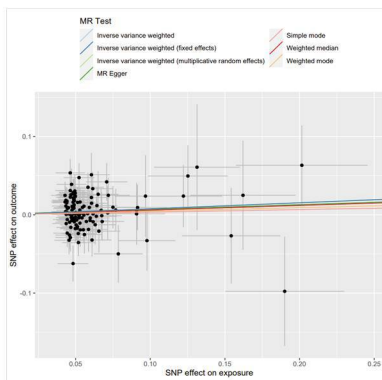

G



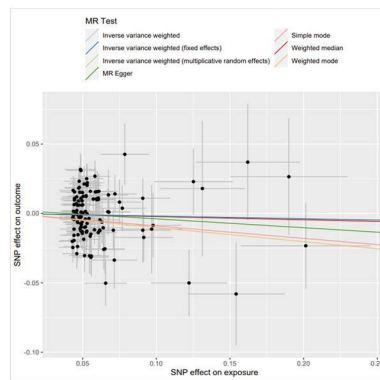

H



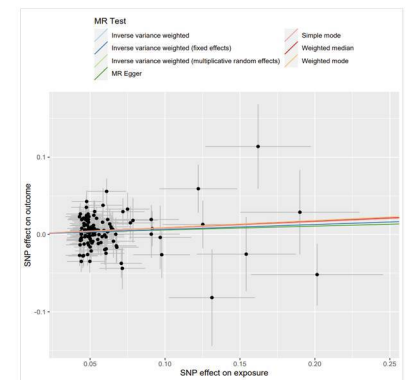

I



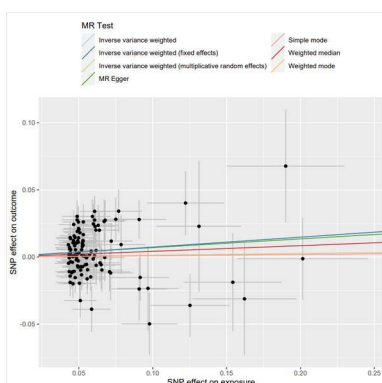

J



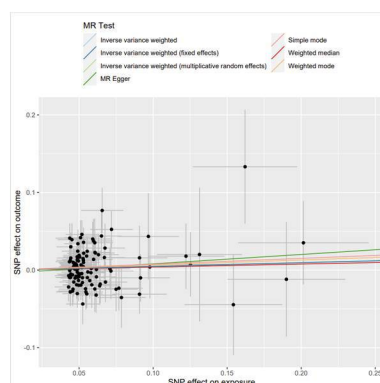

K



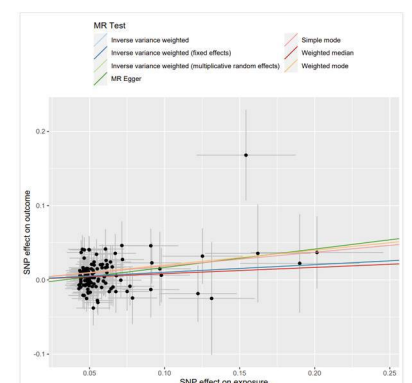

L

THE SCATTER PLOT OF THE IMPACT OF ADHD ON BONE FRACTURES AND OSTEOPOROSIS
E.G(EXPOSURE-OUTCOME)

A: (ADHD-FRACTURE OF FEMUR); B: (ADHD-OSTEOPOROSIS);

C: (ADHD-OSTEOPOROSIS WITH PATHOLOGICAL FRACTURE (FG));

D: (ADHD-FRACTURE OF SHOULDER AND UPPER ARM);E : (ADHD-FRACTURE OF NECK);

F: (ADHD-FRACTURE OF RIB(S), STERNUM AND THORACIC SPINE);

G: (ADHD-FRACTURE OF SKULL AND FACIAL BONES); H: (ADHD-FRACTURE OF FOREARM);

I: (ADHD-FRACTURE AT WRIST AND HAND LEVEL); G: (ADHD-FRACTURE OF LOWER LEG, INCLUDING ANKLE);

K: (ADHD-FRACTURE OF LUMBAR SPINE AND PELVIS); L: (ADHD-FRACTURE OF FOOT, EXCEPT ANKLE)

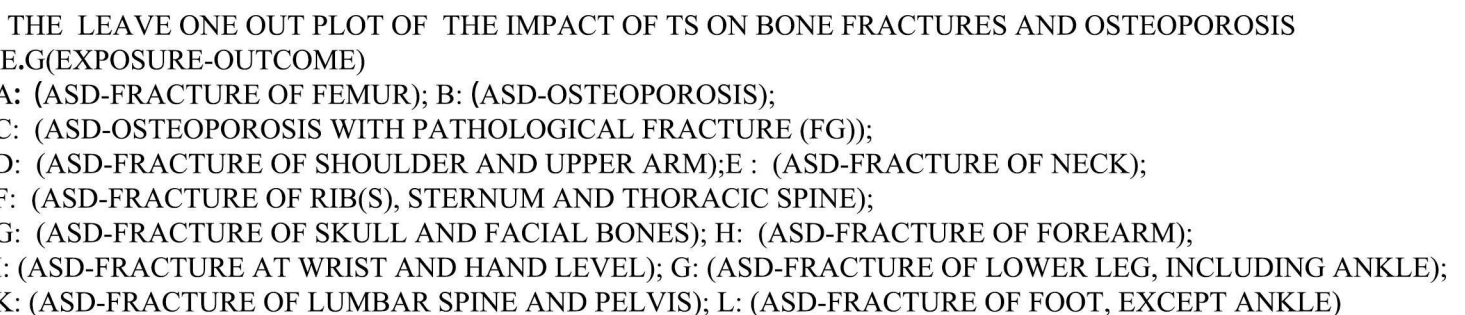

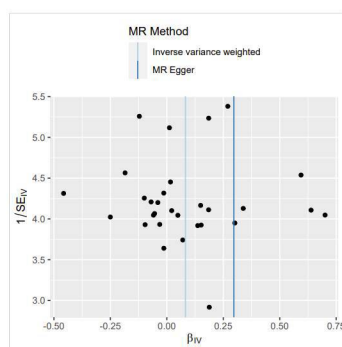

A



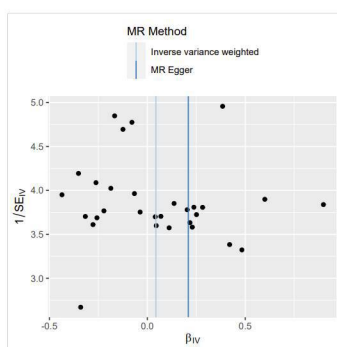

B



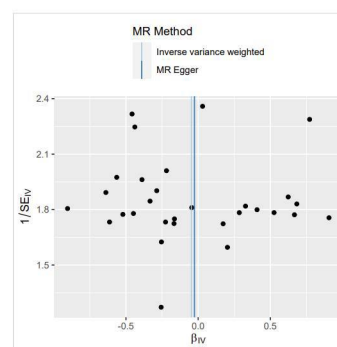

C



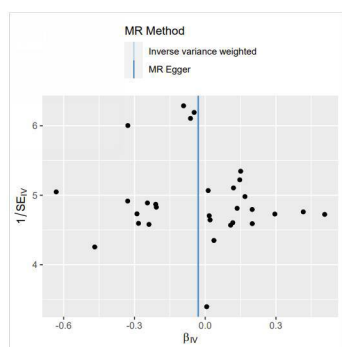

D



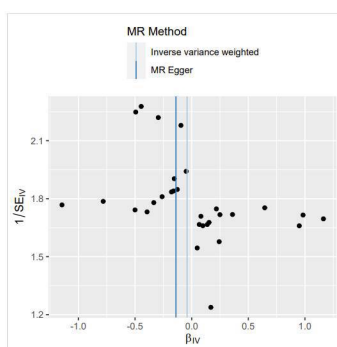

E



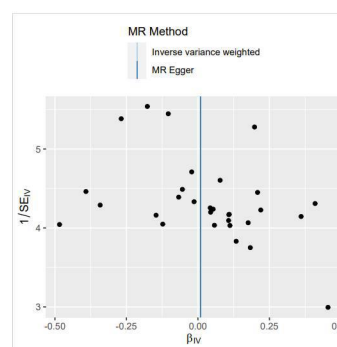

F



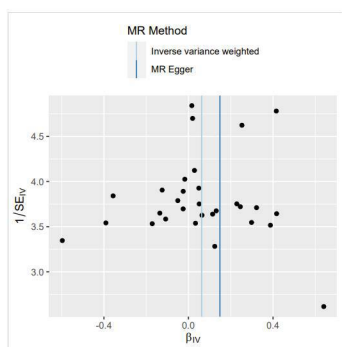

G



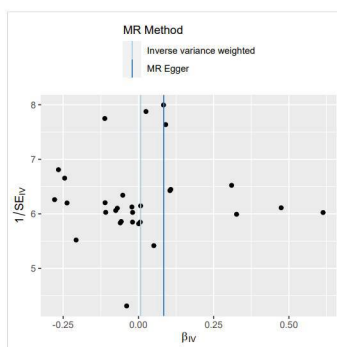

H



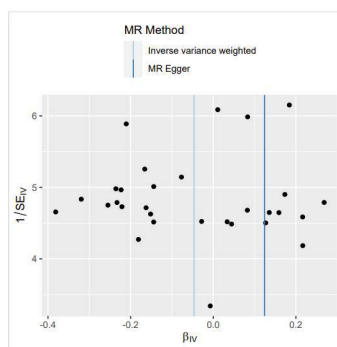

I



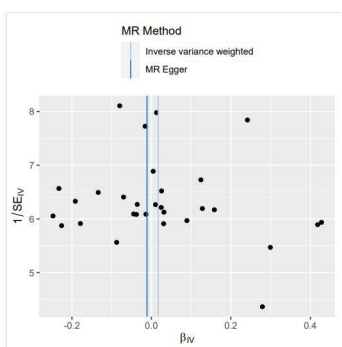

J



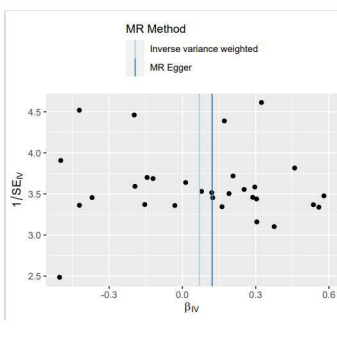

K



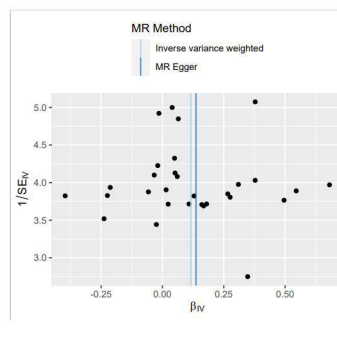

L

THE FUNNEL PLOT OF THE IMPACT OF ASD ON BONE FRACTURES AND OSTEOPOROSIS
E.G(EXPOSURE-OUTCOME)

A: (ASD-FRACTURE OF FEMUR); B: (ASD-OSTEOPOROSIS);

C: (ASD-OSTEOPOROSIS WITH PATHOLOGICAL FRACTURE (FG));

D: (ASD-FRACTURE OF SHOULDER AND UPPER ARM);E : (ASD-FRACTURE OF NECK);

F: (ASD-FRACTURE OF RIB(S), STERNUM AND THORACIC SPINE);

G: (ASD-FRACTURE OF SKULL AND FACIAL BONES); H: (ASD-FRACTURE OF FOREARM);

I: (ASD-FRACTURE AT WRIST AND HAND LEVEL); G: (ASD-FRACTURE OF LOWER LEG, INCLUDING ANKLE);

K: (ASD-FRACTURE OF LUMBAR SPINE AND PELVIS); L: (ASD-FRACTURE OF FOOT, EXCEPT ANKLE)



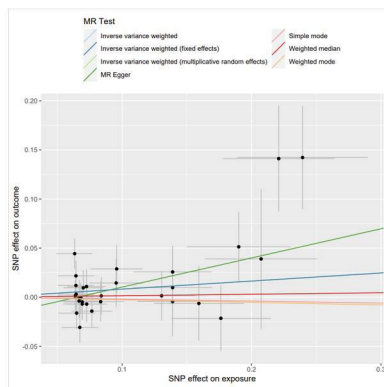

A



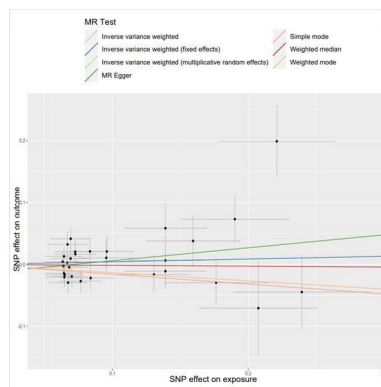

B



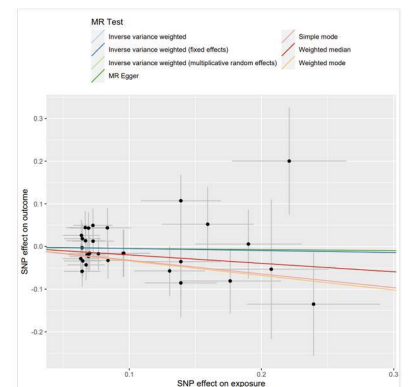

C



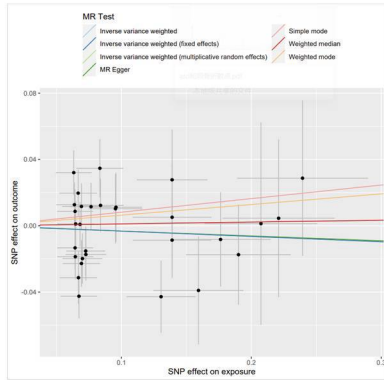

D



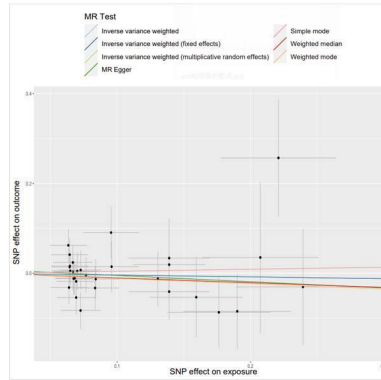

E



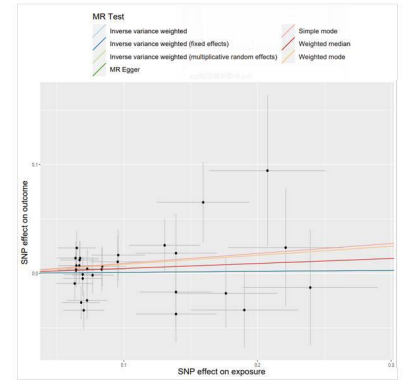

F



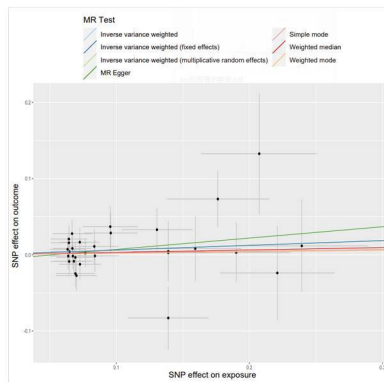

G



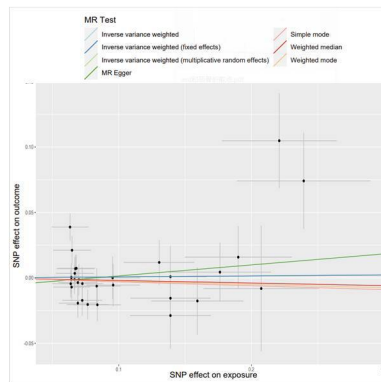

H



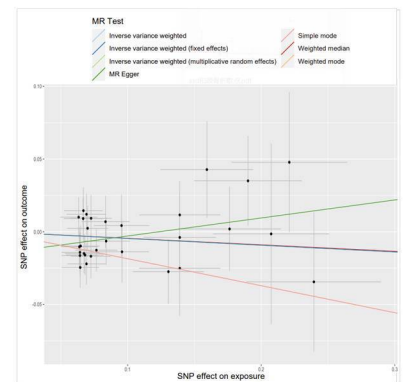

I



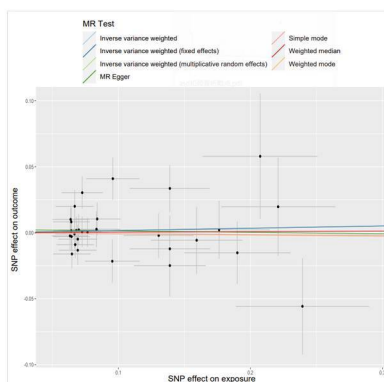

J



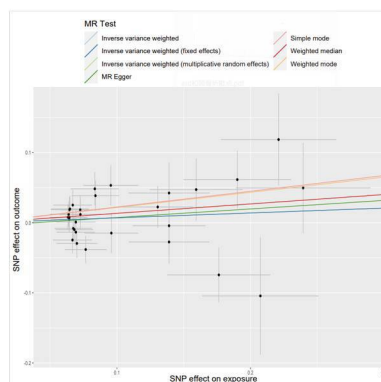

K



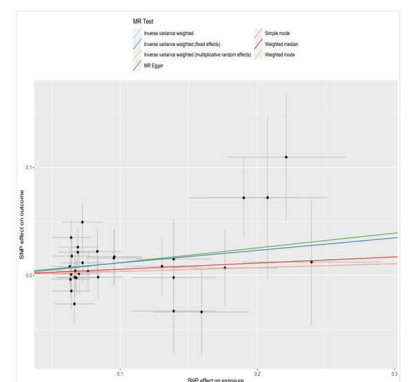

L

THE SCATTER PLOT OF THE IMPACT OF ASD ON BONE FRACTURES AND OSTEOPOROSIS

E.G(EXPOSURE-OUTCOME)

A: (ASD-FRACTURE OF FEMUR); B: (ASD-OSTEOPOROSIS);

C: (ASD-OSTEOPOROSIS WITH PATHOLOGICAL FRACTURE (FG));

D: (ASD-FRACTURE OF SHOULDER AND UPPER ARM); E : (ASD-FRACTURE OF NECK);

F: (ASD-FRACTURE OF RIB(S), STERNUM AND THORACIC SPINE);

G: (ASD-FRACTURE OF SKULL AND FACIAL BONES); H: (ASD-FRACTURE OF FOREARM);

I: (ASD-FRACTURE AT WRIST AND HAND LEVEL); G: (ASD-FRACTURE OF LOWER LEG, INCLUDING ANKLE);

K: (ASD-FRACTURE OF LUMBAR SPINE AND PELVIS); L: (ASD-FRACTURE OF FOOT, EXCEPT ANKLE)



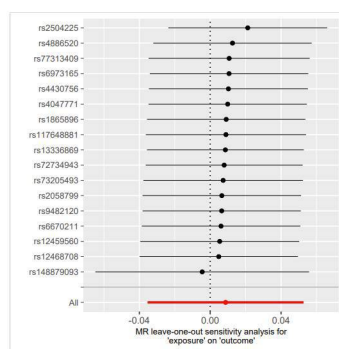

A



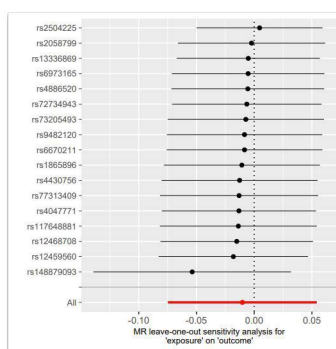

B



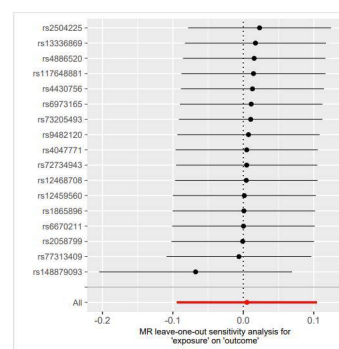

C



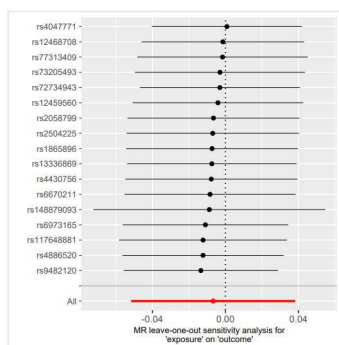

D



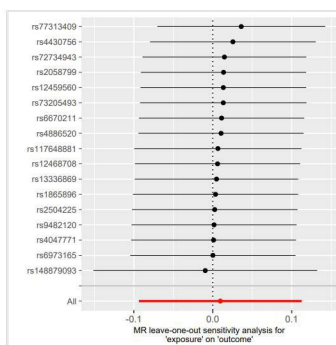

E



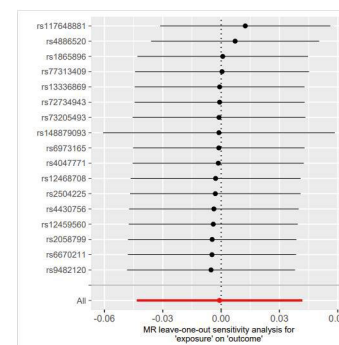

F



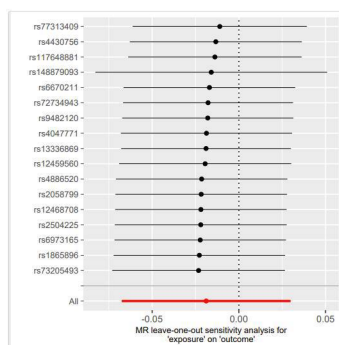

G



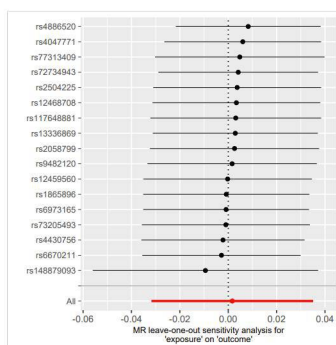

H



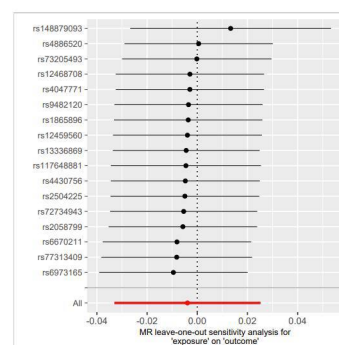

I



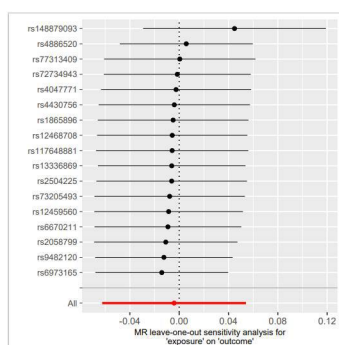

J



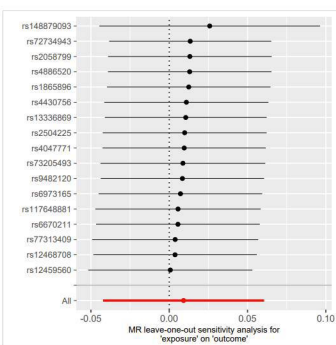

K



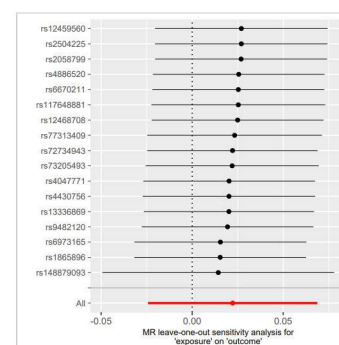

L

THE LEAVE ONE OUT PLOT OF THE IMPACT OF TS ON BONE FRACTURES AND OSTEOPOROSIS
E.G(EXPOSURE-OUTCOME)

A: (TS-FRACTURE OF FEMUR); B: (TS-OSTEOPOROSIS);

C: (TS-OSTEOPOROSIS WITH PATHOLOGICAL FRACTURE (FG));

D: (TS-FRACTURE OF SHOULDER AND UPPER ARM);E : (TS-FRACTURE OF NECK);

F: (TS-FRACTURE OF RIB(S), STERNUM AND THORACIC SPINE);

G: (TS-FRACTURE OF SKULL AND FACIAL BONES); H: (TS-FRACTURE OF FOREARM);

I: (TS-FRACTURE AT WRIST AND HAND LEVEL); G: (TS-FRACTURE OF LOWER LEG, INCLUDING ANKLE);

K: (TS-FRACTURE OF LUMBAR SPINE AND PELVIS); L: (TS-FRACTURE OF FOOT, EXCEPT ANKLE)



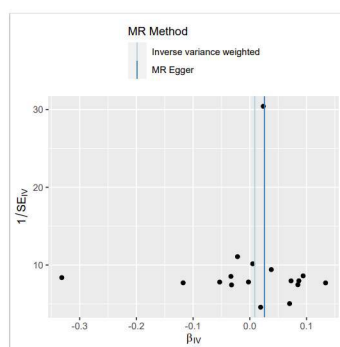

A



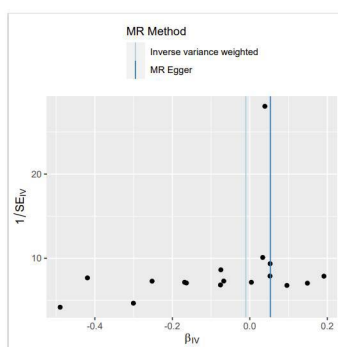

B



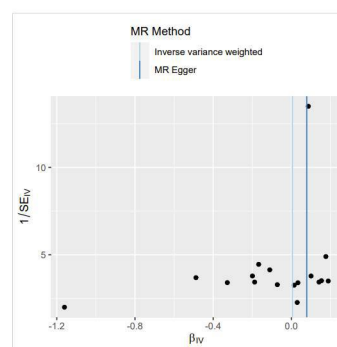

C



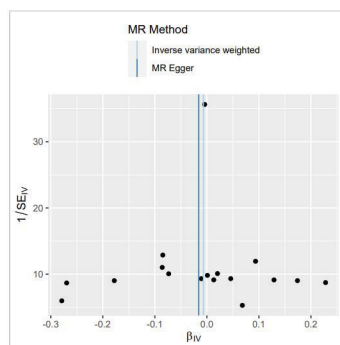

D



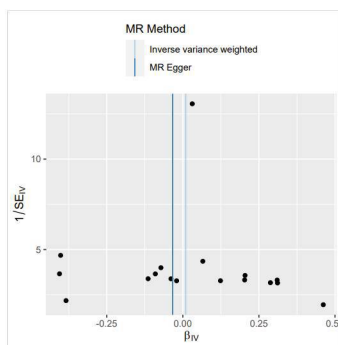

E



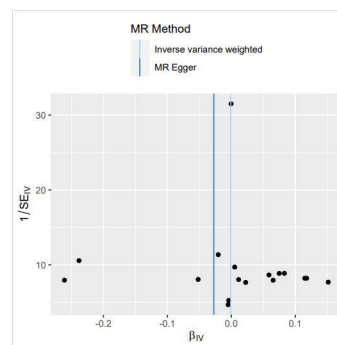

F



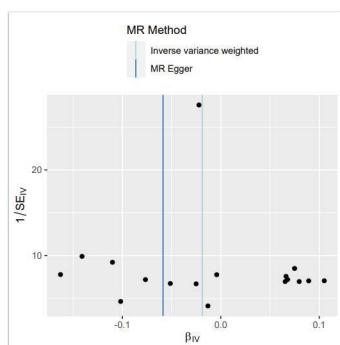

G



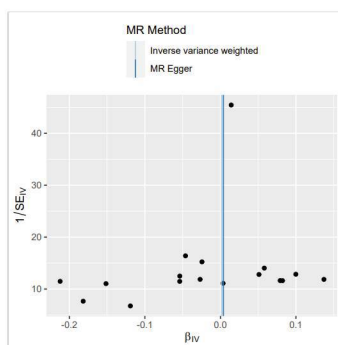

H



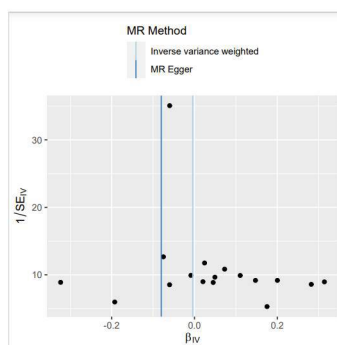

I



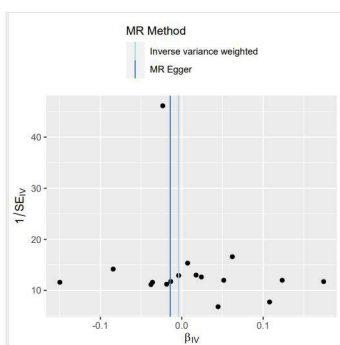

J



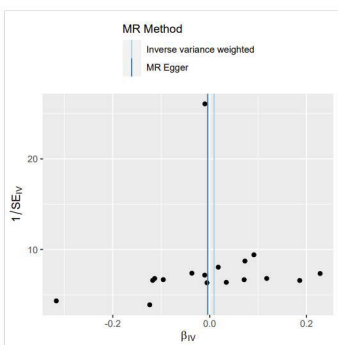

K



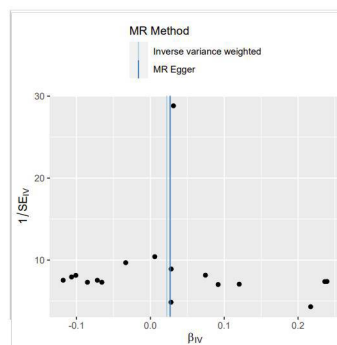

L

THE FUNNEL PLOT OF THE IMPACT OF TS ON BONE FRACTURES AND OSTEOPOROSIS
E.G(EXPOSURE-OUTCOME)

A: (TS-FRACTURE OF FEMUR); B: (TS-OSTEOPOROSIS);

C: (TS-OSTEOPOROSIS WITH PATHOLOGICAL FRACTURE (FG));

D: (TS-FRACTURE OF SHOULDER AND UPPER ARM); E : (TS-FRACTURE OF NECK);

F: (TS-FRACTURE OF RIB(S), STERNUM AND THORACIC SPINE);

G: (TS-FRACTURE OF SKULL AND FACIAL BONES); H: (TS-FRACTURE OF FOREARM);

I: (TS-FRACTURE AT WRIST AND HAND LEVEL); G: (TS-FRACTURE OF LOWER LEG, INCLUDING ANKLE);

K: (TS-FRACTURE OF LUMBAR SPINE AND PELVIS); L: (TS-FRACTURE OF FOOT, EXCEPT ANKLE)



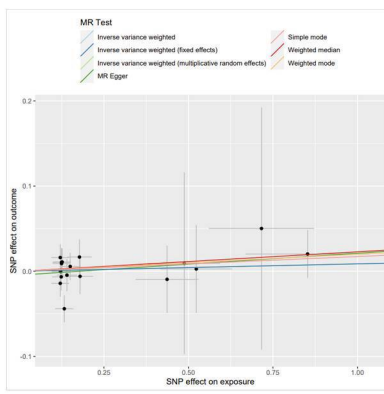

A



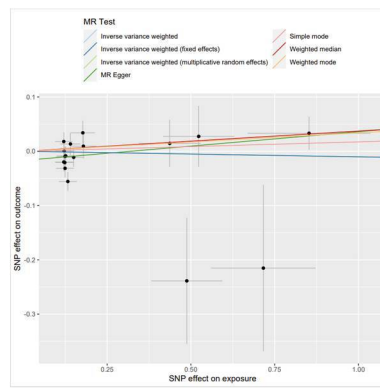

B



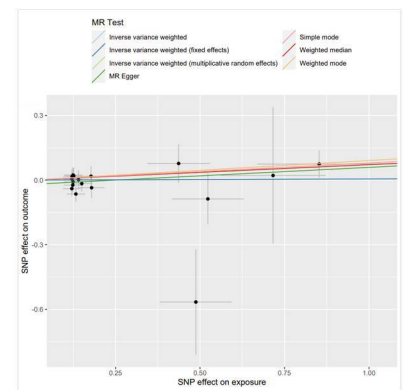

C



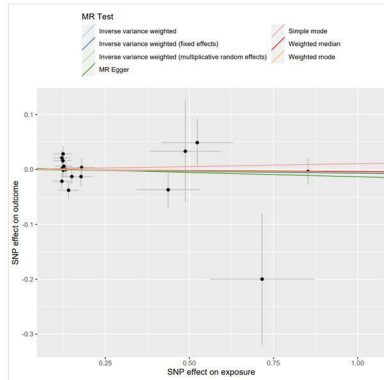

D



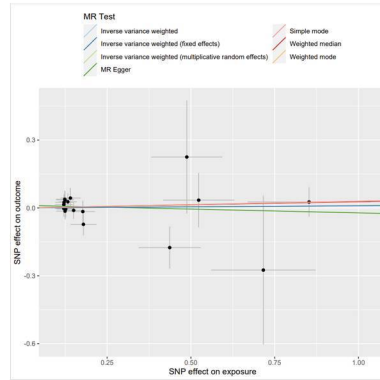

E



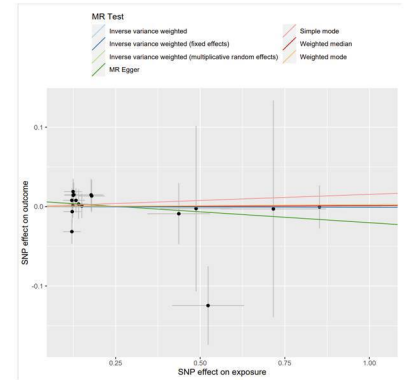

F



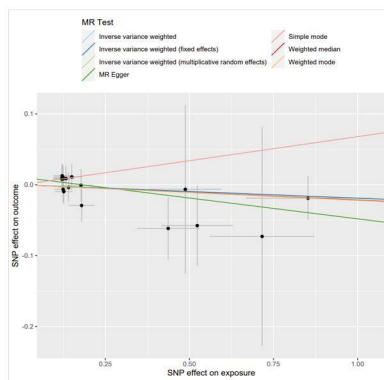

G



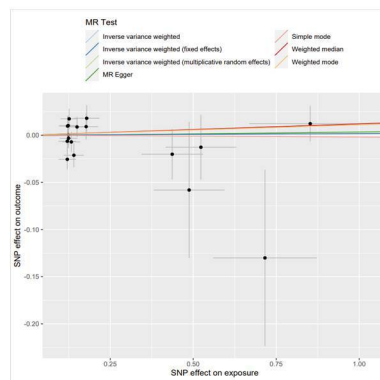

H



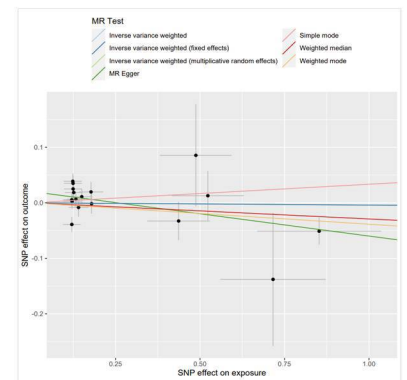

I



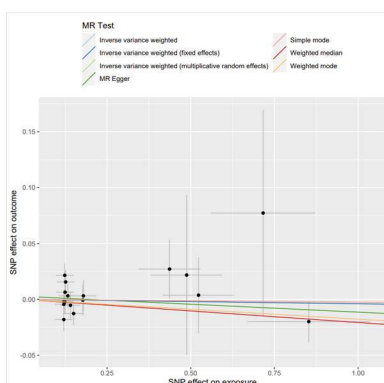

J



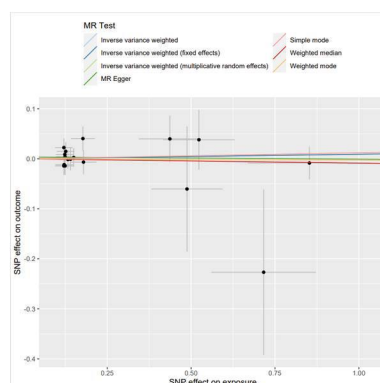

K



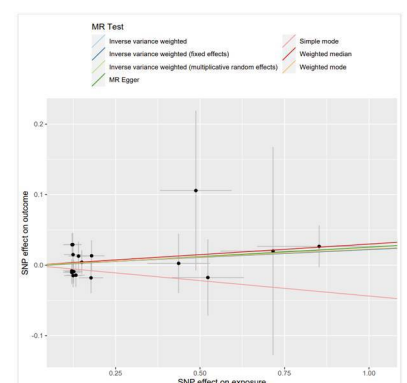

L

THE SCATTER PLOT OF THE IMPACT OF BONE FRACTURES AND OSTEOPOROSIS ON
THREE PSYCHIATRIC DISORDERS
E.G(EXPOSURE-OUTCOME)

A: (TS-FRACTURE OF FEMUR); B: (TS-OSTEOPOROSIS);

C: (TS-OSTEOPOROSIS WITH PATHOLOGICAL FRACTURE (FG));

D: (TS-FRACTURE OF SHOULDER AND UPPER ARM); E : (TS-FRACTURE OF NECK);

F: (TS-FRACTURE OF RIB(S), STERNUM AND THORACIC SPINE);

G: (TS-FRACTURE OF SKULL AND FACIAL BONES); H: (TS-FRACTURE OF FOREARM);

I: (TS-FRACTURE AT WRIST AND HAND LEVEL); G: (TS-FRACTURE OF LOWER LEG, INCLUDING ANKLE);

K: (TSD-FRACTURE OF LUMBAR SPINE AND PELVIS); L: (TSD-FRACTURE OF FOOT, EXCEPT ANKLE)



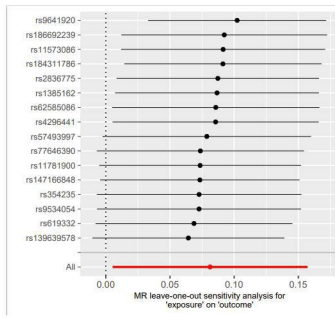

A



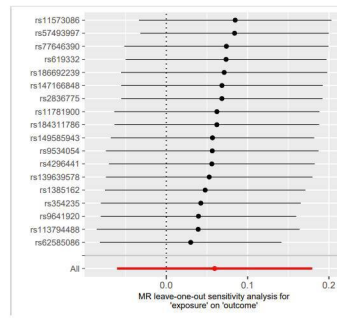

B



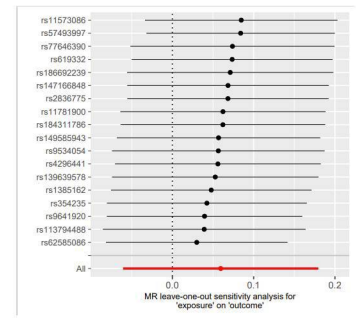

C



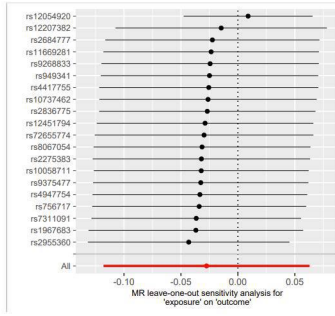

D



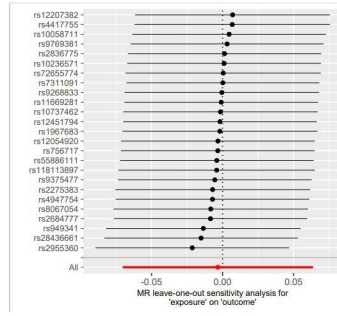

E



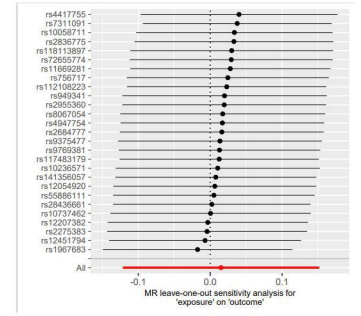

F



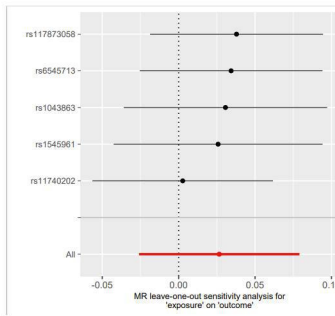

G



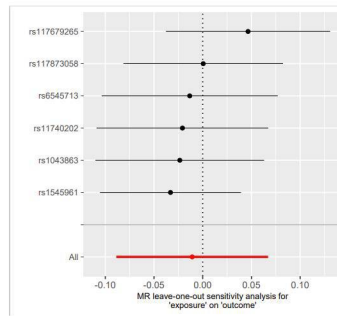

H



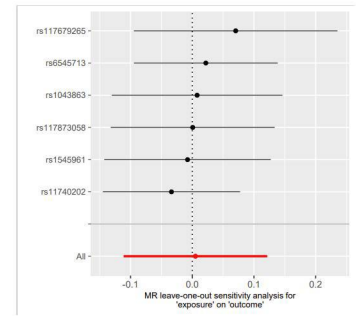

I



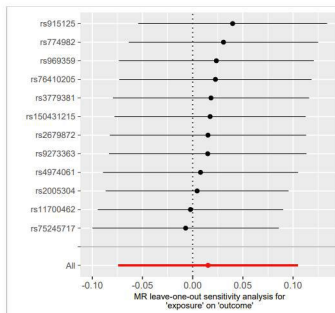

J



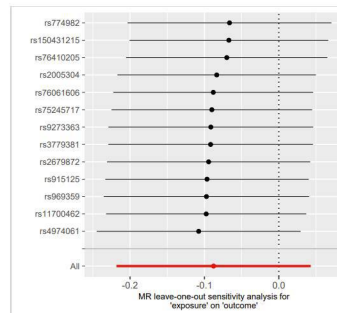

K



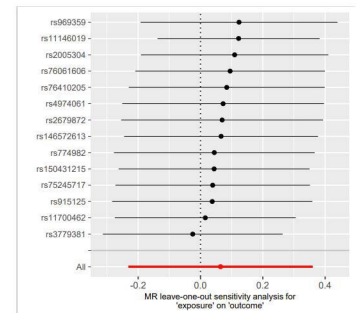

L

THE LEAVE ONE OUT PLOT OF THE IMPACT OF BONE FRACTURES AND OSTEOPOROSIS ON THREE PSYCHIATRIC DISORDERS
E.G(EXPOSURE-OUTCOME)

A: (FRACTURE OF FEMUR-ADHD); B: (FRACTURE OF FEMUR-ASD);
C: (FRACTURE OF FEMUR-TS); D: (OSTEOPOROSIS-ADHD);E: (OSTEOPOROSIS-ASD);F: (OSTEOPOROSIS-TS);
G: (OSTEOPOROSIS WITH PATHOLOGICAL FRACTURE (FG)-ADHD);
H: (OSTEOPOROSIS WITH PATHOLOGICAL FRACTURE (FG)-ASD);
I: (OSTEOPOROSIS WITH PATHOLOGICAL FRACTURE (FG)-TS);
G: (FRACTURE OF SHOULDER AND UPPER ARM-ADHD); K: (FRACTURE OF SHOULDER AND UPPER ARM-ASD);
L: (FRACTURE OF SHOULDER AND UPPER ARM-TS)



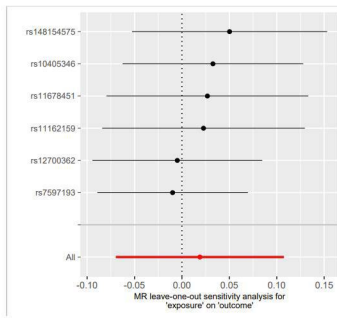

A



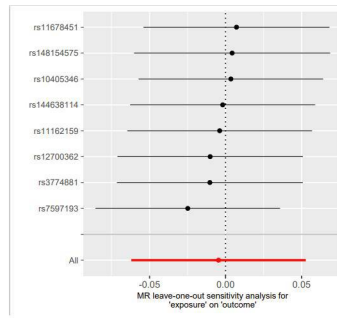

B



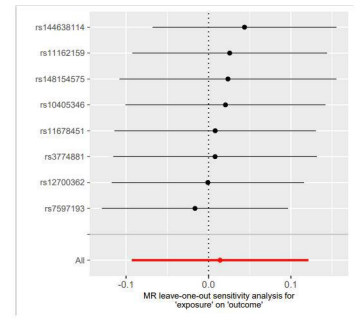

C



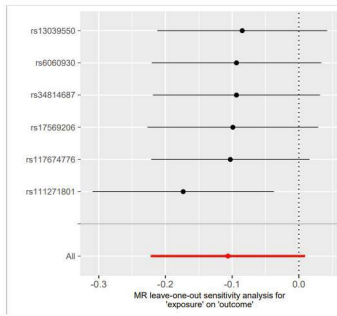

D



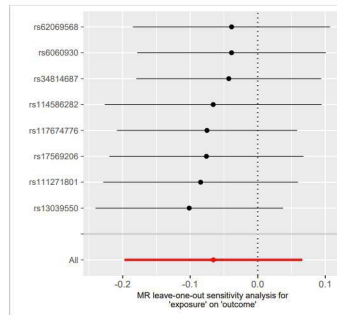

E



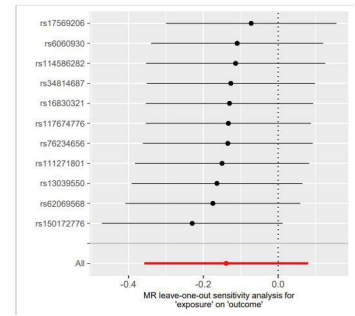

F



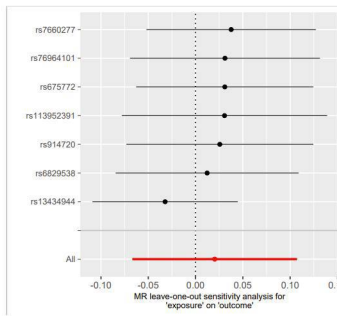

G



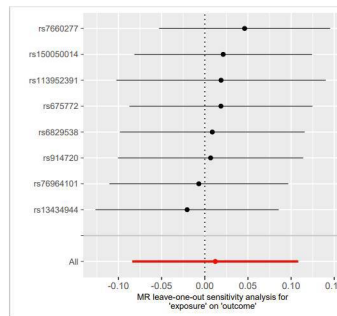

H



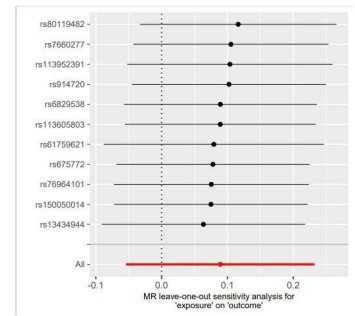

I



J



K



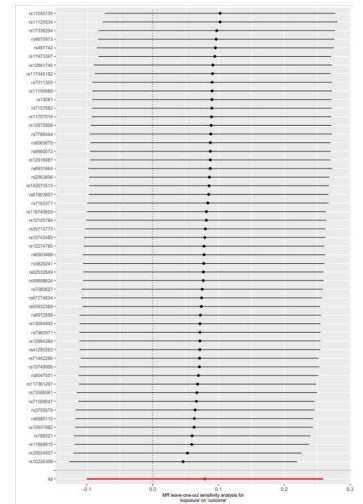

L

THE LEAVE ONE OUT PLOT OF THE IMPACT OF BONE FRACTURES AND OSTEOPOROSIS ON THREE PSYCHIATRIC DISORDERS
E.G(EXPOSURE-OUTCOME)

A: (FRACTURE OF NECK-ADHD); B: (FRACTURE OF NECK-ASD);
C: (FRACTURE OF NECK-TS); D: (FRACTURE OF RIB(S), STERNUM AND THORACIC SPINE-ADHD);
E: (FRACTURE OF RIB(S), STERNUM AND THORACIC SPINE-ASD);
F: (FRACTURE OF RIB(S), STERNUM AND THORACIC SPINE-TS);
G: (FRACTURE OF SKULL AND FACIAL BONES-ADHD); H: (FRACTURE OF SKULL AND FACIAL BONES-ASD);
I: (FRACTURE OF SKULL AND FACIAL BONES-TS); G: (FRACTURE OF FOREARM-ADHD);
K: (FRACTURE OF FOREARM-ASD); L: (FRACTURE OF FOREARM-TS)



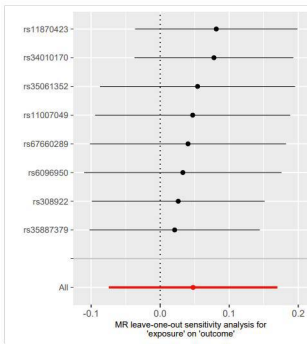

A



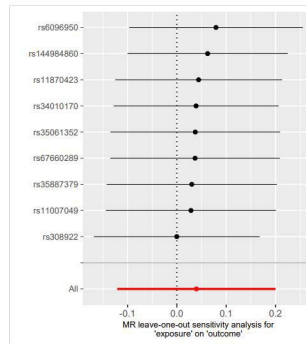

B



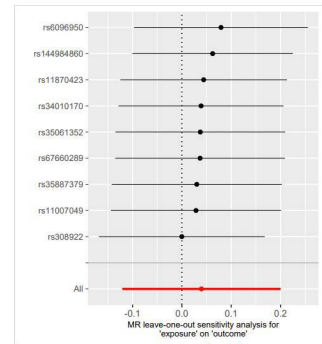

C



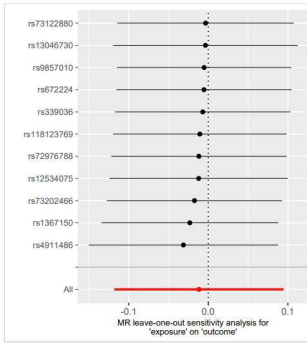

D



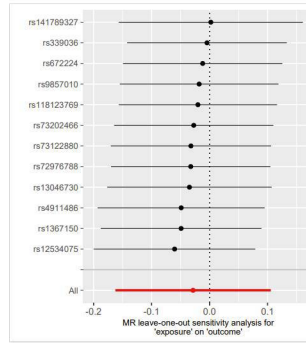

E



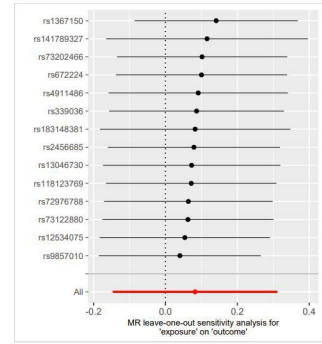

F



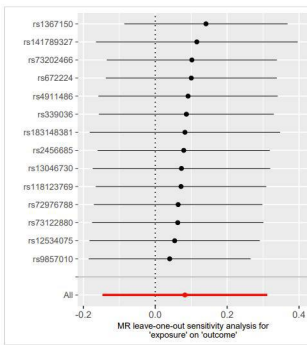

G



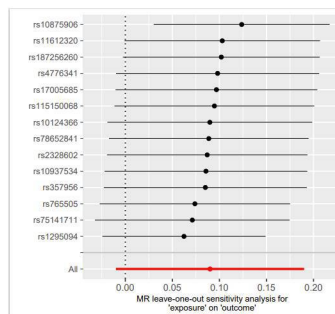

H



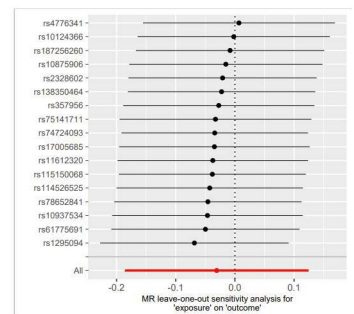

I



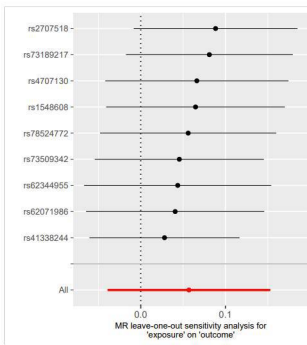

J



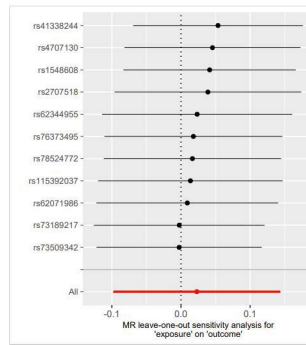

K



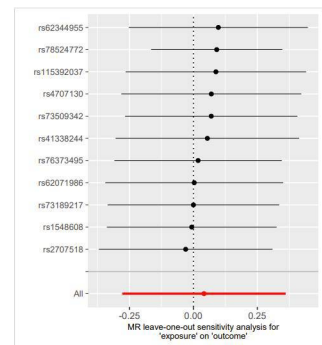

L

THE LEAVE ONE OUT PLOT OF THE IMPACT OF BONE FRACTURES AND OSTEOPOROSIS ON THREE PSYCHIATRIC DISORDERS
E.G(EXPOSURE-OUTCOME)

A: (FRACTURE AT WRIST AND HAND LEVEL-ADHD); B: (FRACTURE AT WRIST AND HAND LEVEL-ASD);
C: (FRACTURE AT WRIST AND HAND LEVEL-TS); D: (FRACTURE OF LOWER LEG, INCLUDING ANKLE-ADHD);
E: (FRACTURE OF LOWER LEG, INCLUDING ANKLE-ASD);
F: (FRACTURE OF LOWER LEG, INCLUDING ANKLE-TS);
G: (FRACTURE OF LUMBAR SPINE AND PELVIS-ADHD); H: (FRACTURE OF LUMBAR SPINE AND PELVIS-ASD);
I: (FRACTURE OF LUMBAR SPINE AND PELVIS-TS); G: (FRACTURE OF FOOT, EXCEPT ANKLE-ADHD);
K: (FRACTURE OF FOOT, EXCEPT ANKLE-ASD); L: (FRACTURE OF FOOT, EXCEPT ANKLE-TS)



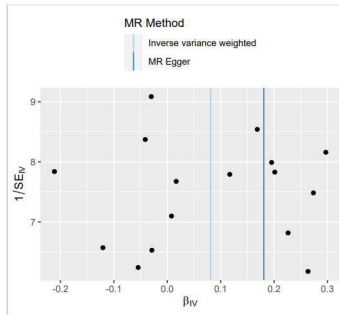

A



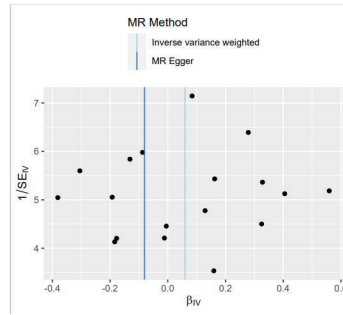

B



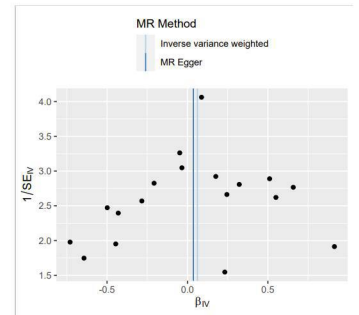

C



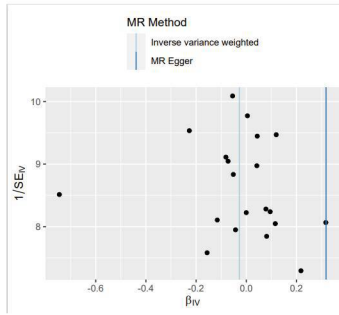

D



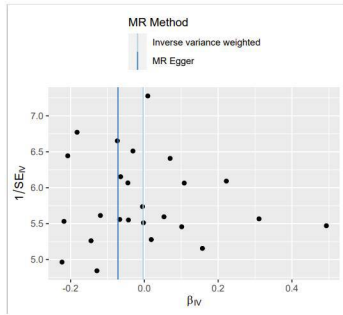

E



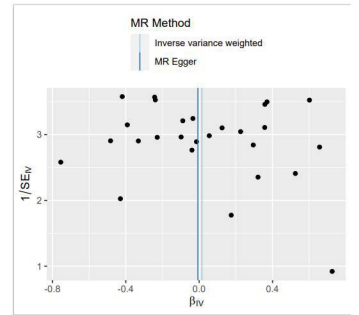

F



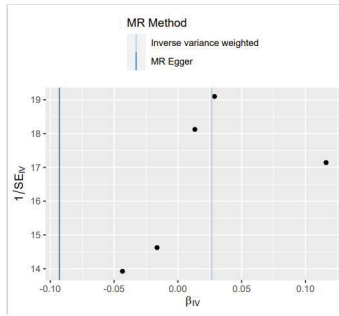

G



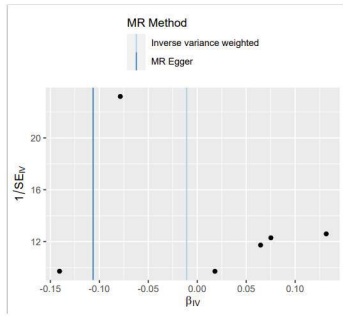

H



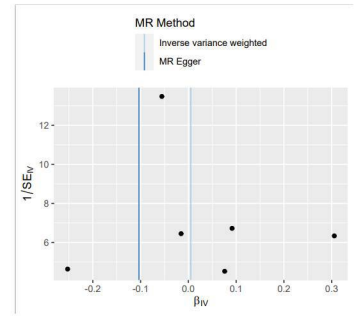

I



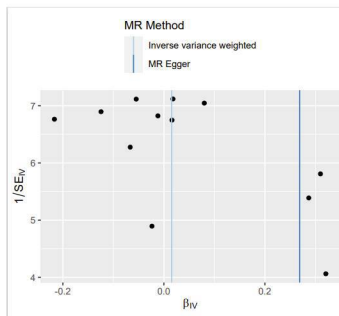

J



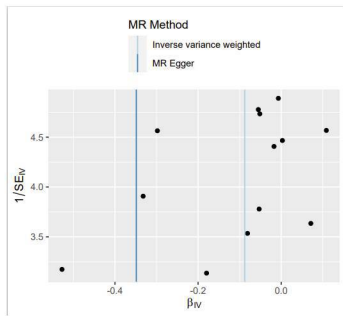

K



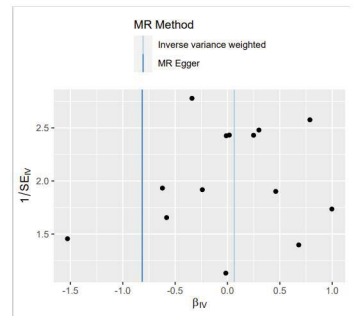

L

THE FUNNEL PLOT OF THE IMPACT OF BONE FRACTURES AND OSTEOPOROSIS ON THREE PSYCHIATRIC DISORDERS
E.G(EXPOSURE-OUTCOME)

A: (FRACTURE OF FEMUR-ADHD); B: (FRACTURE OF FEMUR-ASD);
C: (FRACTURE OF FEMUR-TS); D: (OSTEOPOROSIS-ADHD);E: (OSTEOPOROSIS-ASD);F: (OSTEOPOROSIS-TS);
G: (OSTEOPOROSIS WITH PATHOLOGICAL FRACTURE (FG)-ADHD);
H: (OSTEOPOROSIS WITH PATHOLOGICAL FRACTURE (FG)-ASD);
I: (OSTEOPOROSIS WITH PATHOLOGICAL FRACTURE (FG)-TS);
G: (FRACTURE OF SHOULDER AND UPPER ARM-ADHD); K: (FRACTURE OF SHOULDER AND UPPER ARM-ASD);
L: (FRACTURE OF SHOULDER AND UPPER ARM-TS)



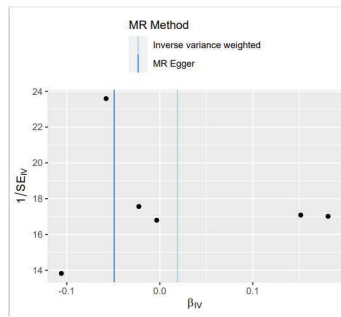

A



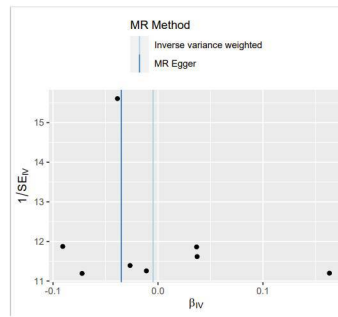

B



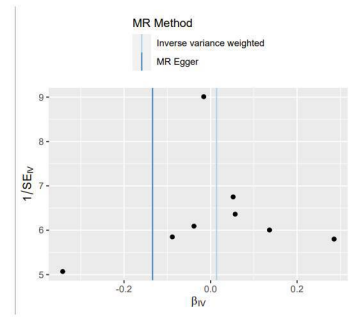

C



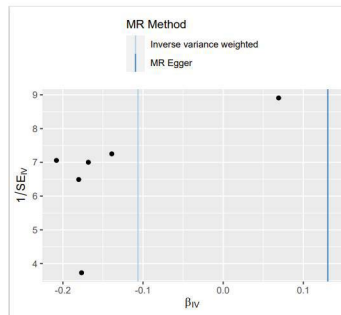

D



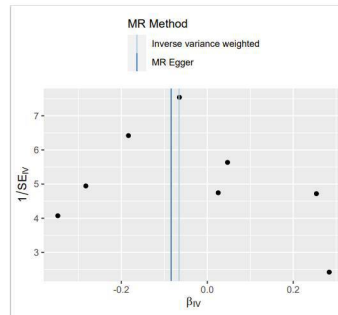

E



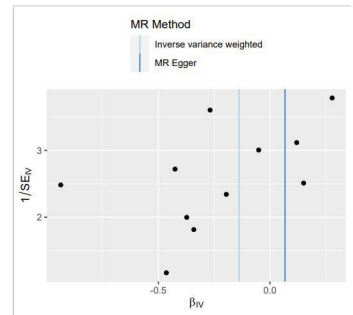

F



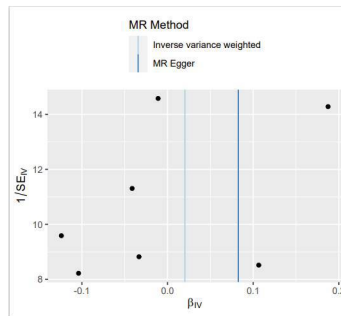

G



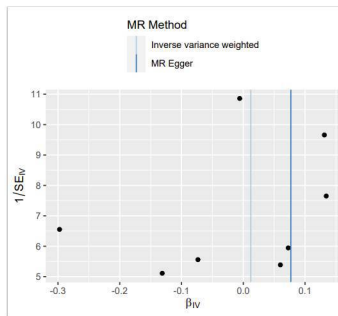

H



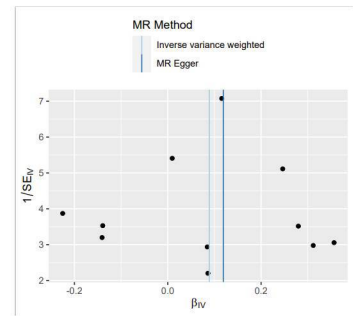

I



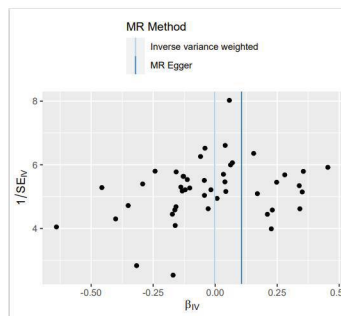

J



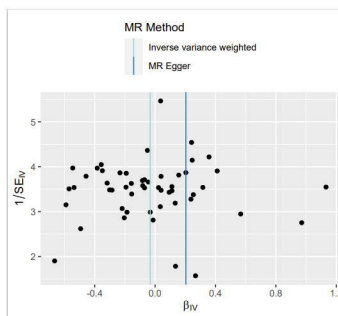

K



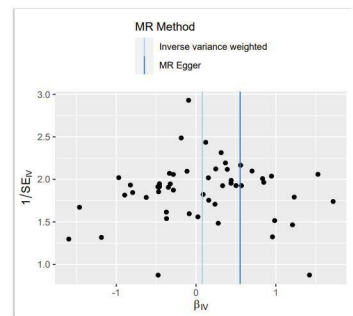

L

THE FUNNEL PLOT OF THE IMPACT OF BONE FRACTURES AND OSTEOPOROSIS ON THREE PSYCHIATRIC DISORDERS

E.G(EXPOSURE-OUTCOME)

A: (FRACTURE OF NECK-ADHD); B: (FRACTURE OF NECK-ASD);

C: (FRACTURE OF NECK-TS); D: (FRACTURE OF RIB(S), STERNUM AND THORACIC SPINE-ADHD);

E: (FRACTURE OF RIB(S), STERNUM AND THORACIC SPINE-ASD);

F: (FRACTURE OF RIB(S), STERNUM AND THORACIC SPINE-TS);

G: (FRACTURE OF SKULL AND FACIAL BONES-ADHD); H: (FRACTURE OF SKULL AND FACIAL BONES-ASD);

I: (FRACTURE OF SKULL AND FACIAL BONES-TS); G: (FRACTURE OF FOREARM-ADHD);

K: (FRACTURE OF FOREARM-ASD); L: (FRACTURE OF FOREARM-TS)



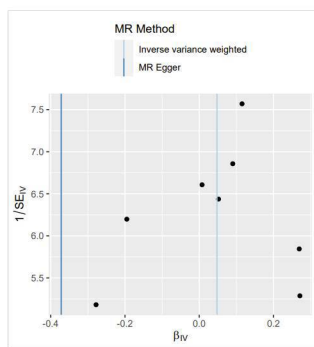

A



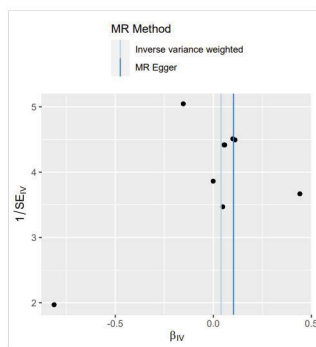

B



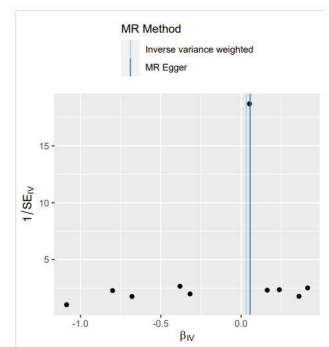

C



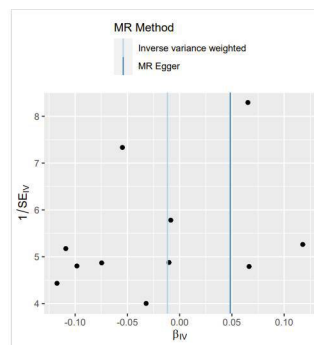

D



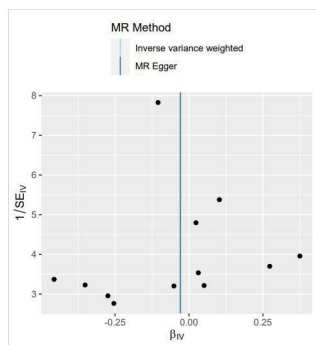

E



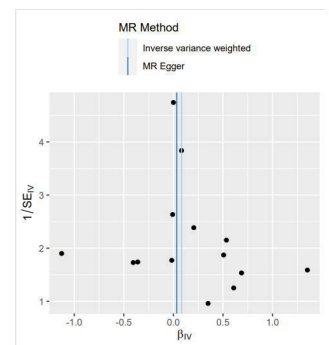

F



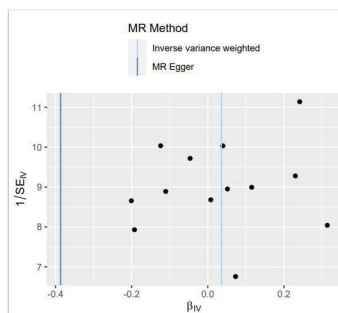

G



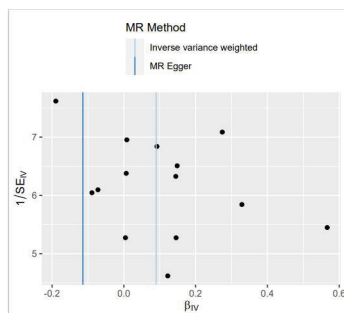

H



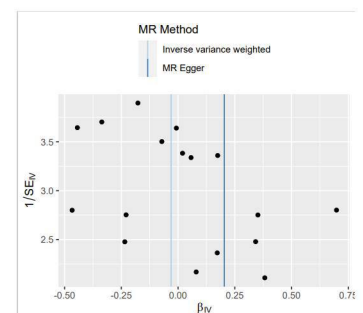

I



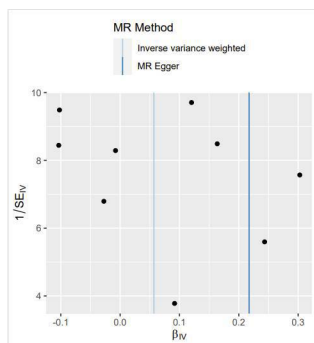

J



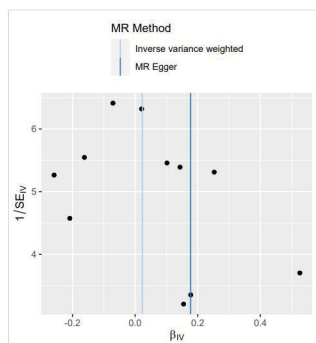

K

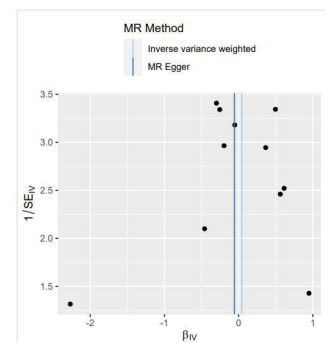

L

THE FUNNEL PLOT OF THE IMPACT OF BONE FRACTURES AND OSTEOPOROSIS ON THREE PSYCHIATRIC DISORDERS

E.G(EXPOSURE-OUTCOME)

- A: (FRACTURE AT WRIST AND HAND LEVEL-ADHD); B: (FRACTURE AT WRIST AND HAND LEVEL-ASD); C: (FRACTURE AT WRIST AND HAND LEVEL-TS); D: (FRACTURE OF LOWER LEG, INCLUDING ANKLE-ADHD); E: (FRACTURE OF LOWER LEG, INCLUDING ANKLE-ASD); F: (FRACTURE OF LOWER LEG, INCLUDING ANKLE-TS); G: (FRACTURE OF LUMBAR SPINE AND PELVIS-ADHD); H: (FRACTURE OF LUMBAR SPINE AND PELVIS-ASD); I: (FRACTURE OF LUMBAR SPINE AND PELVIS-TS); G: (FRACTURE OF FOOT, EXCEPT ANKLE-ADHD); K: (FRACTURE OF FOOT, EXCEPT ANKLE-ASD); L: (FRACTURE OF FOOT, EXCEPT ANKLE-TS)



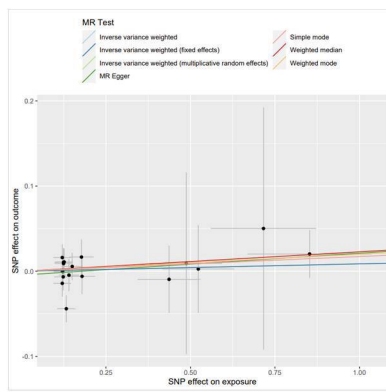

A



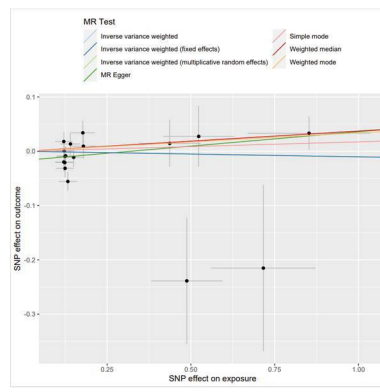

B



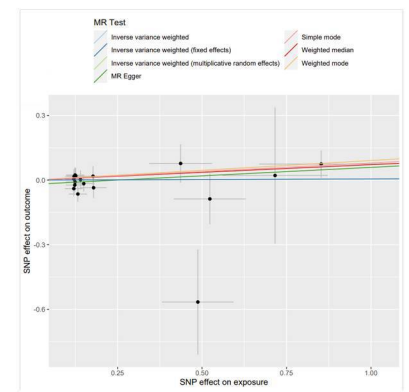

C



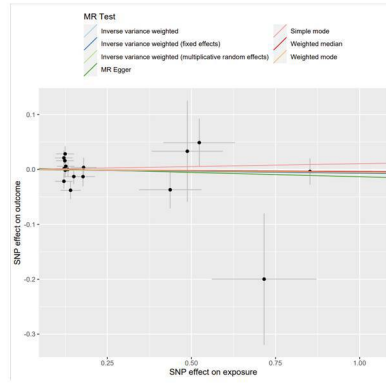

D



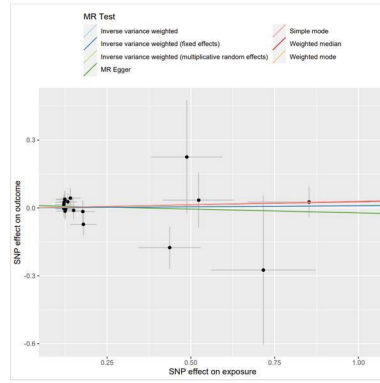

E



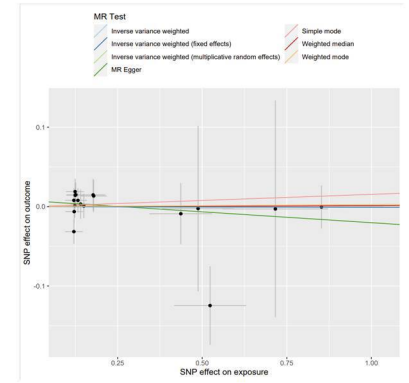

F



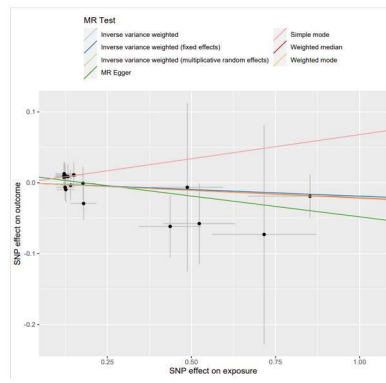

G



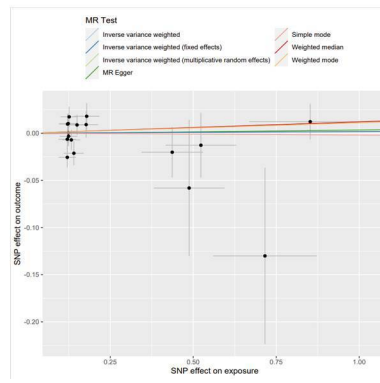

H



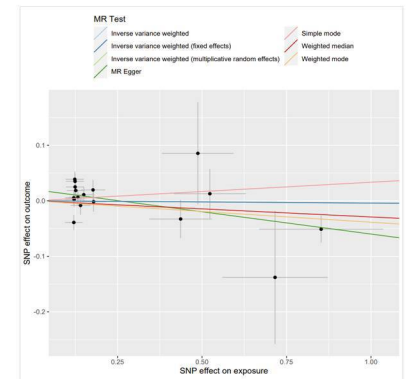

I



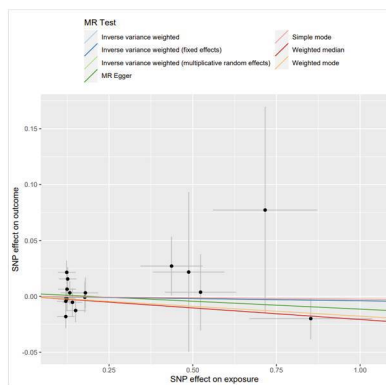

J



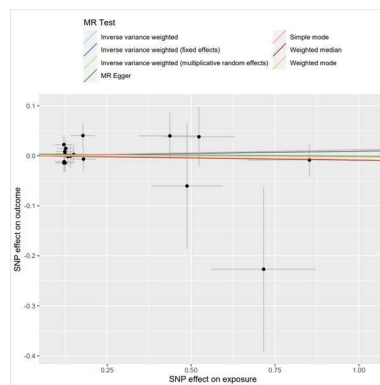

K



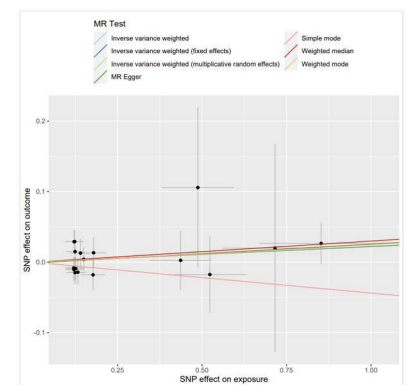

L

THE SCATTER PLOT OF THE IMPACT OF BONE FRACTURES AND OSTEOPOROSIS ON THREE PSYCHIATRIC DISORDERS
E.G(EXPOSURE-OUTCOME)

A: (FRACTURE OF FEMUR-ADHD); B: (FRACTURE OF FEMUR-ASD);
C: (FRACTURE OF FEMUR-TS); D: (OSTEOPOROSIS-ADHD);E: (OSTEOPOROSIS-ASD);F: (OSTEOPOROSIS-TS);
G: (OSTEOPOROSIS WITH PATHOLOGICAL FRACTURE (FG)-ADHD);
H: (OSTEOPOROSIS WITH PATHOLOGICAL FRACTURE (FG)-ASD);
I: (OSTEOPOROSIS WITH PATHOLOGICAL FRACTURE (FG)-TS);
G: (FRACTURE OF SHOULDER AND UPPER ARM-ADHD); K: (FRACTURE OF SHOULDER AND UPPER ARM-ASD);
L: (FRACTURE OF SHOULDER AND UPPER ARM-TS)



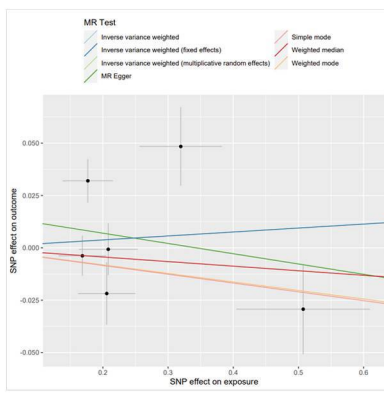

A



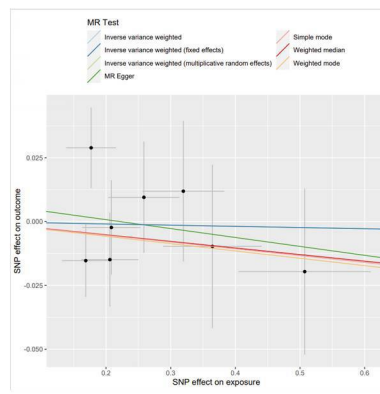

B



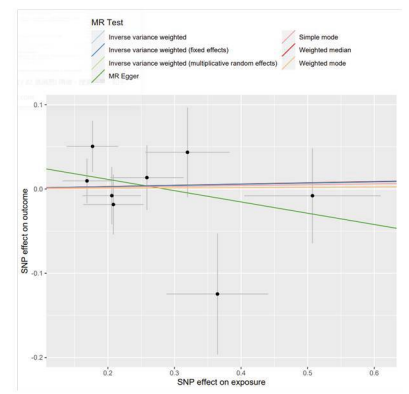

C



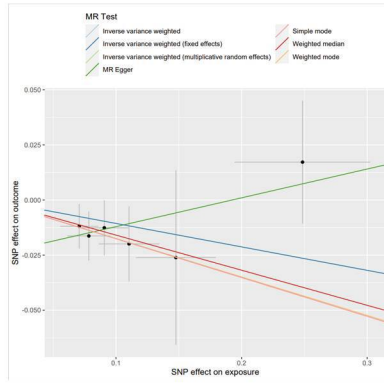

D



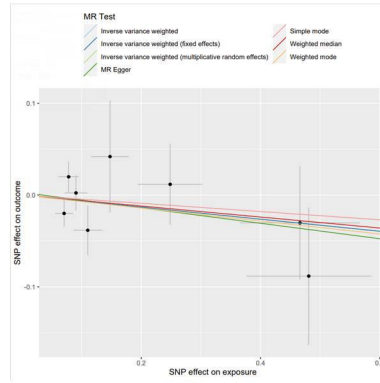

E



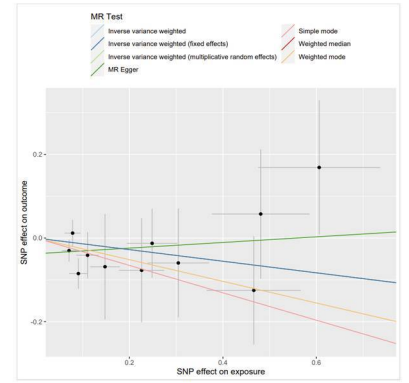

F



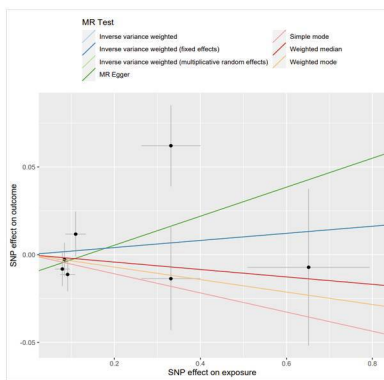

G



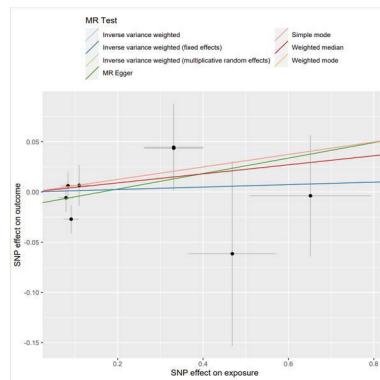

H



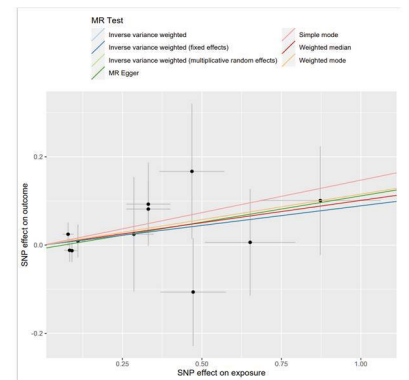

I



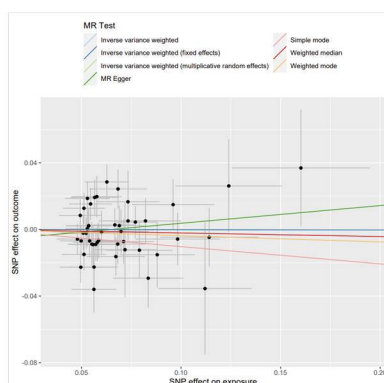

J



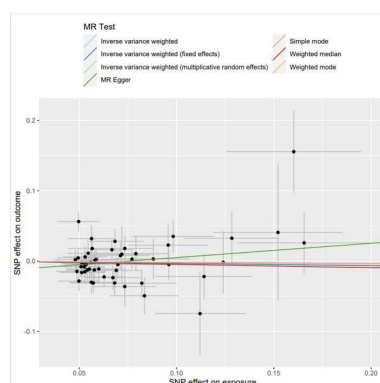

K



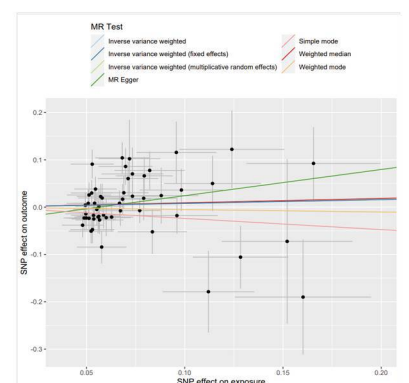

L

THE SCATTER PLOT OF THE IMPACT OF BONE FRACTURES AND OSTEOPOROSIS ON
THREE PSYCHIATRIC DISORDERS
E.G(EXPOSURE-OUTCOME)

A: (FRACTURE OF NECK-ADHD); B: (FRACTURE OF NECK-ASD);

C: (FRACTURE OF NECK-TS); D: (FRACTURE OF RIB(S), STERNUM AND THORACIC SPINE-ADHD);

E: (FRACTURE OF RIB(S), STERNUM AND THORACIC SPINE-ASD);

F: (FRACTURE OF RIB(S), STERNUM AND THORACIC SPINE-TS);

G: (FRACTURE OF SKULL AND FACIAL BONES-ADHD); H: (FRACTURE OF SKULL AND FACIAL BONES-ASD);

I: (FRACTURE OF SKULL AND FACIAL BONES-TS); G: (FRACTURE OF FOREARM-ADHD);

K: (FRACTURE OF FOREARM-ASD); L: (FRACTURE OF FOREARM-TS)



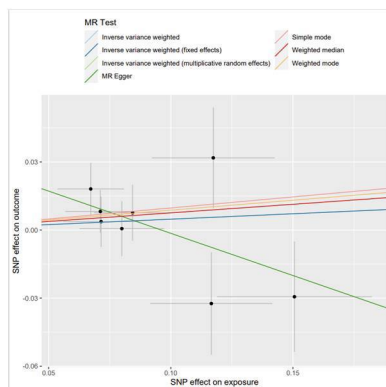

A



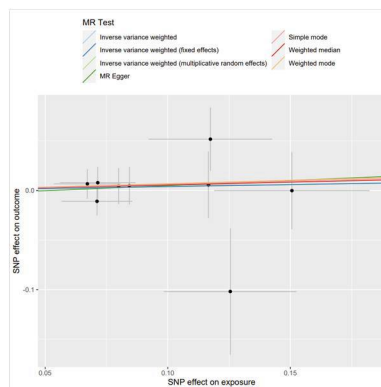

B



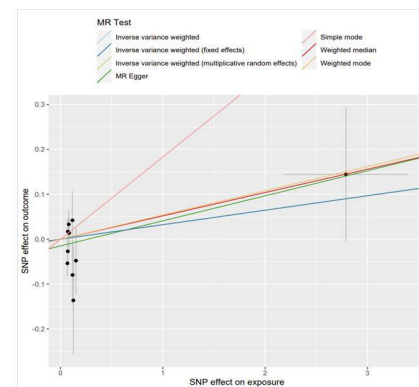

C



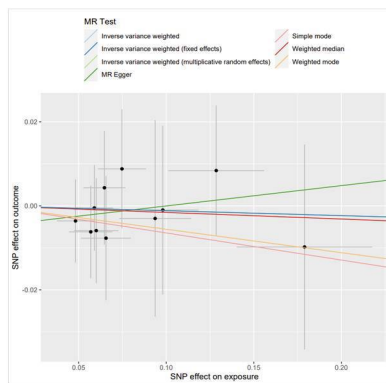

D



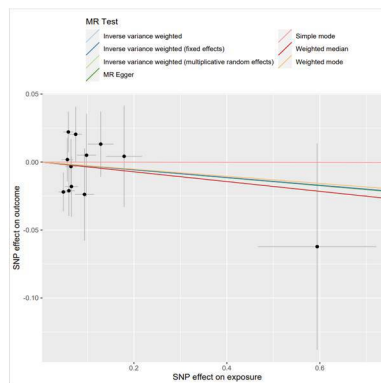

E



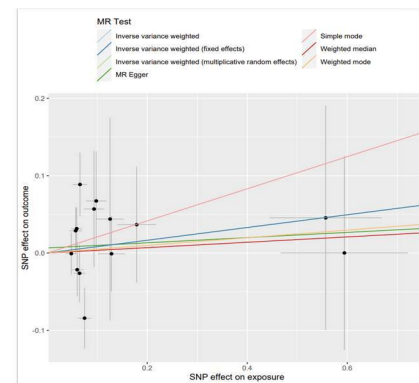

F



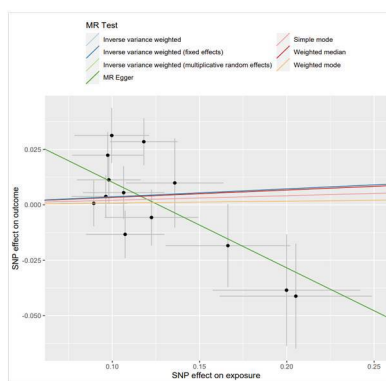

G



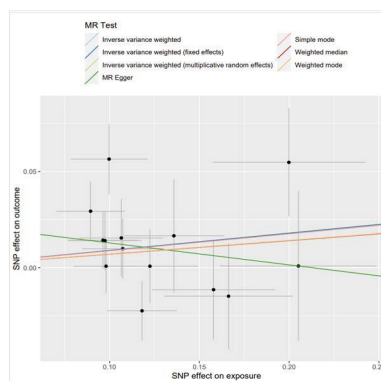

H



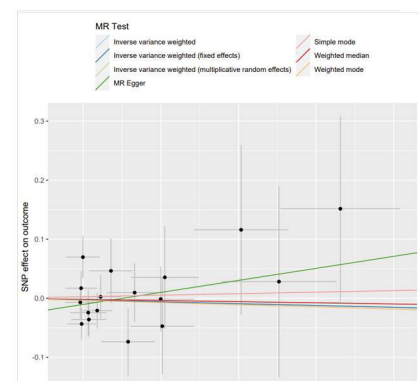

I



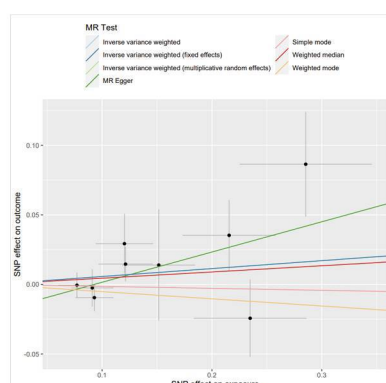

J



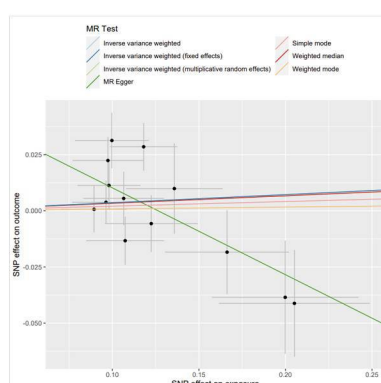

K



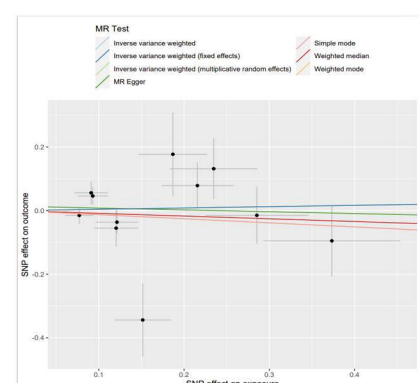

L

THE SCATTER PLOT OF THE IMPACT OF BONE FRACTURES AND OSTEOPOROSIS ON
THREE PSYCHIATRIC DISORDERS
E.G(EXPOSURE-OUTCOME)

A: (FRACTURE AT WRIST AND HAND LEVEL-ADHD); B: (FRACTURE AT WRIST AND HAND LEVEL-ASD);
C: (FRACTURE AT WRIST AND HAND LEVEL-TS); D: (FRACTURE OF LOWER LEG, INCLUDING ANKLE-ADHD);
E: (FRACTURE OF LOWER LEG, INCLUDING ANKLE-ASD); F: (FRACTURE OF LOWER LEG, INCLUDING ANKLE-TS);
G: (FRACTURE OF LUMBAR SPINE AND PELVIS-ADHD); H: (FRACTURE OF LUMBAR SPINE AND PELVIS-ASD);
I: (FRACTURE OF LUMBAR SPINE AND PELVIS-TS); G: (FRACTURE OF FOOT, EXCEPT ANKLE-ADHD);
K: (FRACTURE OF FOOT, EXCEPT ANKLE-ASD); L: (FRACTURE OF FOOT, EXCEPT ANKLE-TS)