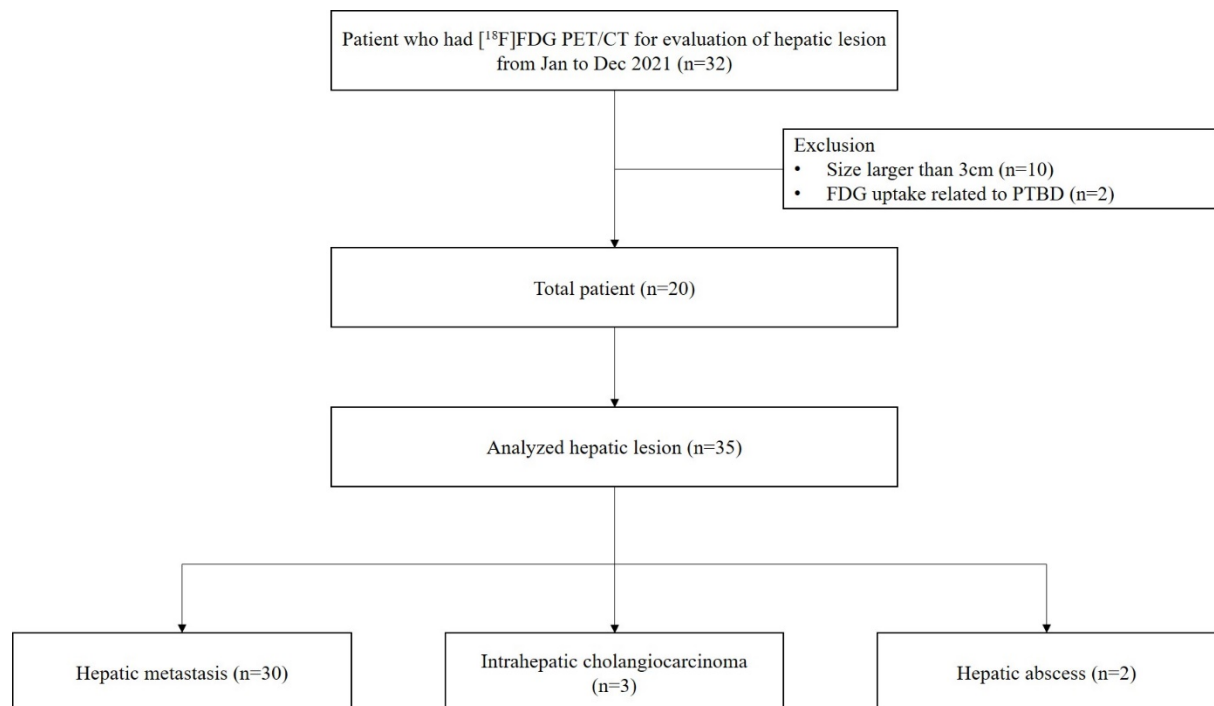
Supplementary Figure S1. Patient flow diagram



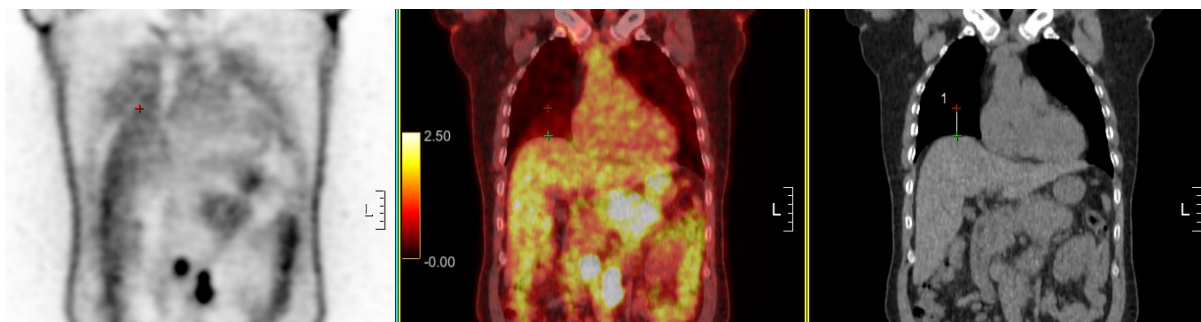

Supplementary Figure S2. Measurement of diaphragm level difference between PET and CT



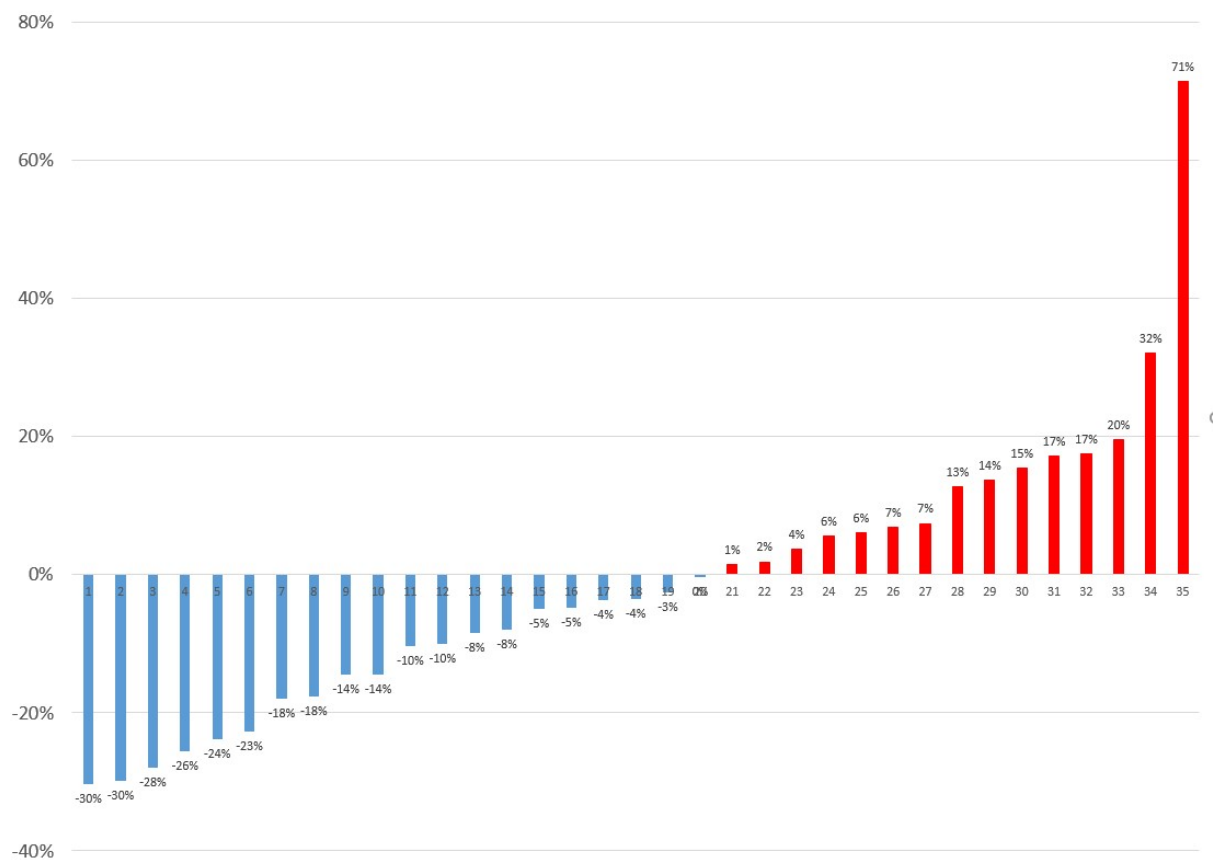

Supplementary Figure S3. SUV_{max} change of hepatic lesions in prone position PET/CT compared to supine position PET/CT (n=35)