Core clinical features

- Sudden, painless vision loss
- Altitudinal visual field defect
- Optic disc edema
- Permanent visual deficit
- Unilateral onset



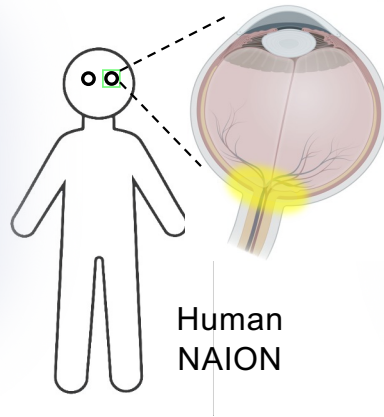

Pathophysiology

- Optic nerve head ischemia
- Posterior ciliary artery insufficiency
- Axonal swelling → secondary ischemia
- RGC degeneration
- Lipid peroxidation



A Newly Identified Therapeutic Target with Translational Potential

