A



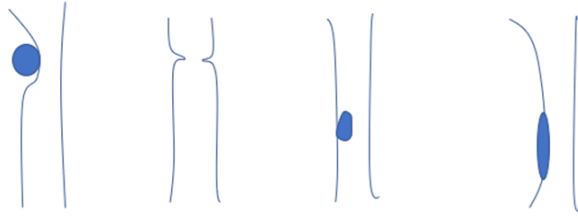

extrinsic	contracture	intraluminal	invasion
-----------	-------------	--------------	----------

B

