

PRE-SESSION SURVEY

Q1 Please rate how strongly you agree or disagree with each of the following statements:

	Strongly disagree	Somewhat disagree	Neither agree nor disagree	Somewhat agree	Strongly agree
I have had prior exposure to neuroradiology.	☐	☐	☐	☐	☐
I understand the role of imaging in neurology.	☐	☐	☐	☐	☐
I can recognize major neuroradiology findings (e.g., an acute infarct, hemorrhage, mass).	☐	☐	☐	☐	☐
I have an interest in radiology/neuroradiology.	☐	☐	☐	☐	☐

Q2 What is the diagnosis?



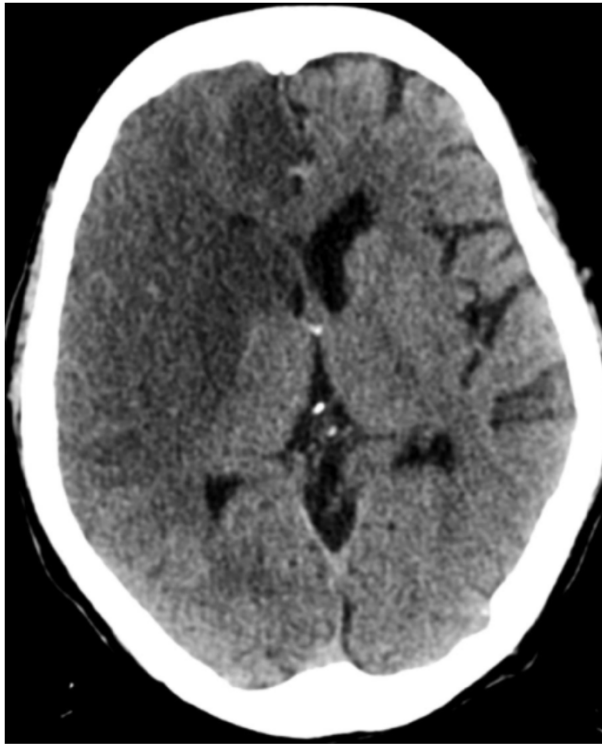

- ☐ Acute intracranial hemorrhage
 - ☐ Acute to early subacute right MCA/ACA infarct
 - ☐ Glioblastoma multiforme (GBM)
 - ☐ Pyogenic Abscess
-

Q3 What is the diagnosis?



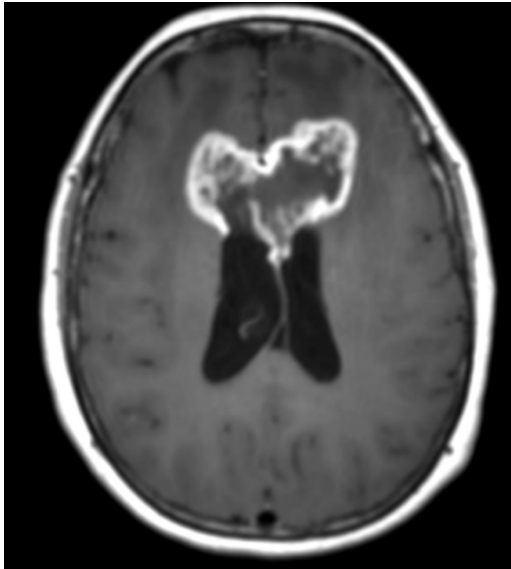

- ☐ Acute intracranial hemorrhage
- ☐ Acute to early subacute right MCA/ACA infarct
- ☐ Glioblastoma multiforme (GBM)
- ☐ Pyogenic Abscess

POST-SESSION SURVEY

Q1 Please rate how strongly you agree or disagree with each of the following statements:

	Strongly disagree	Somewhat disagree	Neither agree nor disagree	Somewhat agree	Strongly agree
I enjoyed this exposure to neuroradiology.	☐	☐	☐	☐	☐
I now better understand the role of imaging in neurology.	☐	☐	☐	☐	☐
I can now better recognize major neuroradiology findings (e.g., an acute infarct, hemorrhage, mass).	☐	☐	☐	☐	☐
I now have more of an interest in radiology/neuroradiology.	☐	☐	☐	☐	☐

Q2 What is the diagnosis?



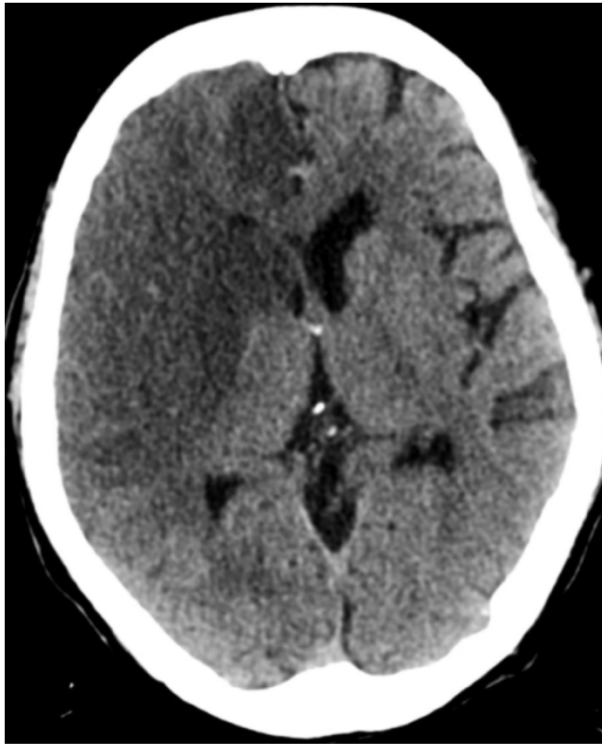

- ☐ Acute intracranial hemorrhage
 - ☐ Acute to early subacute right MCA/ACA infarct
 - ☐ Glioblastoma multiforme (GBM)
 - ☐ Pyogenic Abscess
-

Q3 What is the diagnosis?



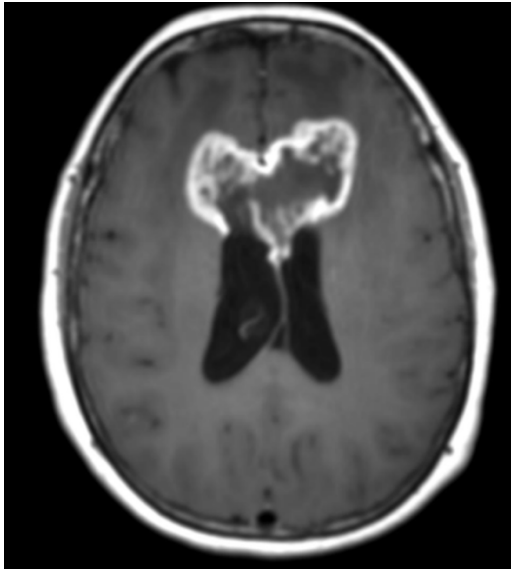

- ☐ Acute intracranial hemorrhage
- ☐ Acute to early subacute right MCA/ACA infarct
- ☐ Glioblastoma multiforme (GBM)
- ☐ Pyogenic Abscess

Q4 On a scale of 1-10, how valuable did you find this session (1 = not valuable; 10 = extremely valuable)?

1 2 3 4 5 6 7 8 9 10

A horizontal slider bar with a blue vertical marker indicating a rating of approximately 5.5.

Q5 How can we further improve this session?

Three horizontal lines for text input.