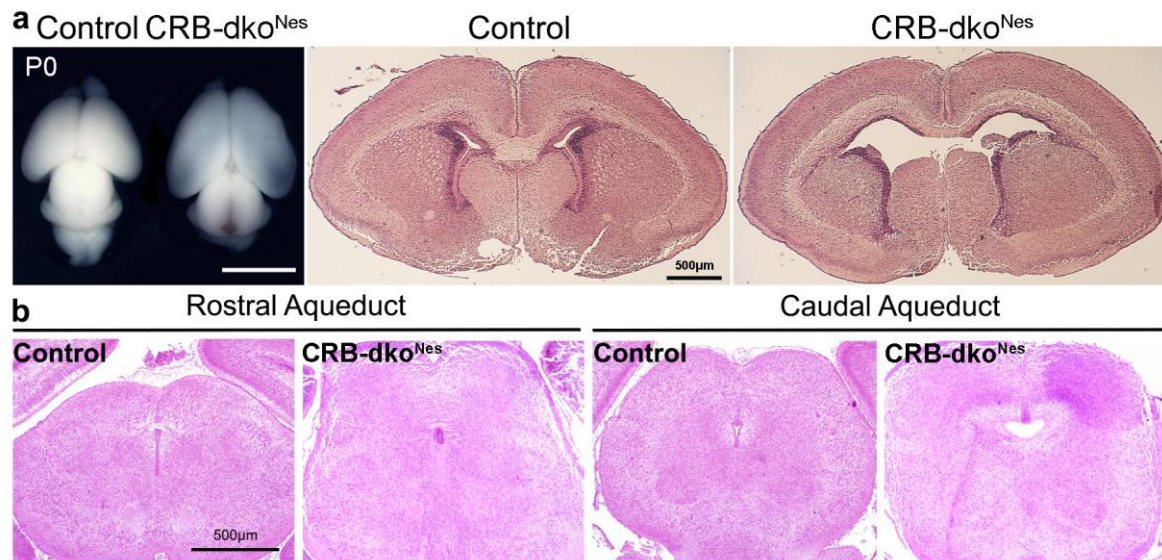




Supplementary Material 1. Fig. 1. Ventriculomegaly is evident at birth (P0) in CRB-dko^{Nes} mice. **(a)** Dorsal views of dissected brains and representative coronal H&E-stained sections at P0 showing enlarged lateral ventricles (LV) in CRB-dko^{Nes} mice. Control N=3, CRB-dko^{Nes} N=3.