大体：







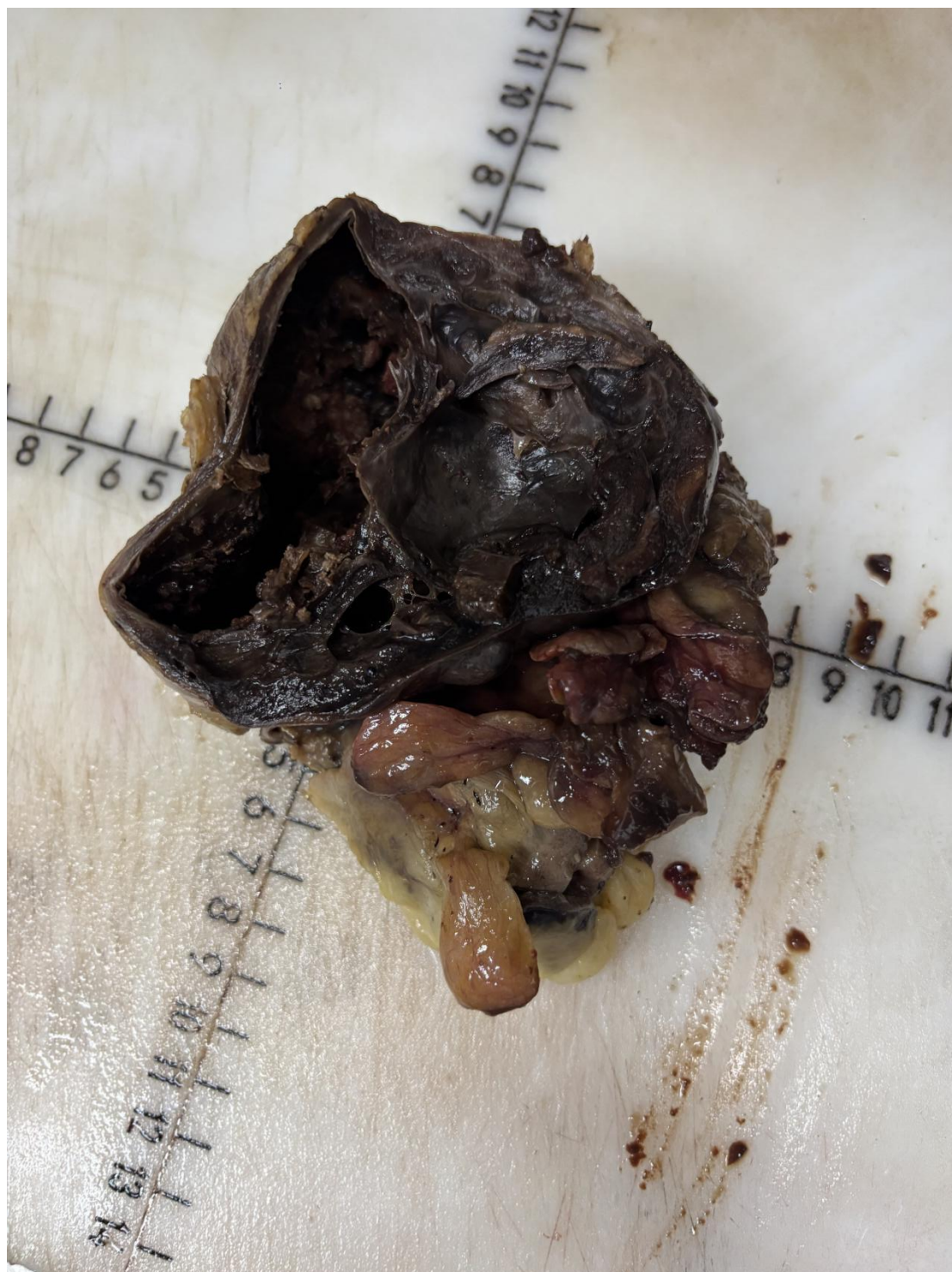

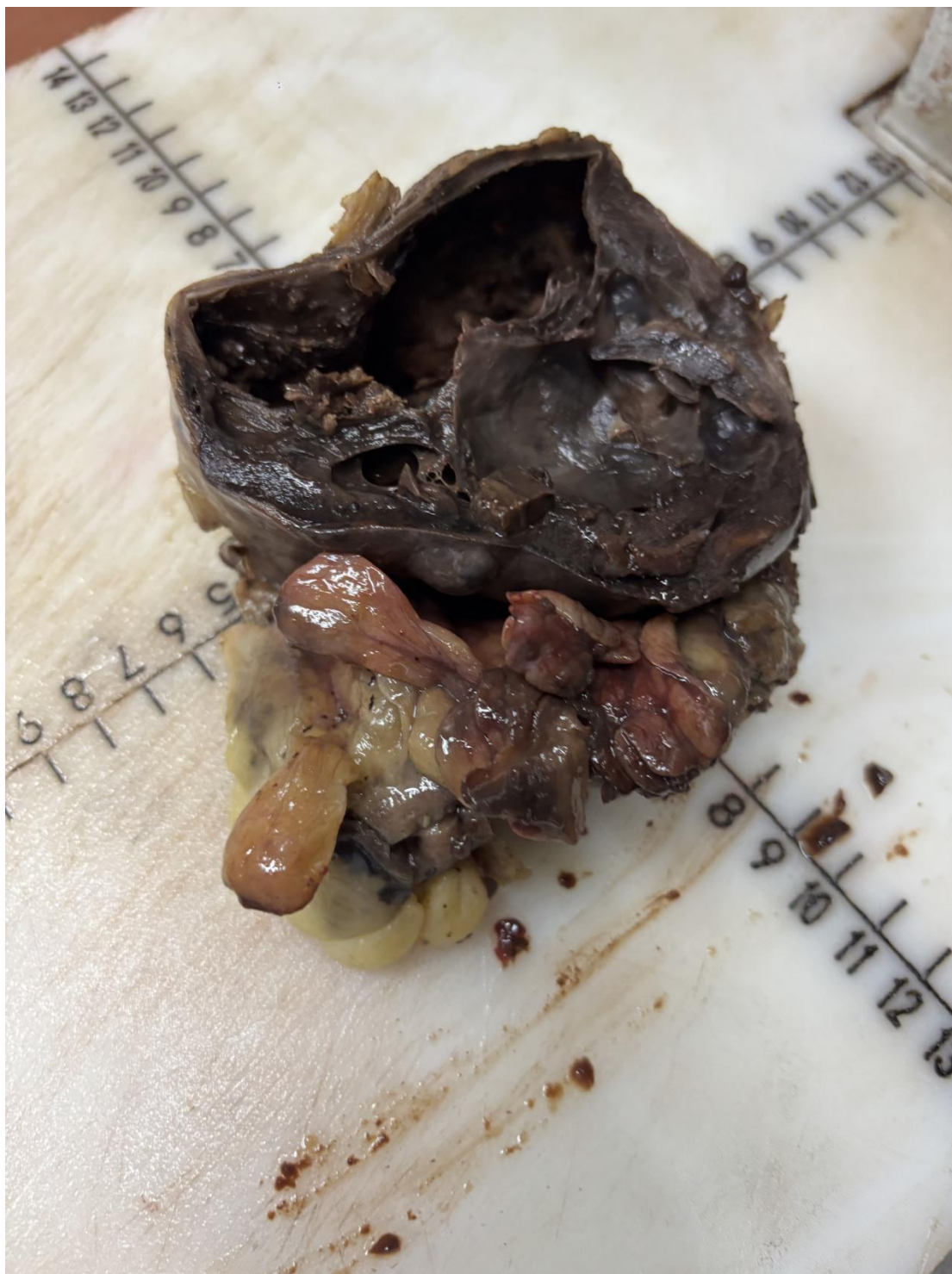

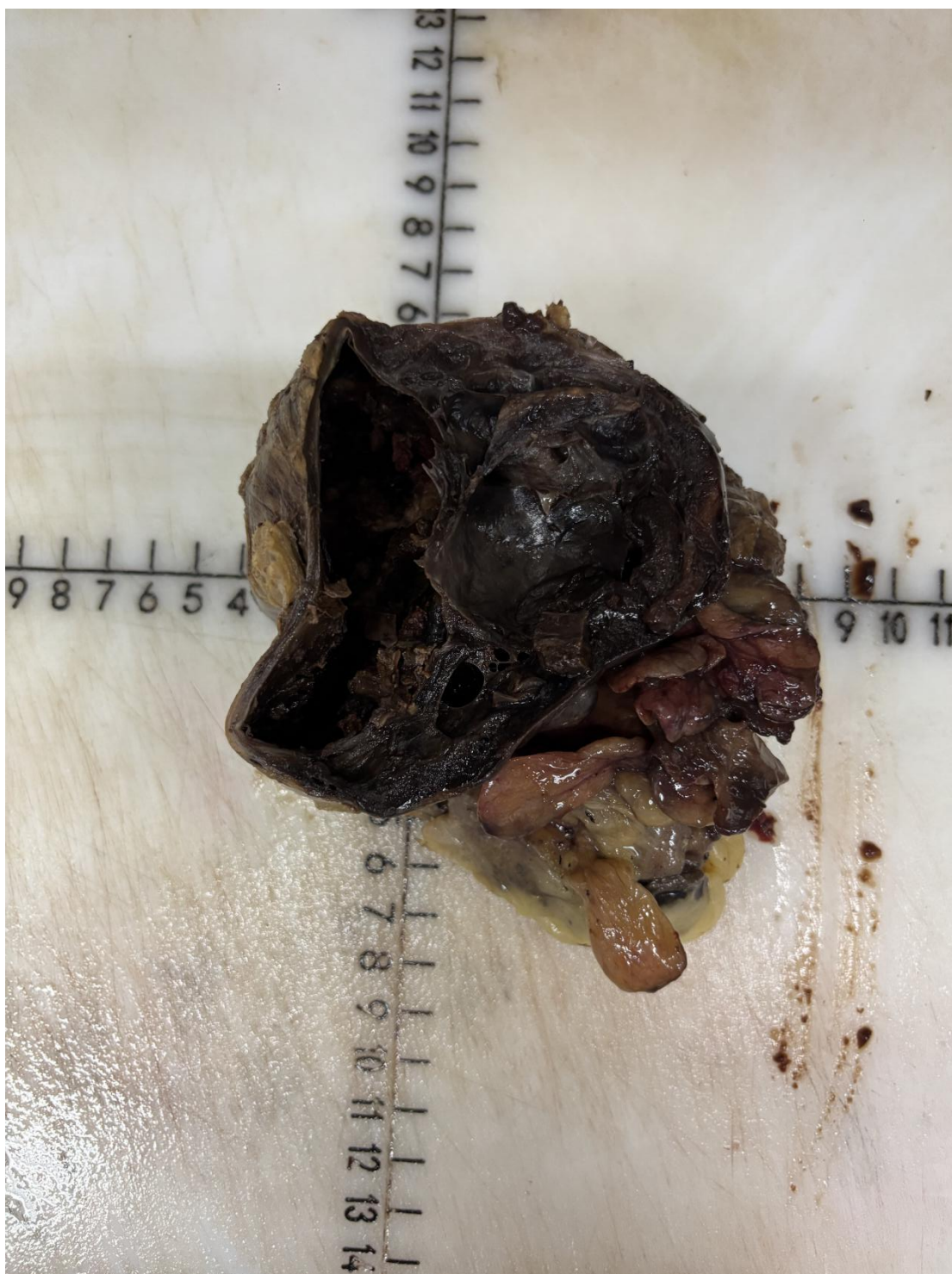

标本运输袋
Specimen Transport Bag

病员姓名: 袁小力
性别: 女
住院号: 26060714
年龄: 78岁
送检标本: 腹股后肿瘤 经手术切除 12克
病案: 外
床号: 25床
取材时间: 时
组织固定时间: 时
日期: 2006年 04月

cm
P 9 10 11 12 13 14

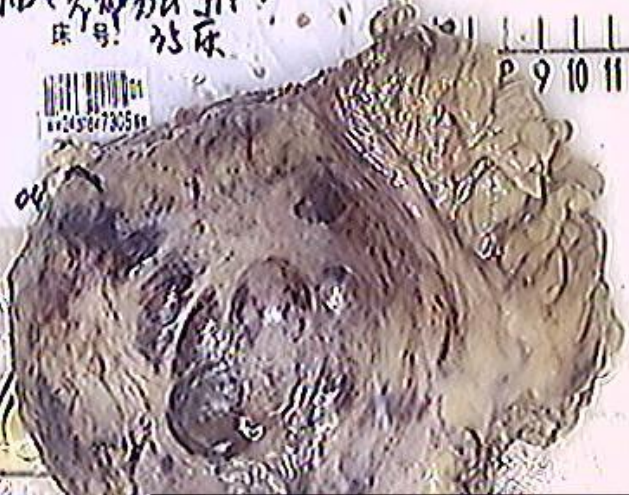

4 倍镜:

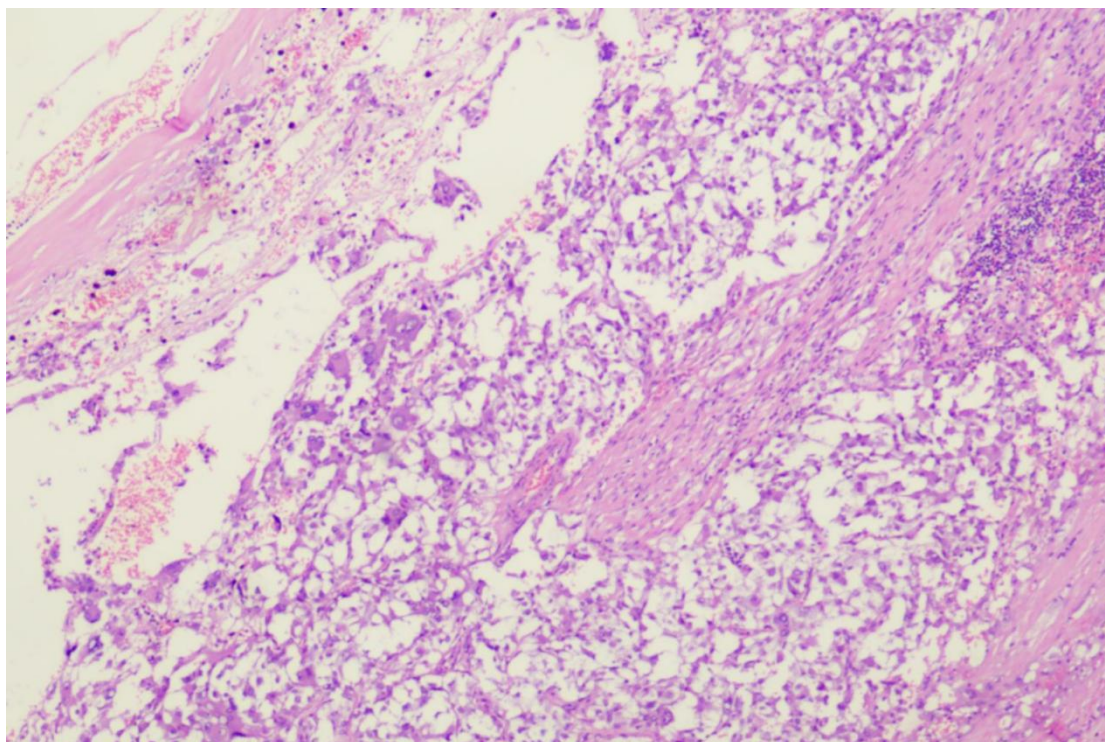

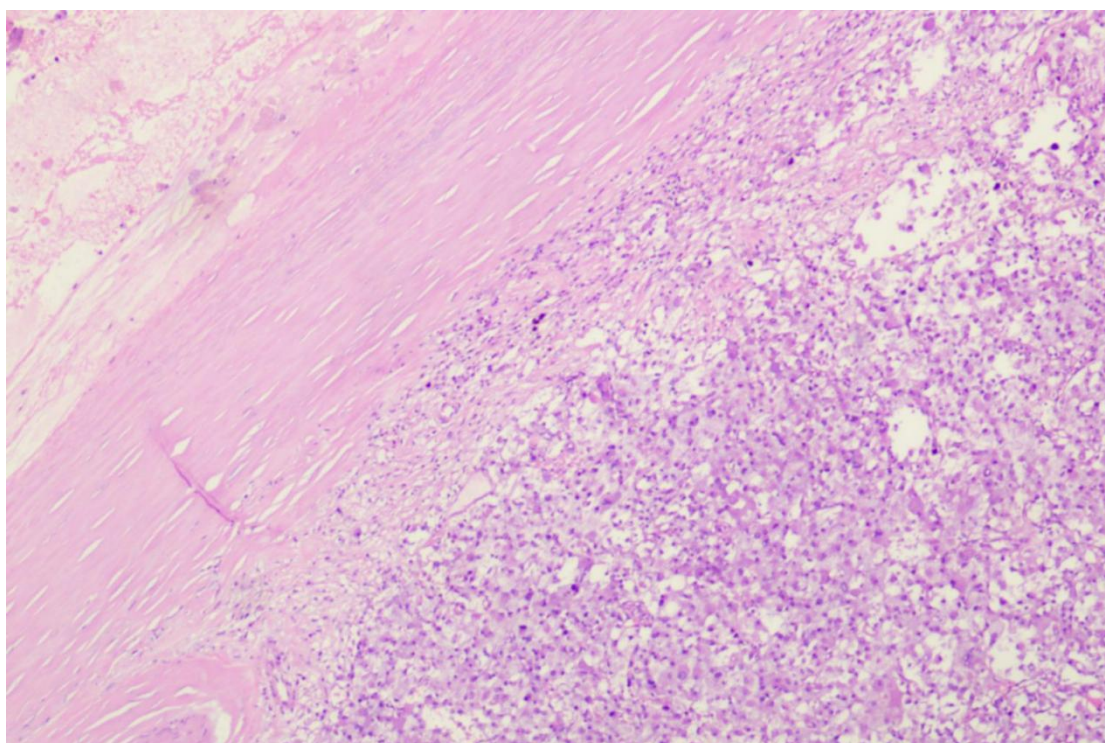

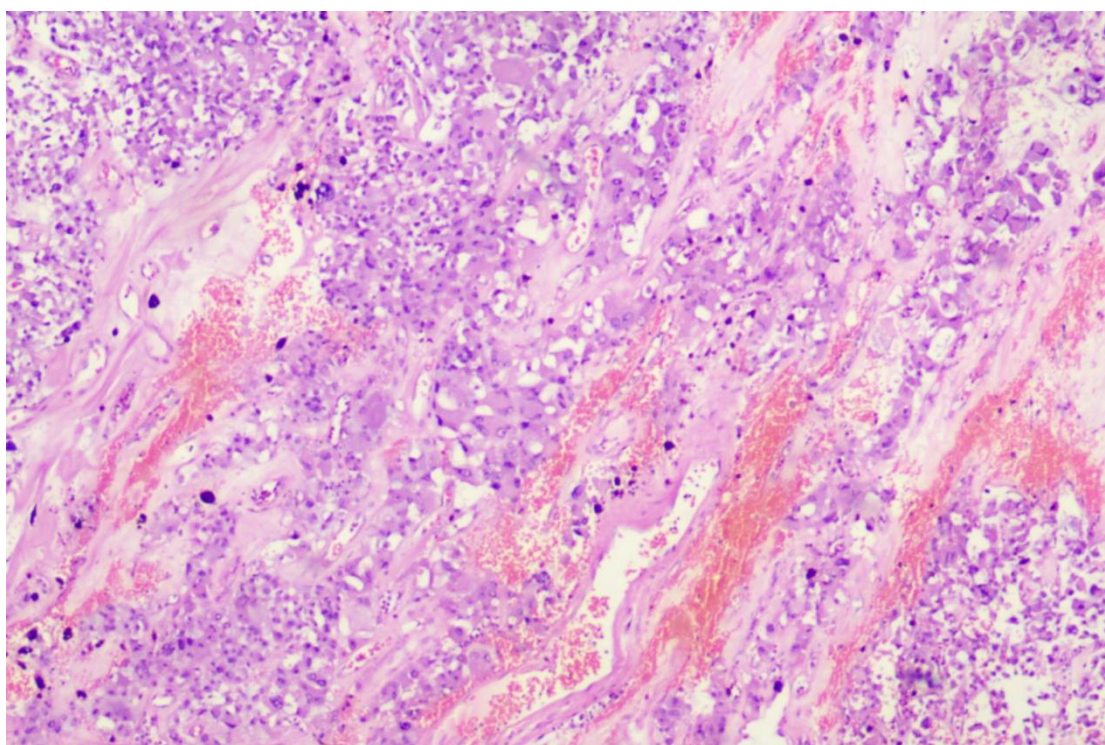

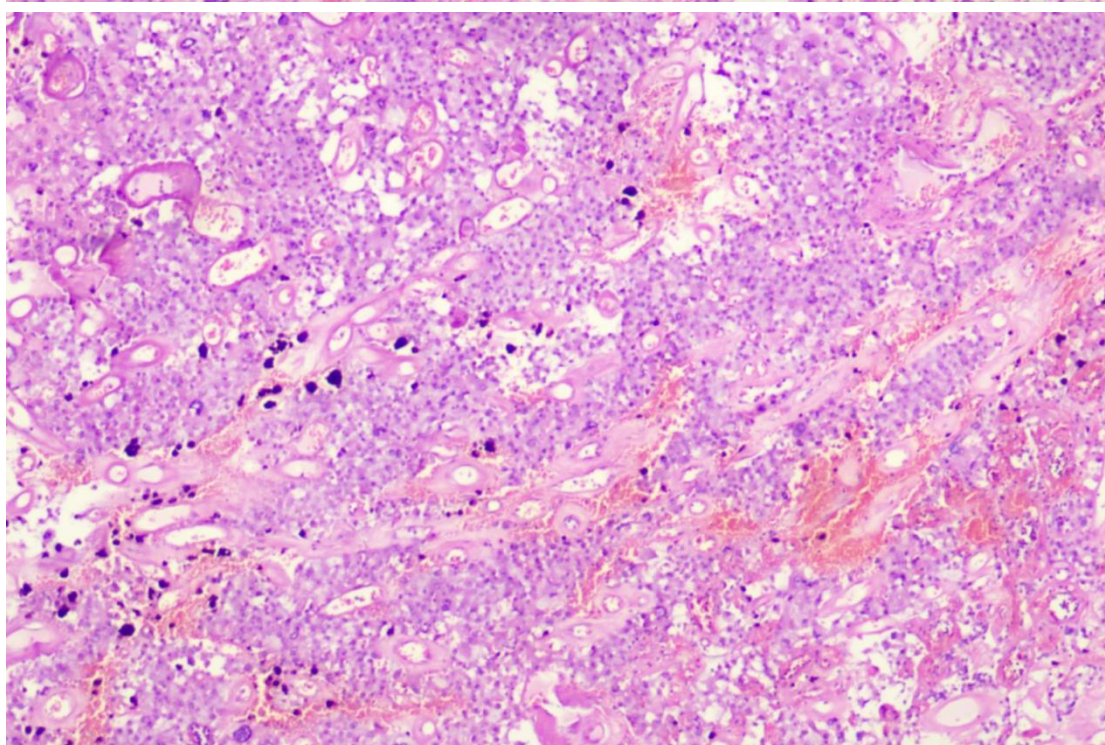

10 倍镜:

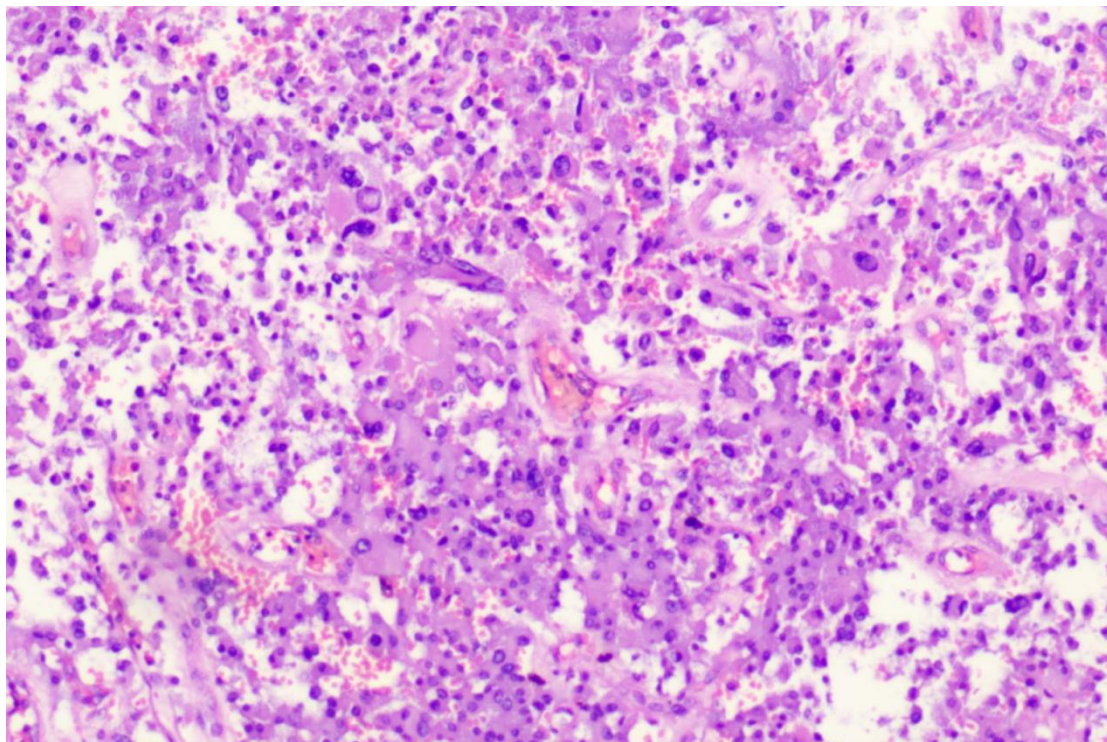

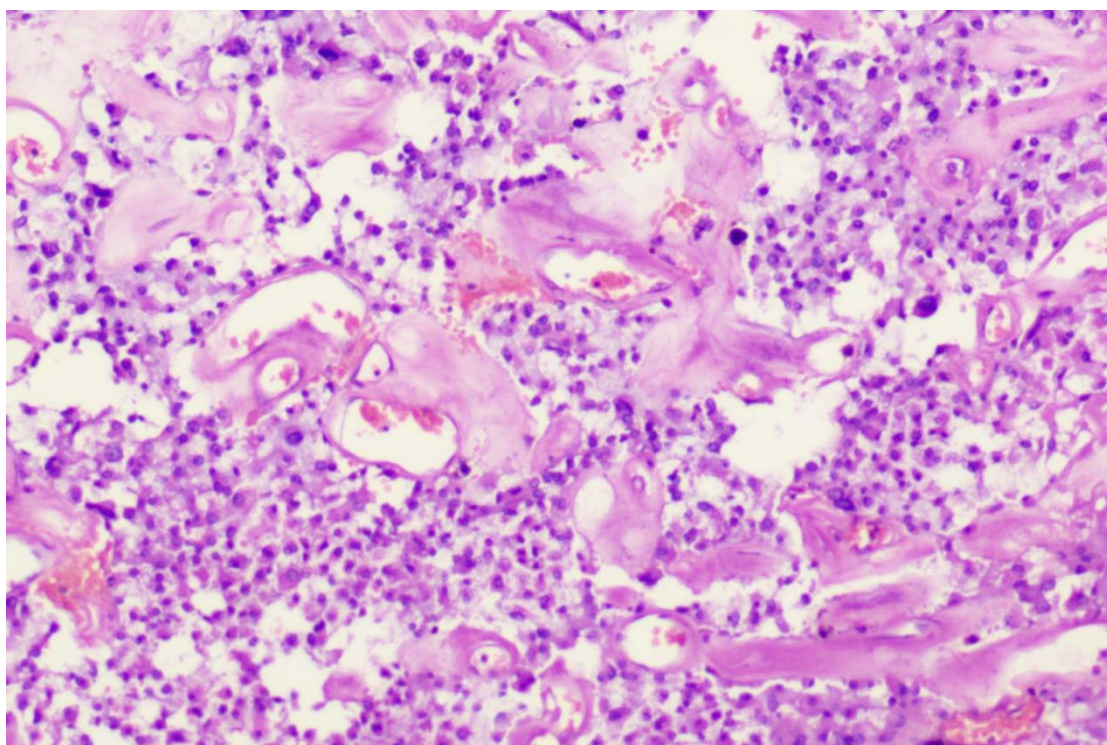

20 倍镜:

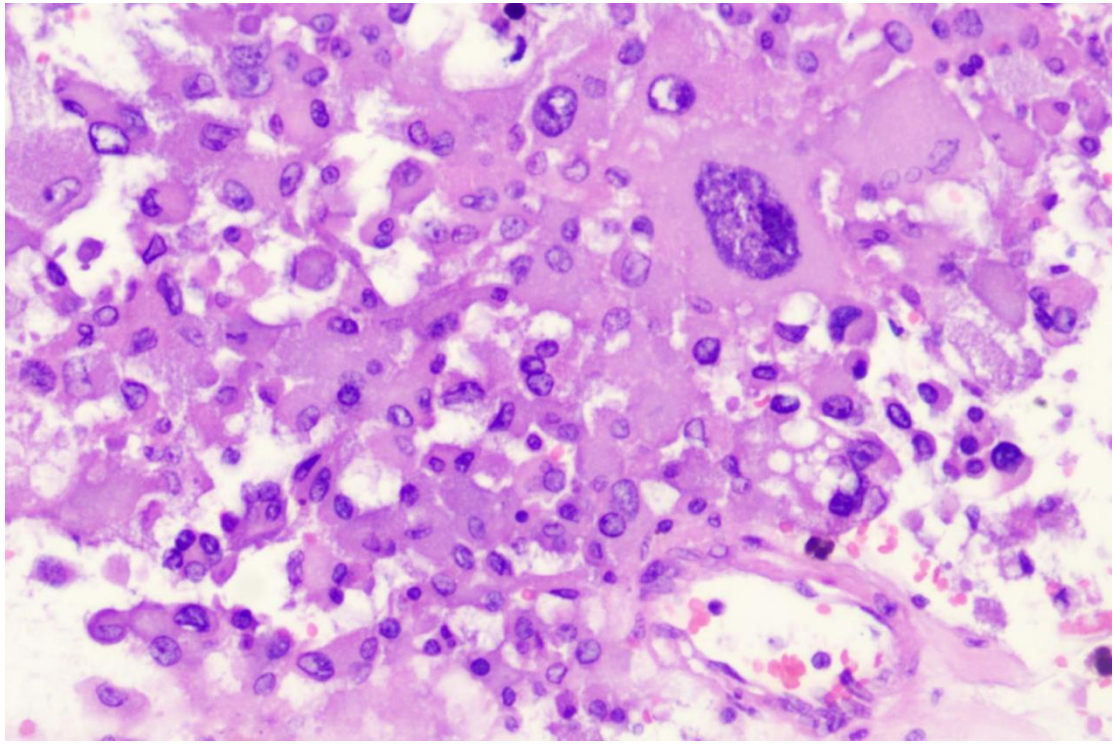

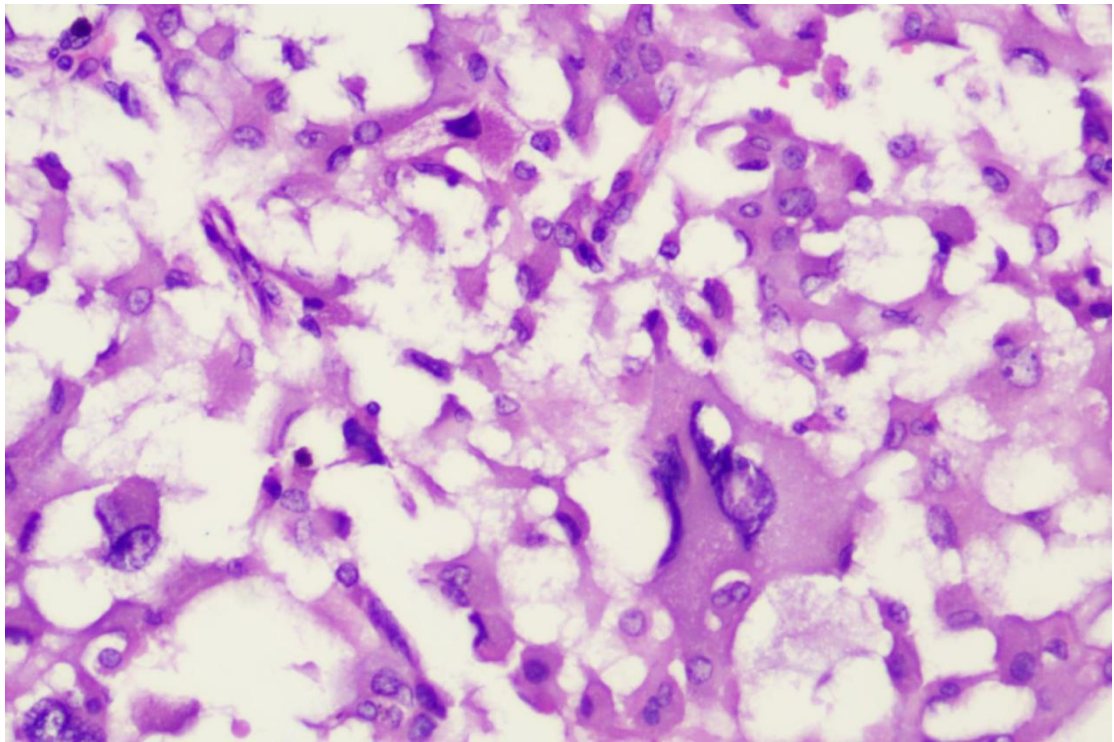

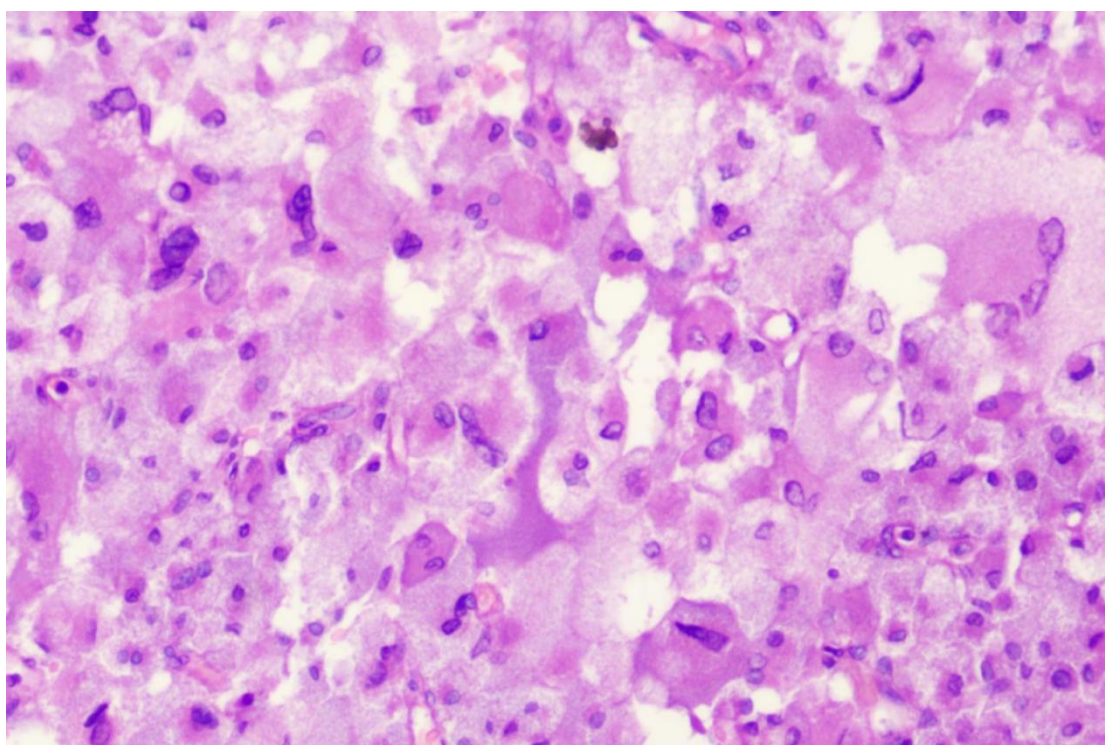

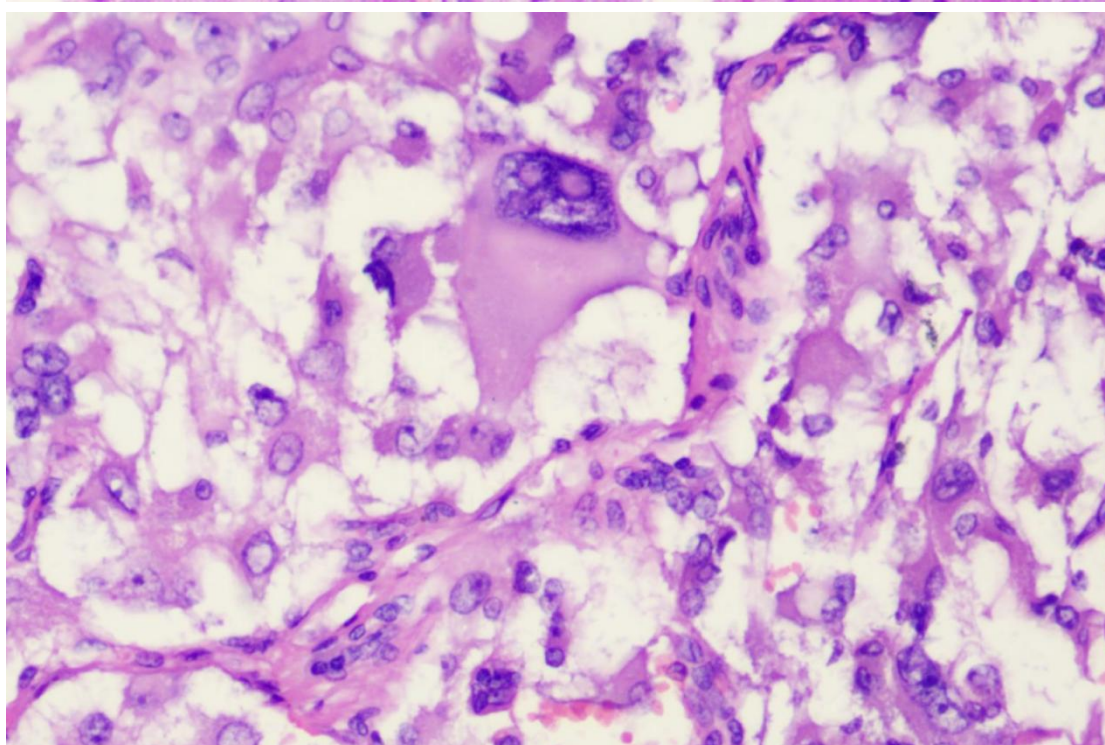

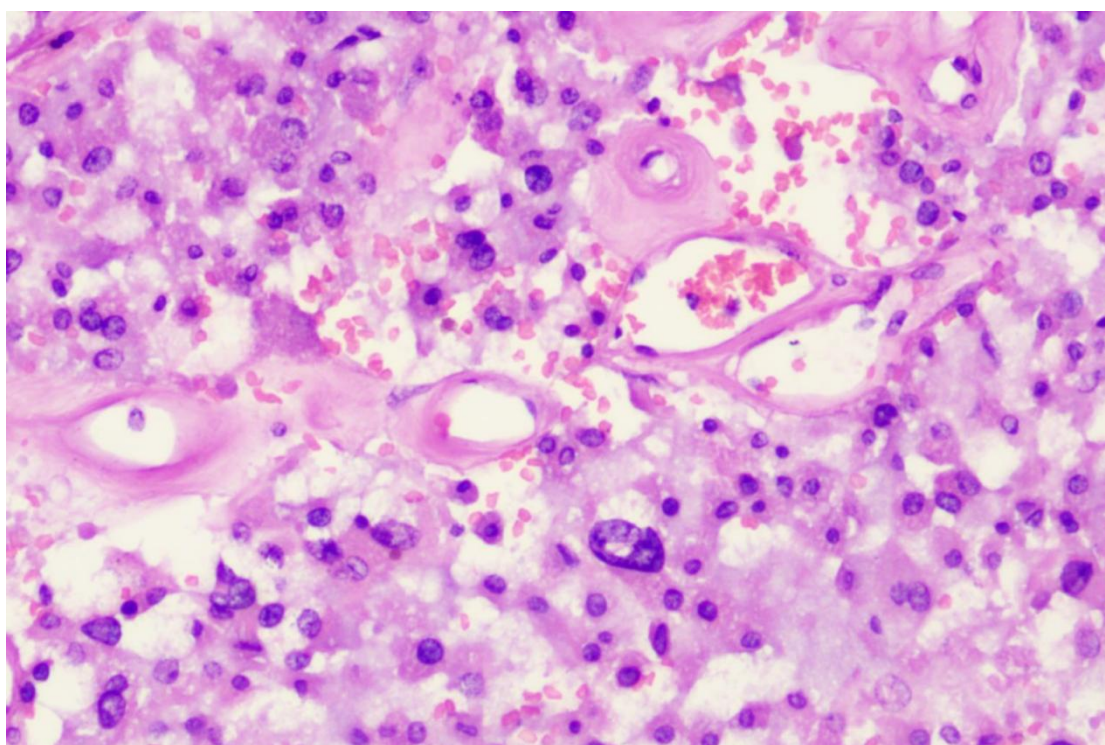

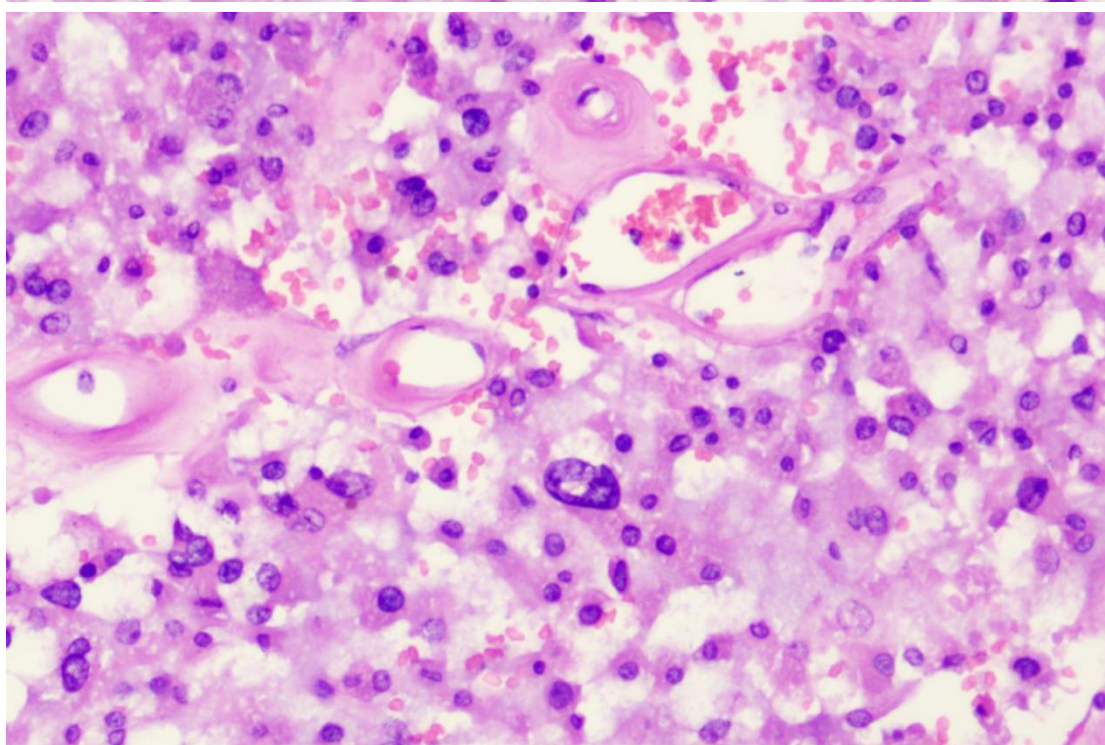

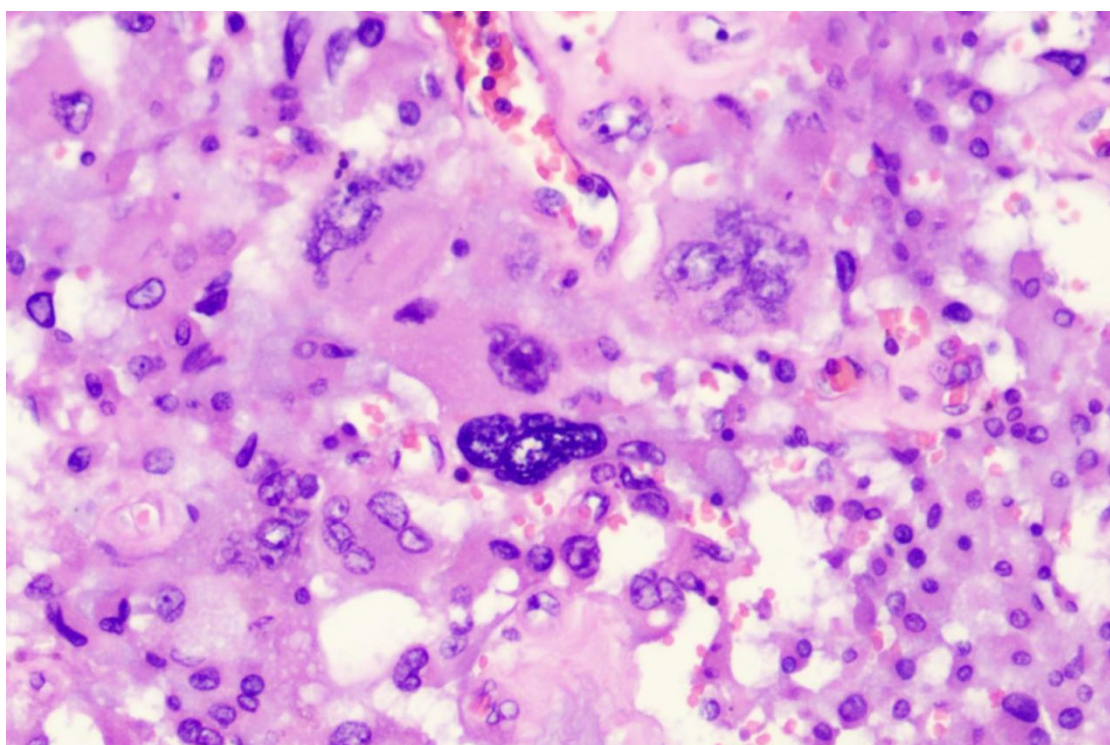

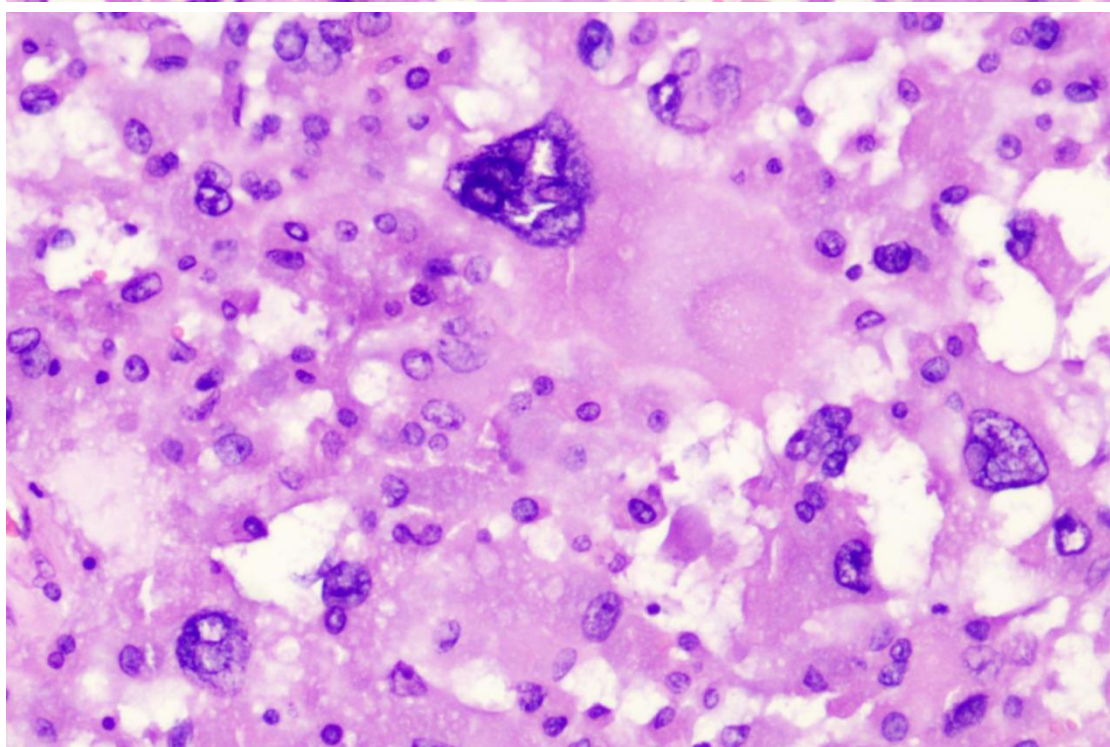

40 倍镜:



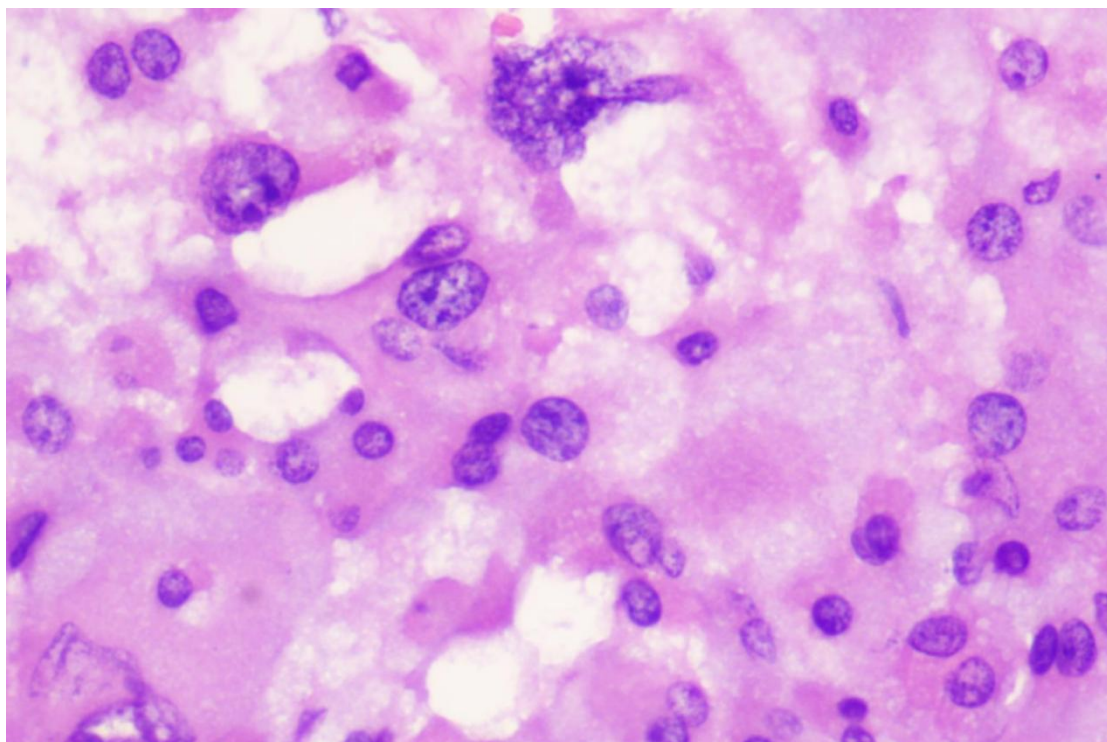

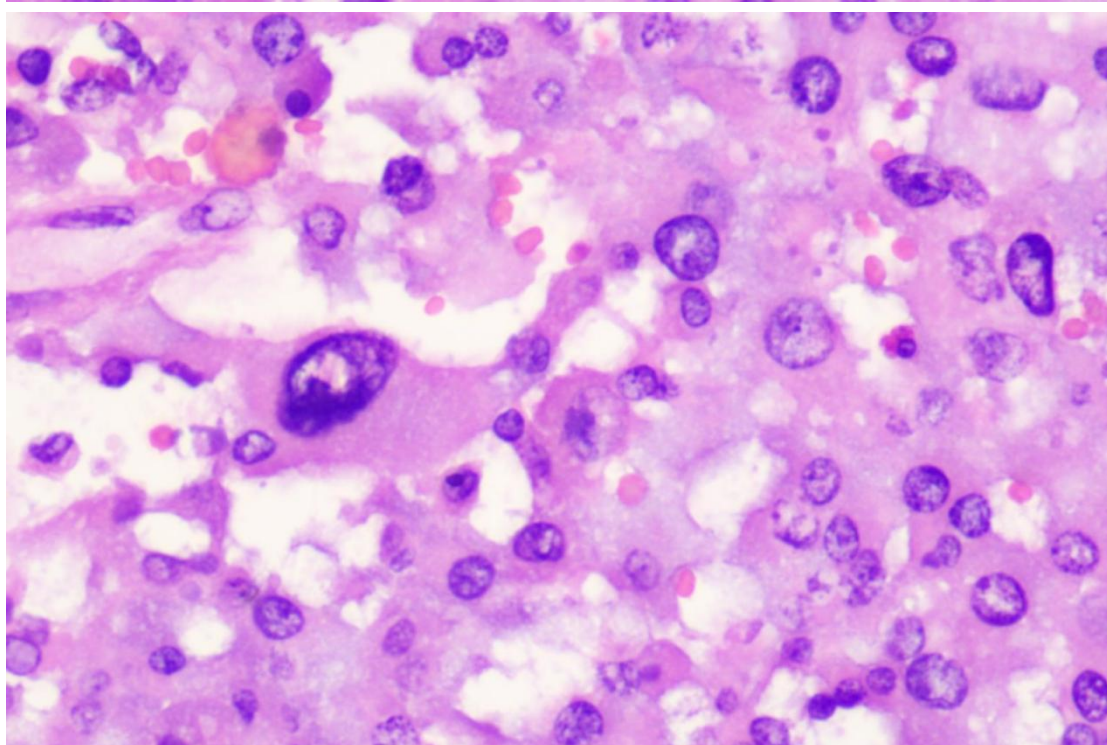

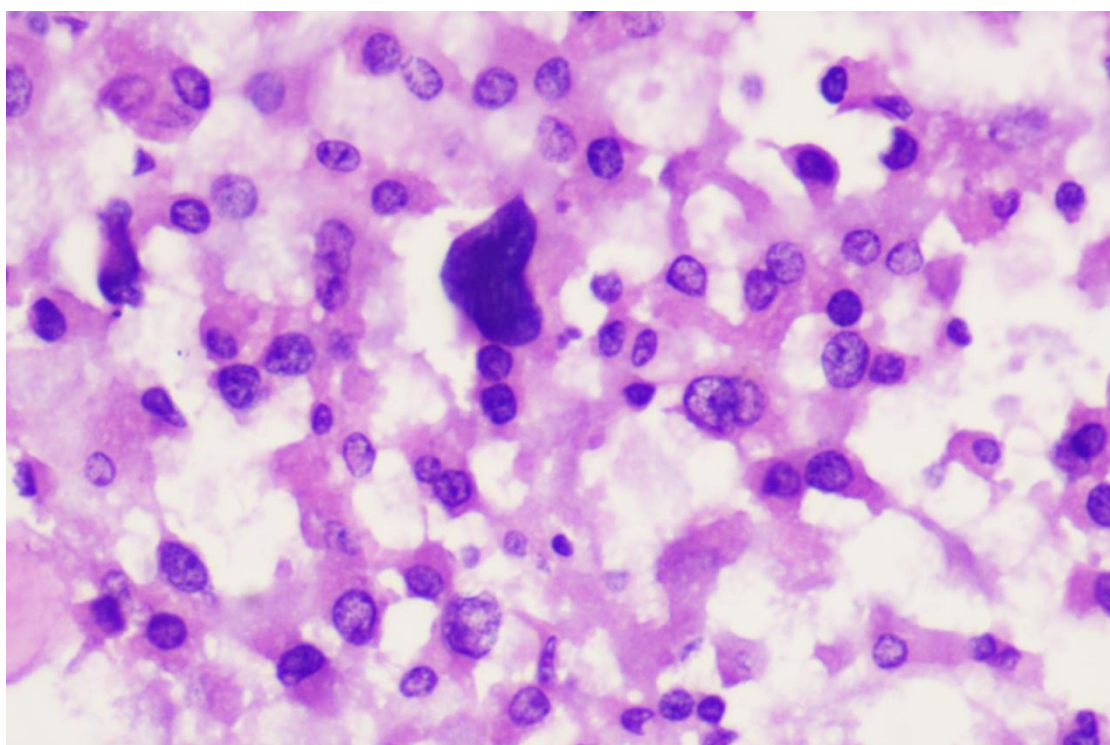

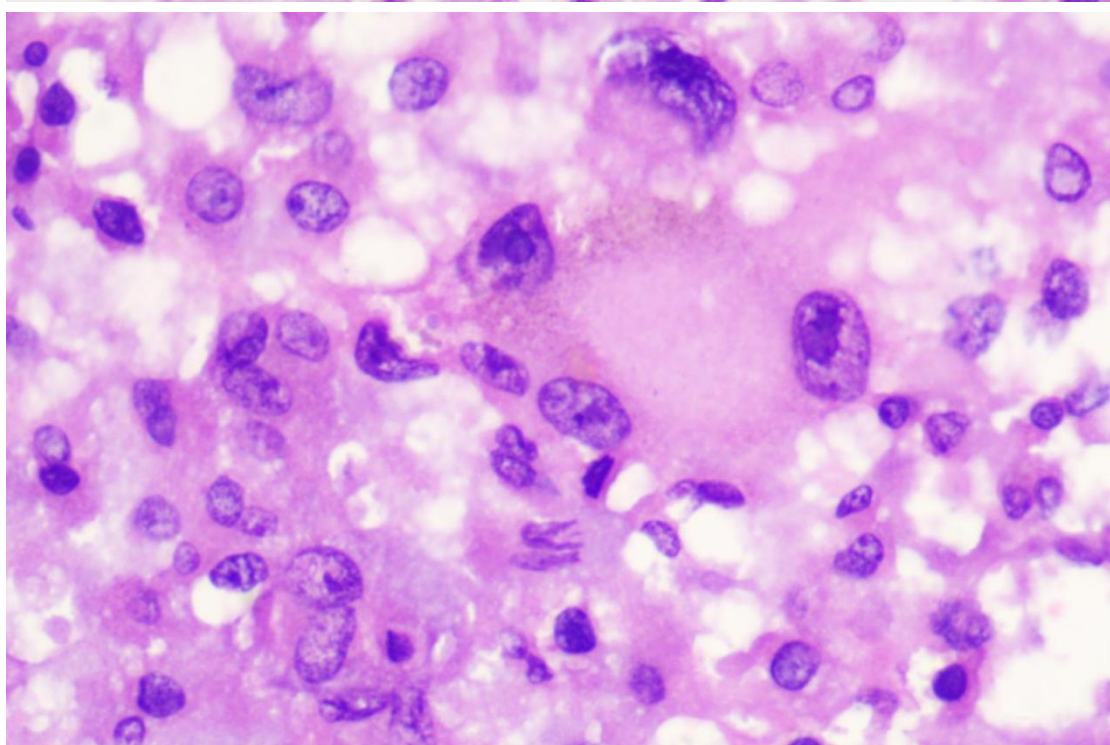

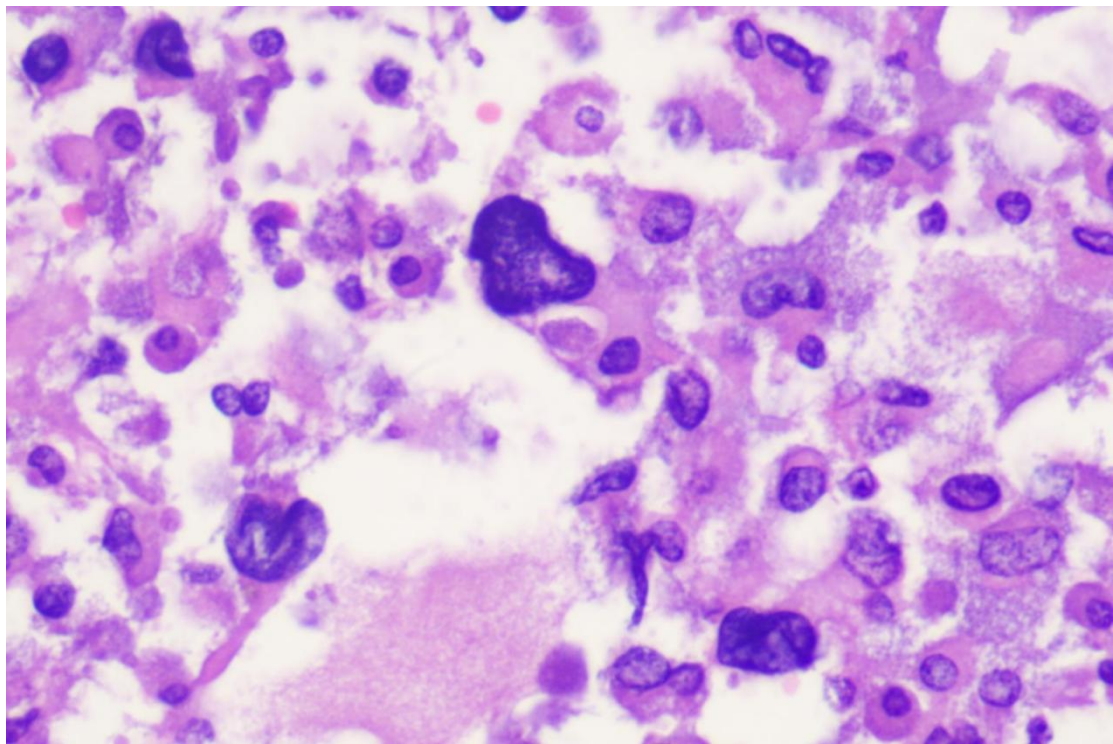

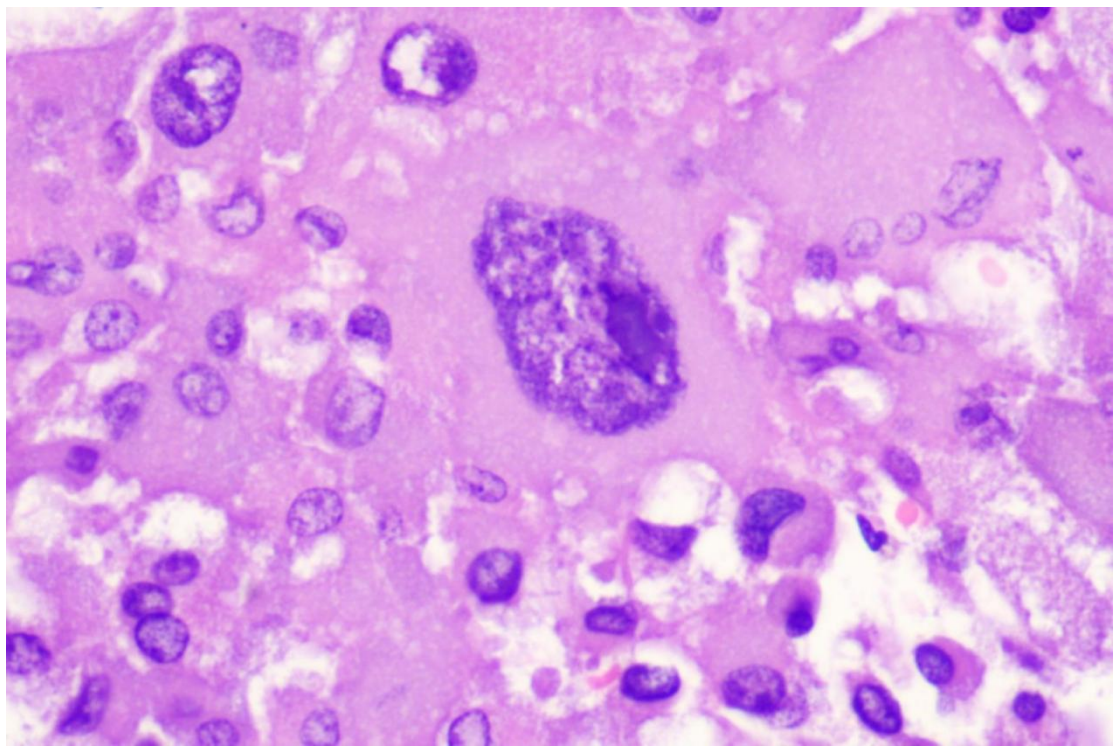

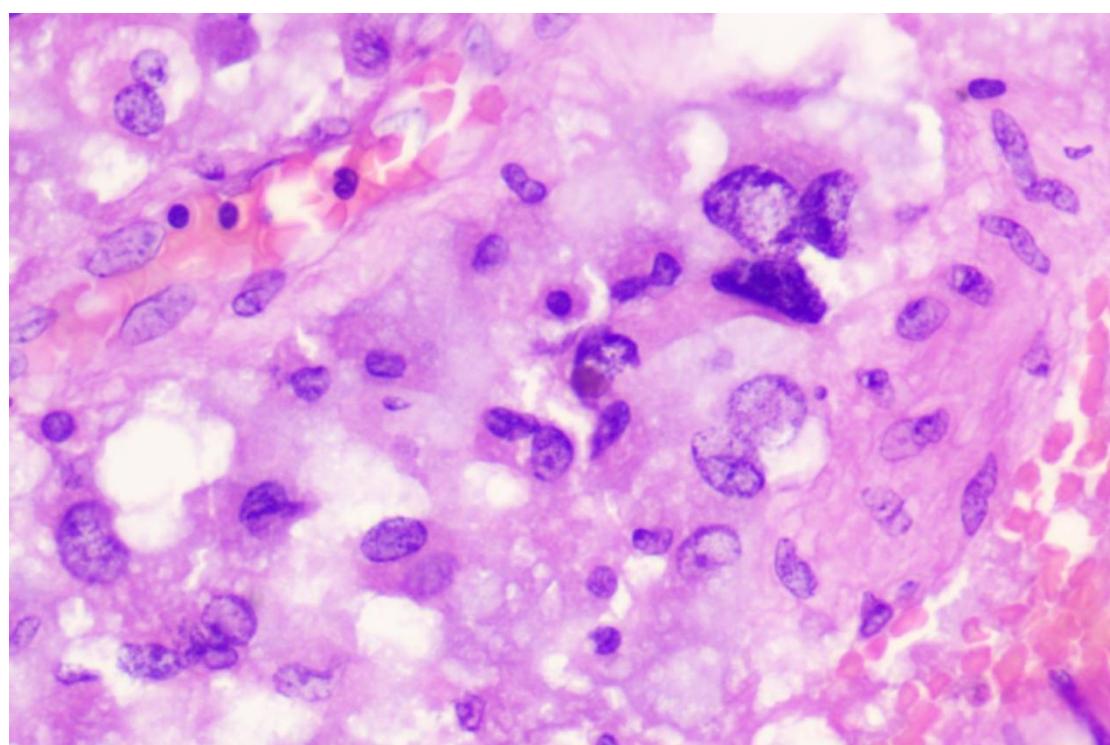

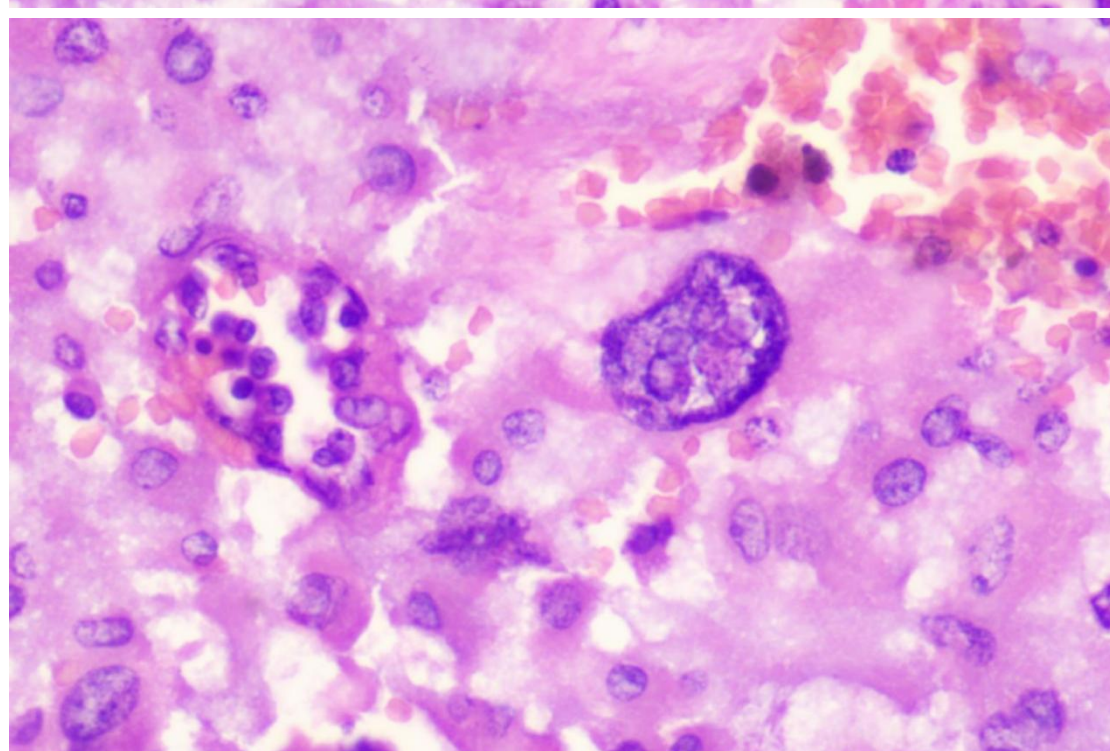

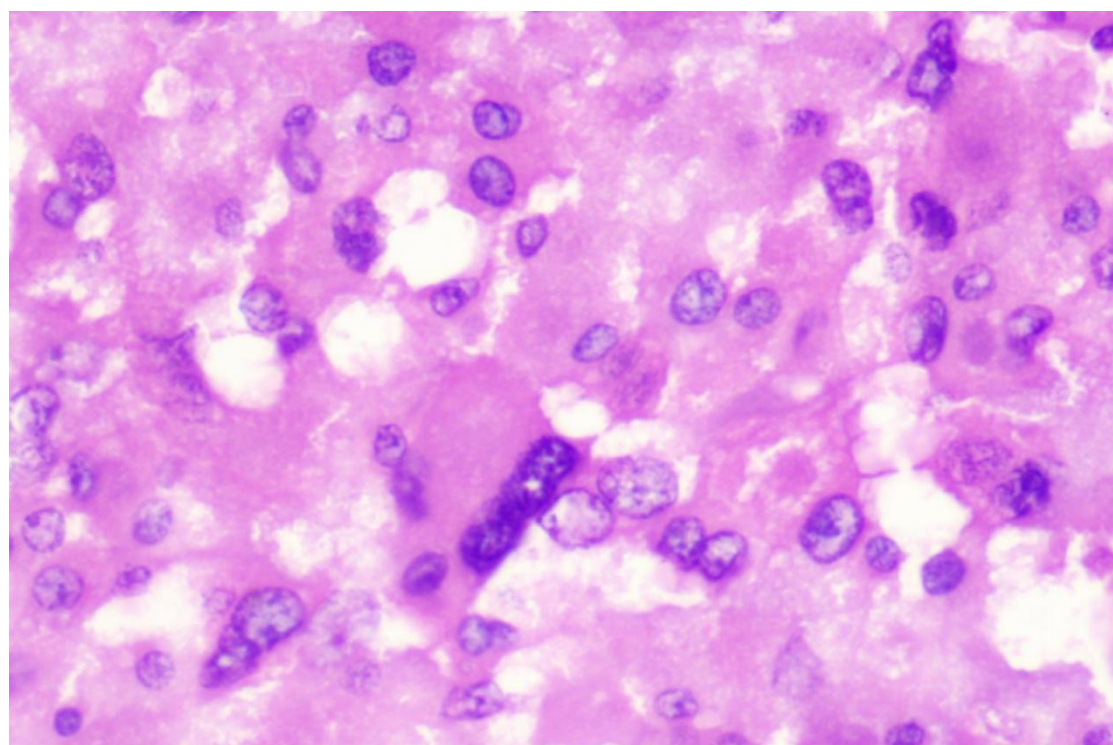

CgA:



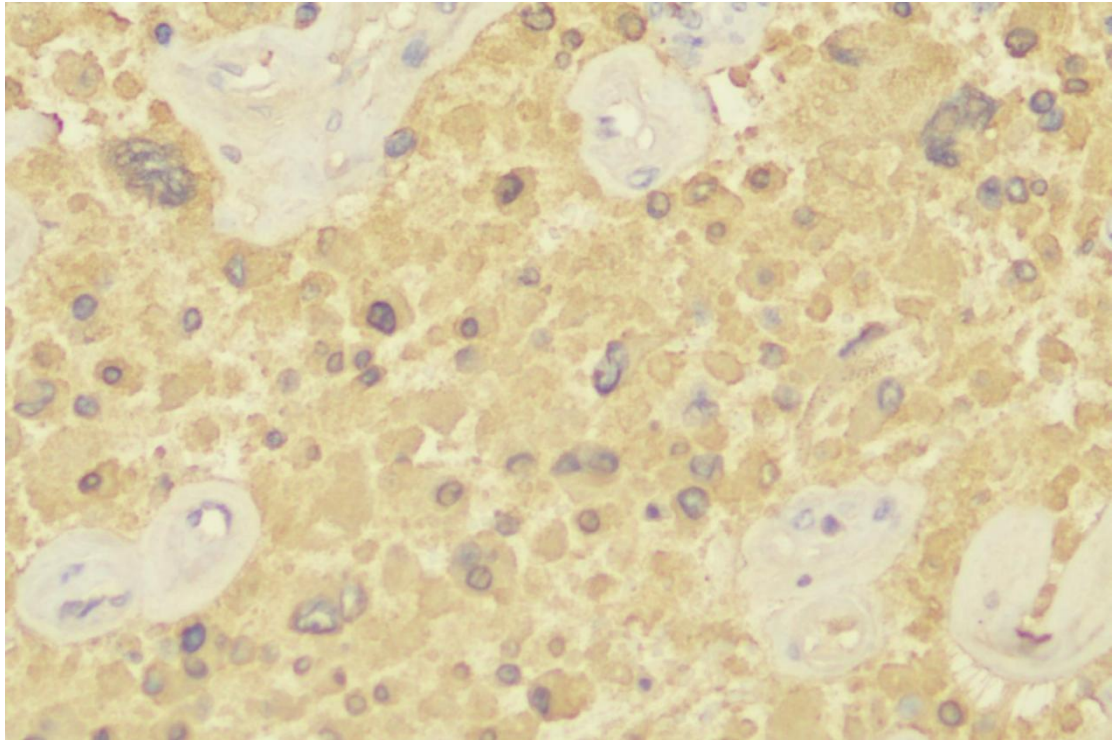

Syn:



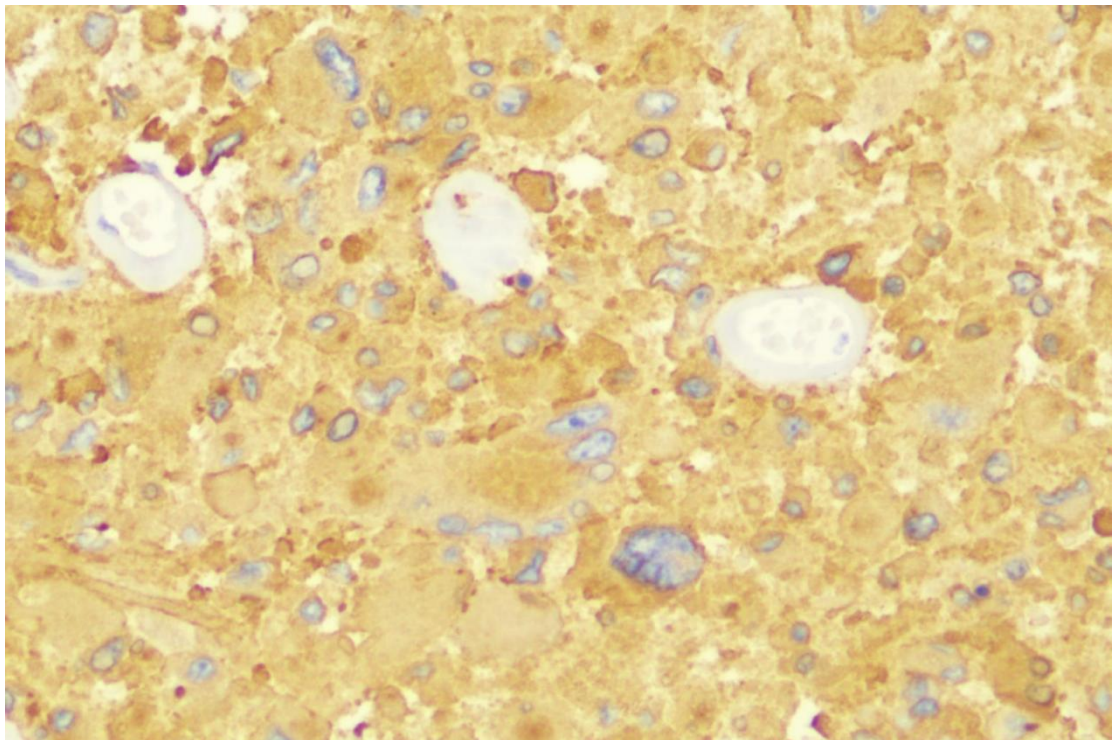

CD56:



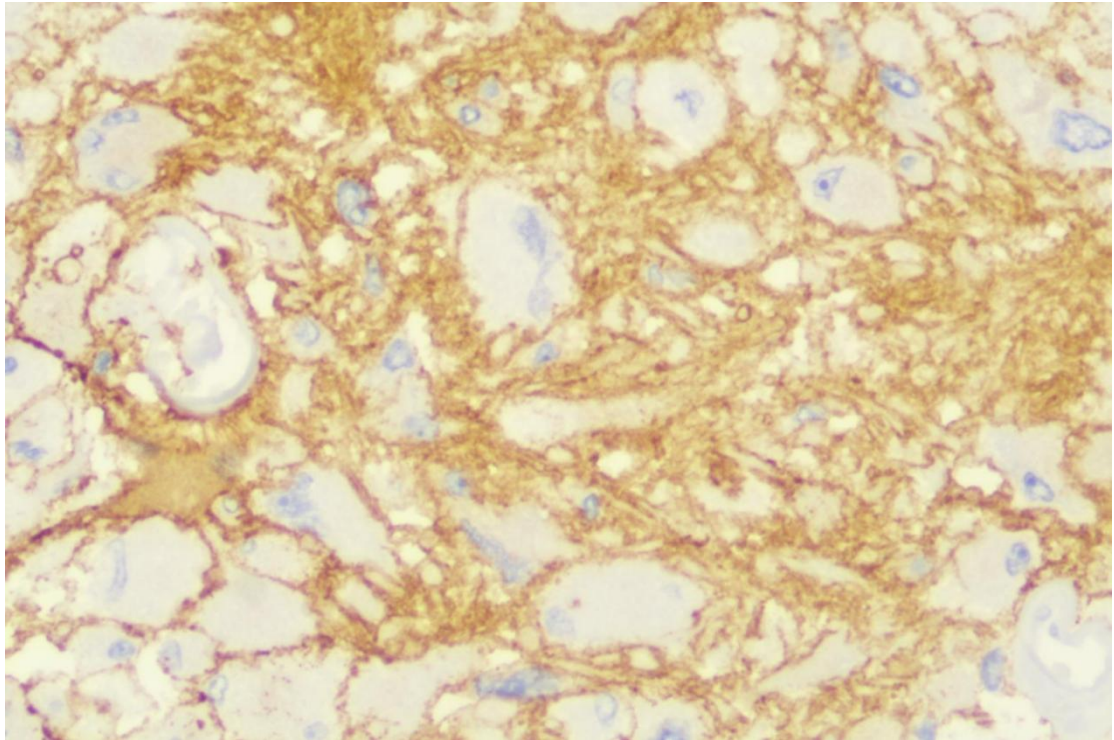

S-100:



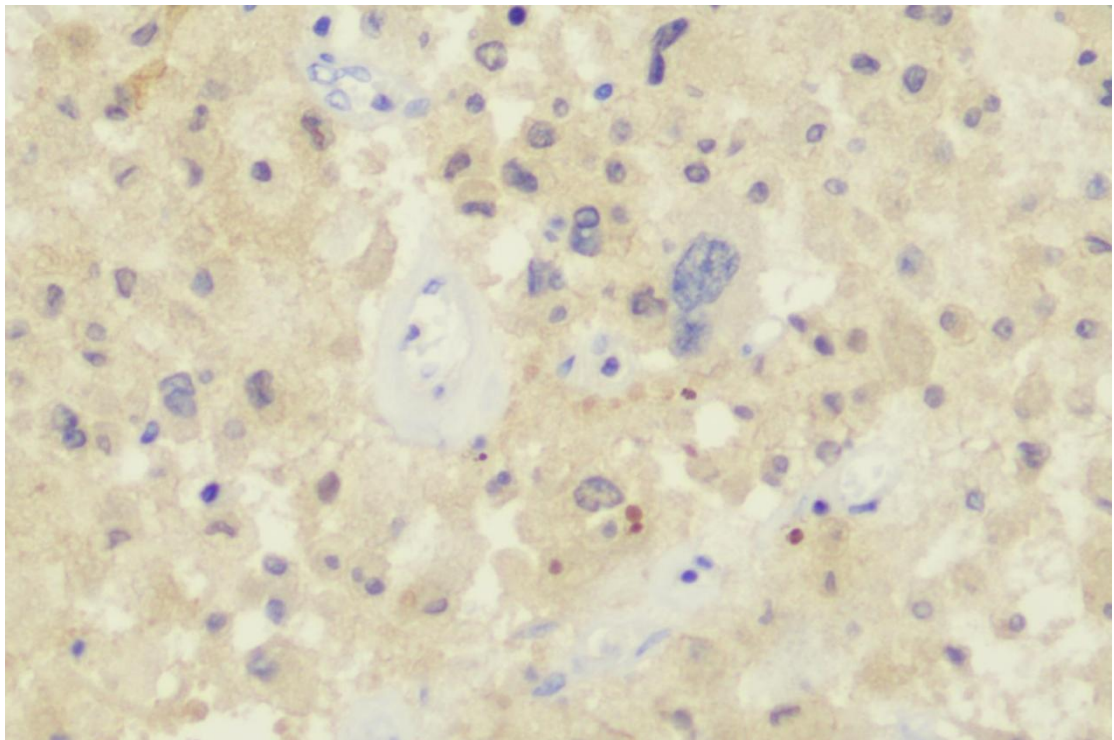

Vim:



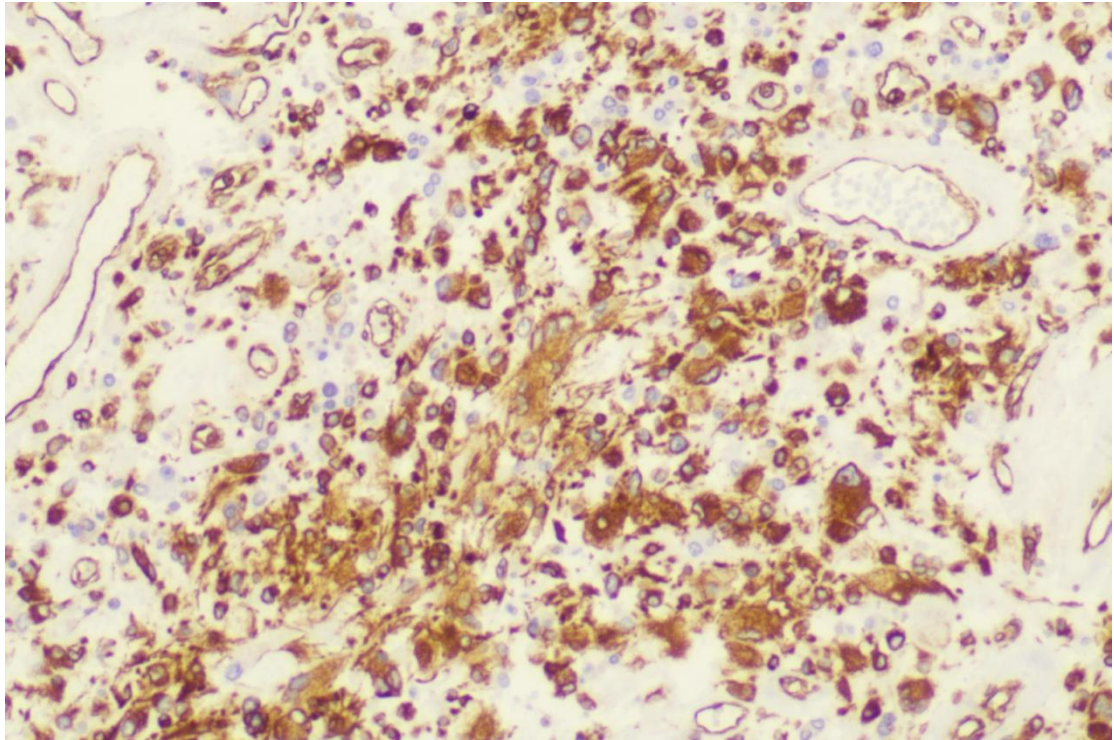

CK:



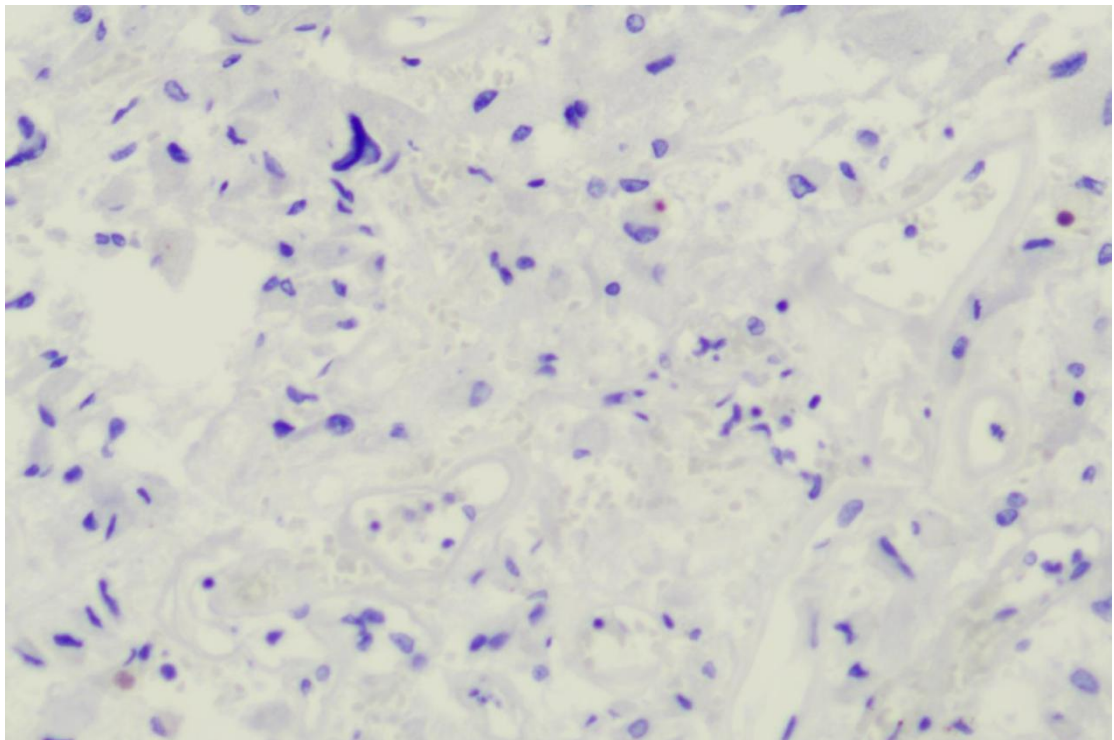

Ki67:

